Kostra - lebka

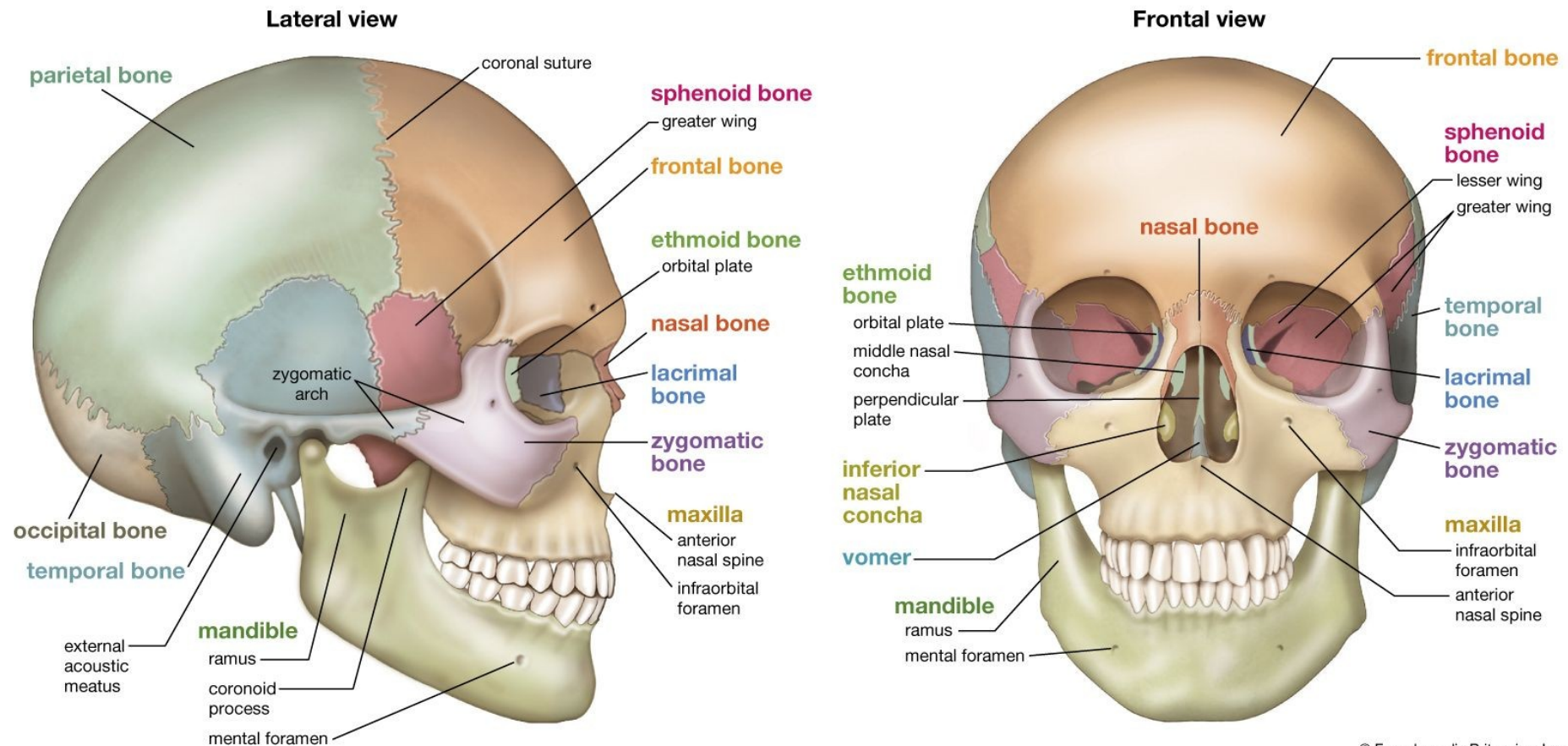

© Encyclopædia Britannica, Inc.

Vedlejší dutiny nosní – sinusi paranasales



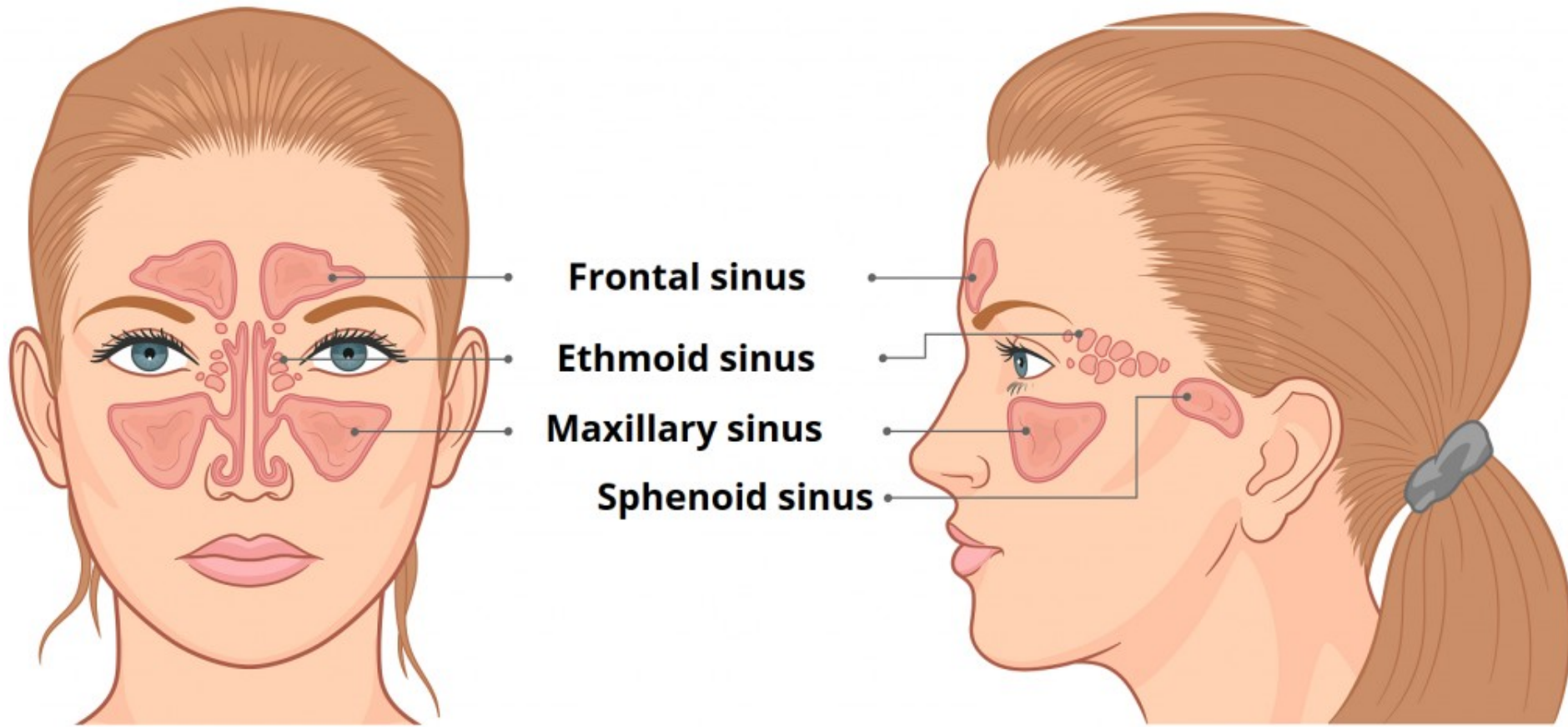

Páteř – Columna vertebrarum



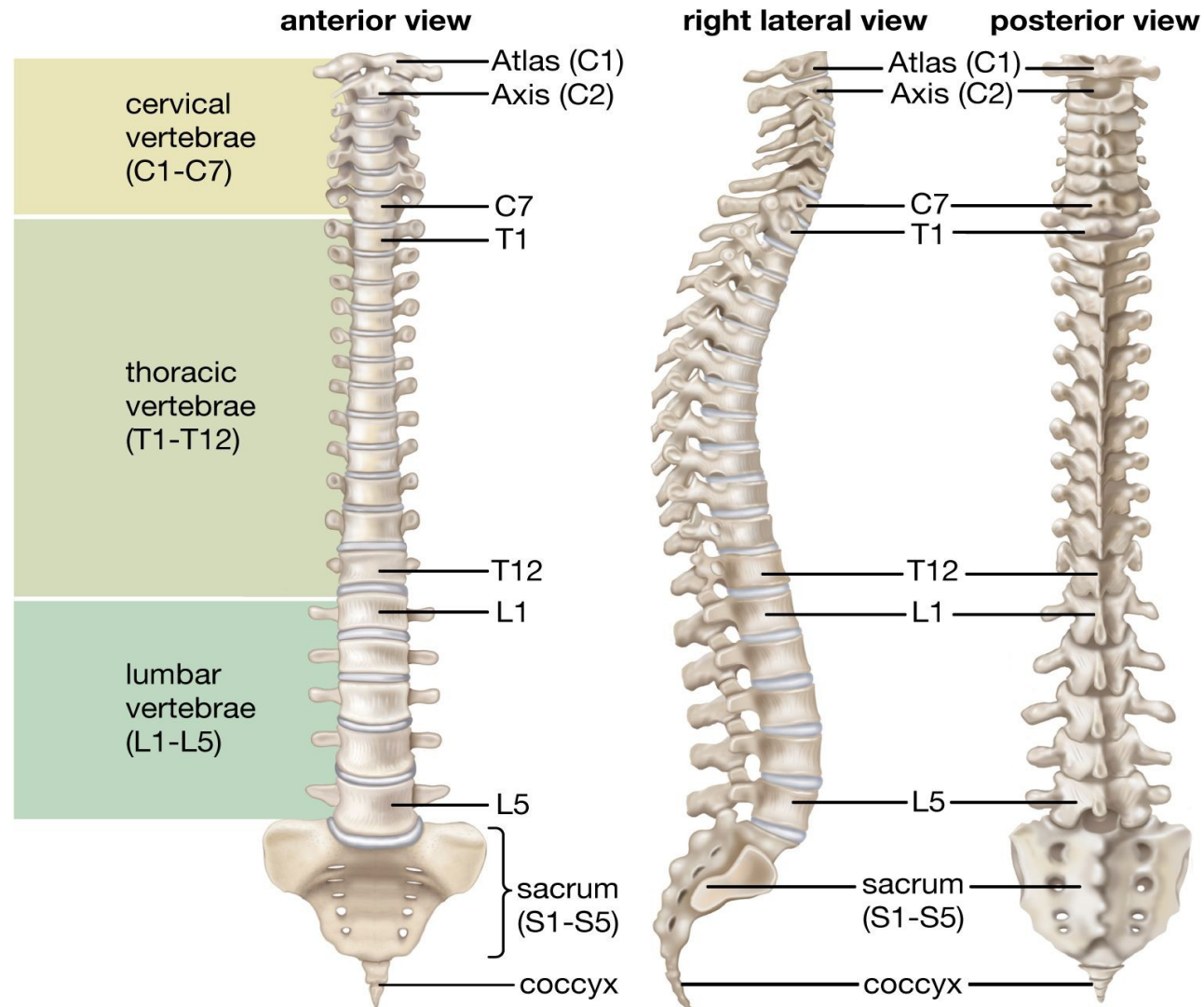

Spojení Atlas – axis C1- C2

https://youtu.be/am_OPxAXGK4

The first two cervical vertebrae: the atlas and the axis

Dens (odontoid process)

Joint that permits nodding (as in indicating “yes”)

Anterior arch of atlas

Axis

Posterior arch of atlas

Atlas

Ligament that enables rotation (as in shaking the head to indicate “no”)

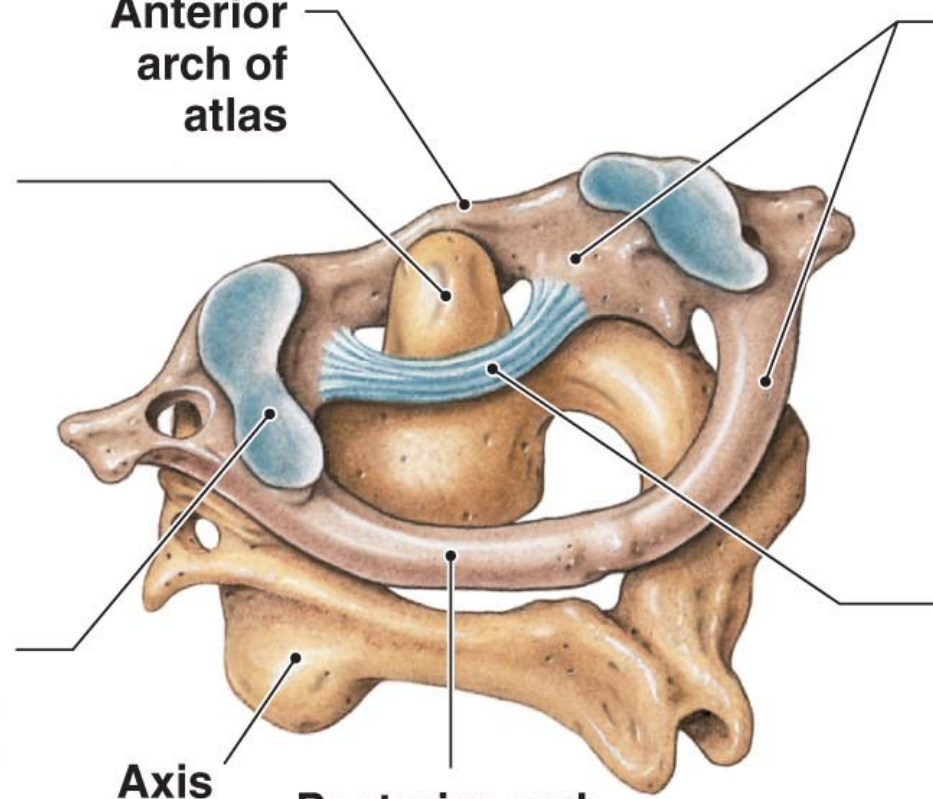

https://www.google.cz/search?q=outputs+nerves+from+vertebrae&tbm=isch&ved=2ahUKEwif_oXR1sz7AhXUXgIHHTCcb2UQ2cCegQlABAA&eq=outputs+nerves+from+vertebrae&gs_lcp=CgNpbWcQAzoFCAAQgAQ6BAGAEEM6BgBAEAcQHjoICAAQCBABEB50tYzYgHFg6HVoAXAAeACACMBiAGSEpiBBBDguMT0YAQCgAQGqAQcnd3Mtd2l6LWltZ8ABAQ&scient=img&ei=z3WCY8XdtsNI-gPsIeqAV&bih=255&biw=628#imgc=YcdxTPfBR3n5M



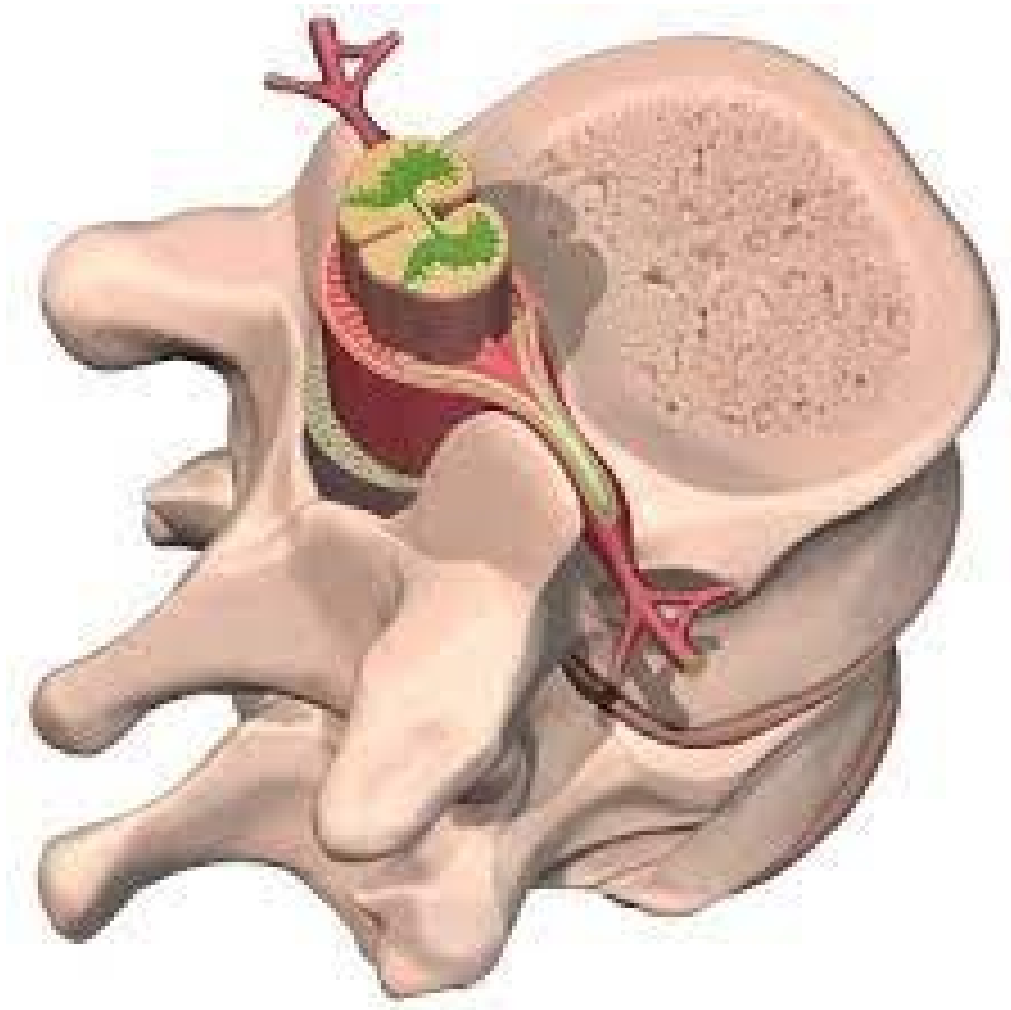

vertebra,

Obratel, stavba
vertebrae



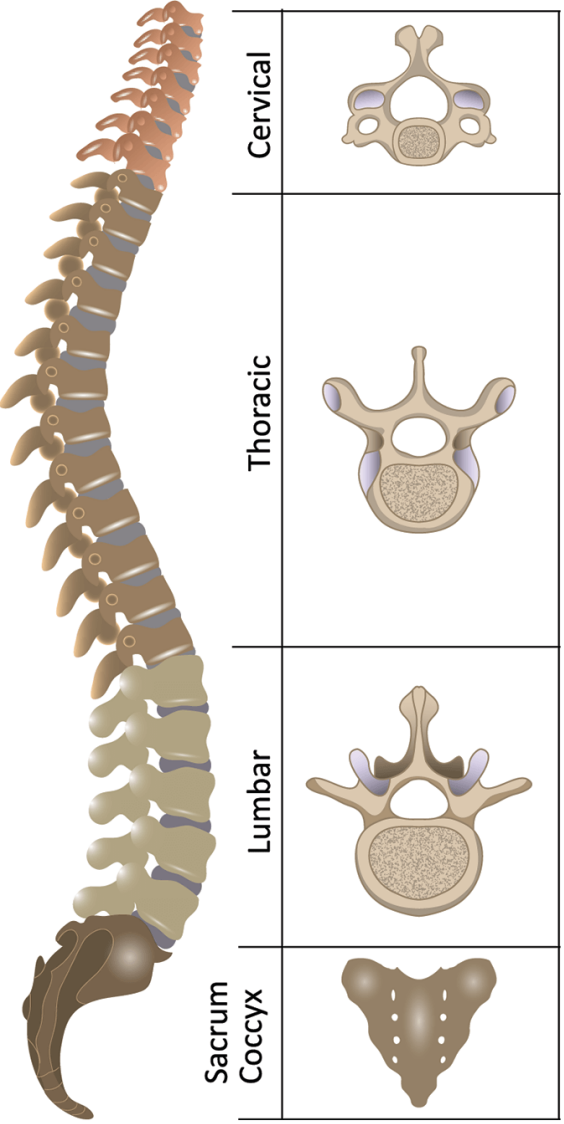

https://www.google.cz/search?q=vertebrae&source=lmms&tbm=isch&sa=X&ved=2ahUKEwjT0lvQ1sz7AhVcSKQKHb9aAa4Q_AUoAXoECAIQAw&biw=628&bih=255&dpr=1.5#imgc=10ycP55HTTWIAM

Meziobratlové ploténky, discus intervertebralis



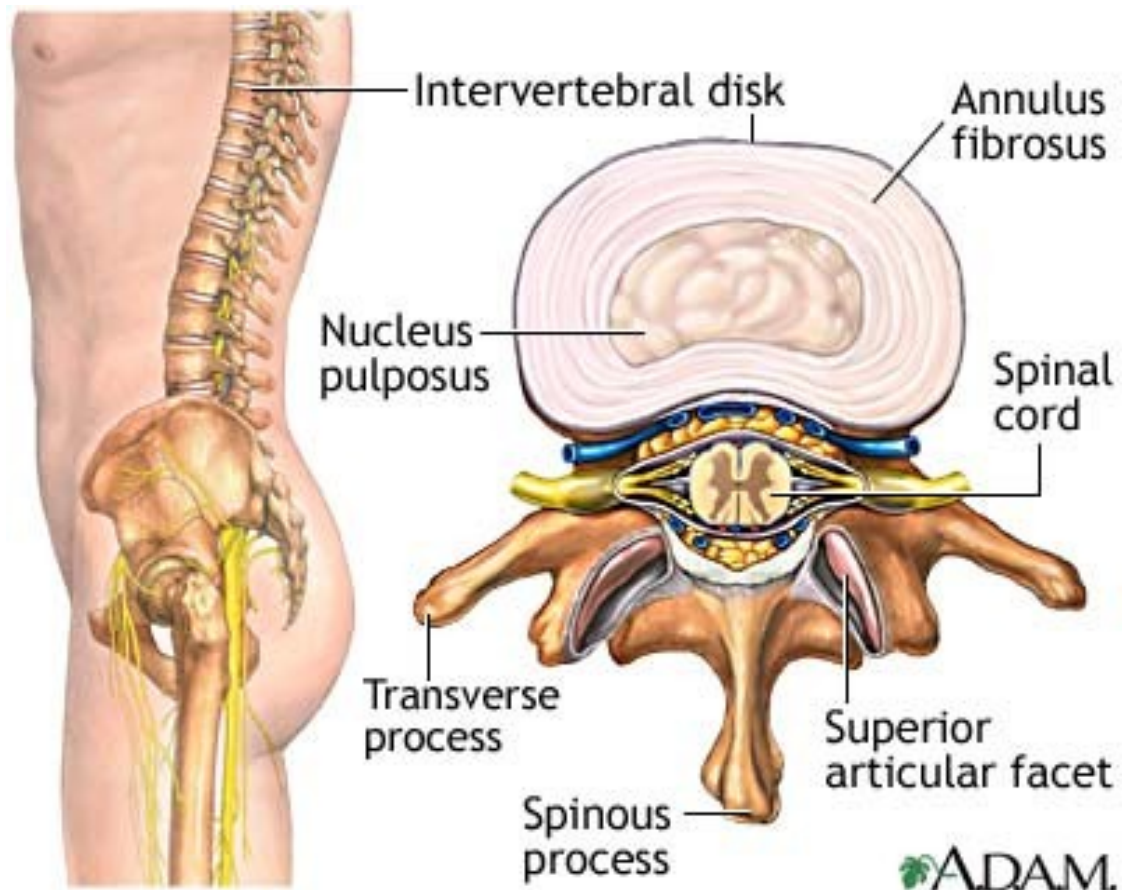

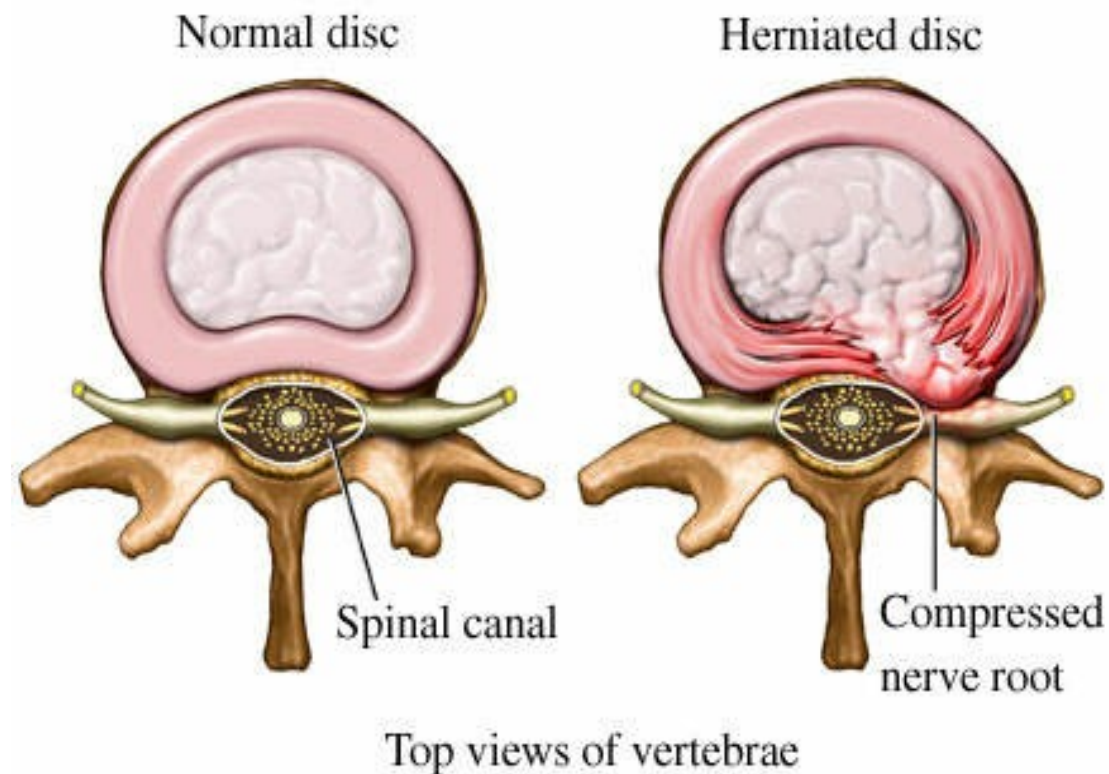

https://www.google.cz/search?q=discus+intervertebralis&tbm=isch&ved=2ahUKEwjz69O118z7AhX-xglHHDwC5QAQ2-cCegQJABAA&oq=discus+inter&gs_lcp=CgNpbWcQARgAMgUABCBADIECAAQHjIECAAQHjIECAAQHjIECAAQHjIECAAQHjGCAAQBR AeMgYIABAEb4yBAGAEb46CAGAEIAEELEDQJABBDULQJWLkhYNYvaABwAHgAgAGqAogBgwySAQUOLjguMZgBAKABA aoBC2d3cy13aXotaW1nwAEb&scient=img&ei=Q3aCY7O-NP6Ni-gP0OGtgAk&bih=255&biw=628#imgrc=qNgHlkOmRuirAM

https://www.google.cz/search?q=prolaps+discus+intervertebralis&tbm=isch&ved=2ahUKewjkrMGE2Mz7AhWRNewKHTR9D9gQ2-cCegQIABAA&og=prolaps+discus+intervertebralis&gs_lcp=CgNpbWcQAzoFCAAQgAQ6BggAEAcQHjoECAAQHIDLLiaQGcRqGgACAB4AIA80QGIAYgIkgEFNC40LjGYAQcQAQgQAQntd3Mtd2l6LWltZ3ABAQ&scient=img&ei=R3eCY6TtJHrsAe0-r3AD4Q&bih=255&biw=628#imgsrc=iJK64SpwG6sGaM

Hrudník, Thorax



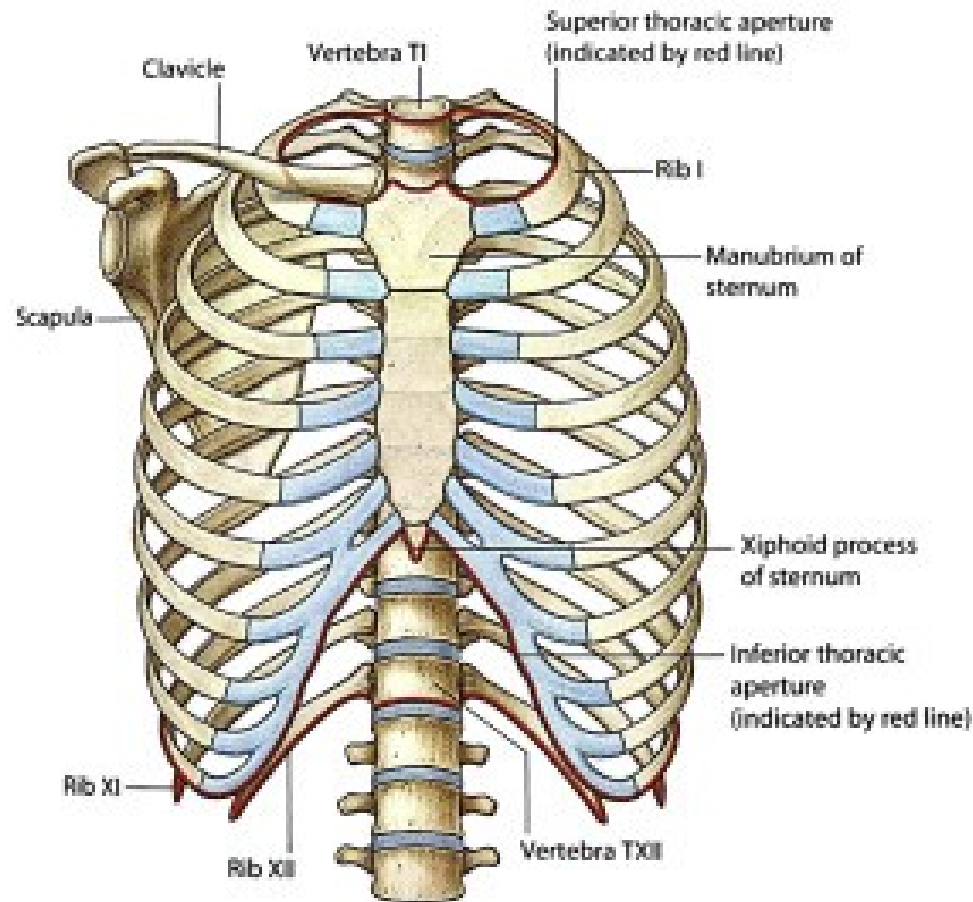

**Bony framework of thorax
(anterior view)**



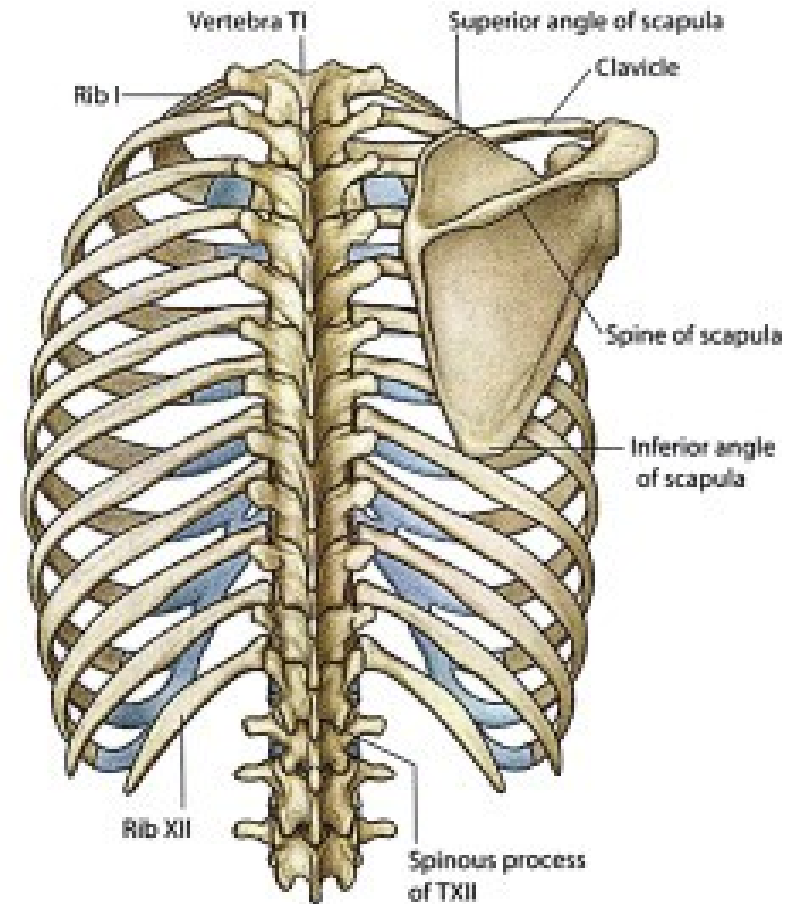

**Bony framework of thorax
(posterior view)**

Pletenec horní končetiny

<https://youtu.be/D3GVKjeY1FM>



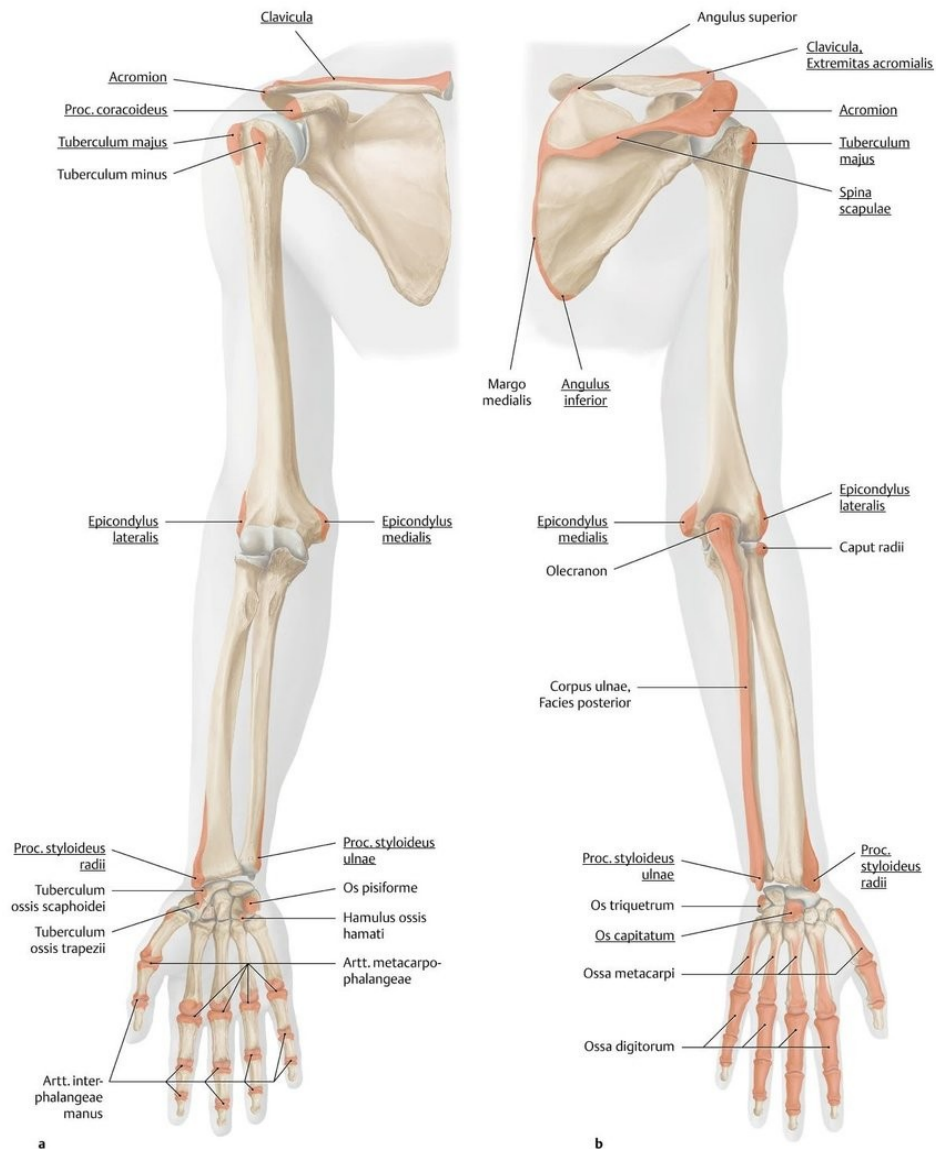

https://www.google.cz/search?q=extremistas+superior.&btn=is&ved=>zahUKewIOo.ngcztzAhN8XbkQKH6xkMnSQ2-cccgUQAABAq&oq=extremistas+&gs_lcp=CgmpubwCOARgmBmTgcIABCAABBATMgcIABCBACBBATMgcIABCABBATMgcIABCBABBTogCQBBDdgAIBCAABDDGCAAOBXAeOggIABCABBBCAzoECAAQHIDvCFjqrZCCOWegACA4AIAB-qKZCC0UEGFNNtIJlJyGAOCGAQGAtmd3MtDzLWltZ8ABBAQ&client=img&ei=33CI7Y664fSGnkwxlyVvYCw&dln=-255&biv=-628&#igr=c=pqGF-wluZuI-M

Pánev - pelvis



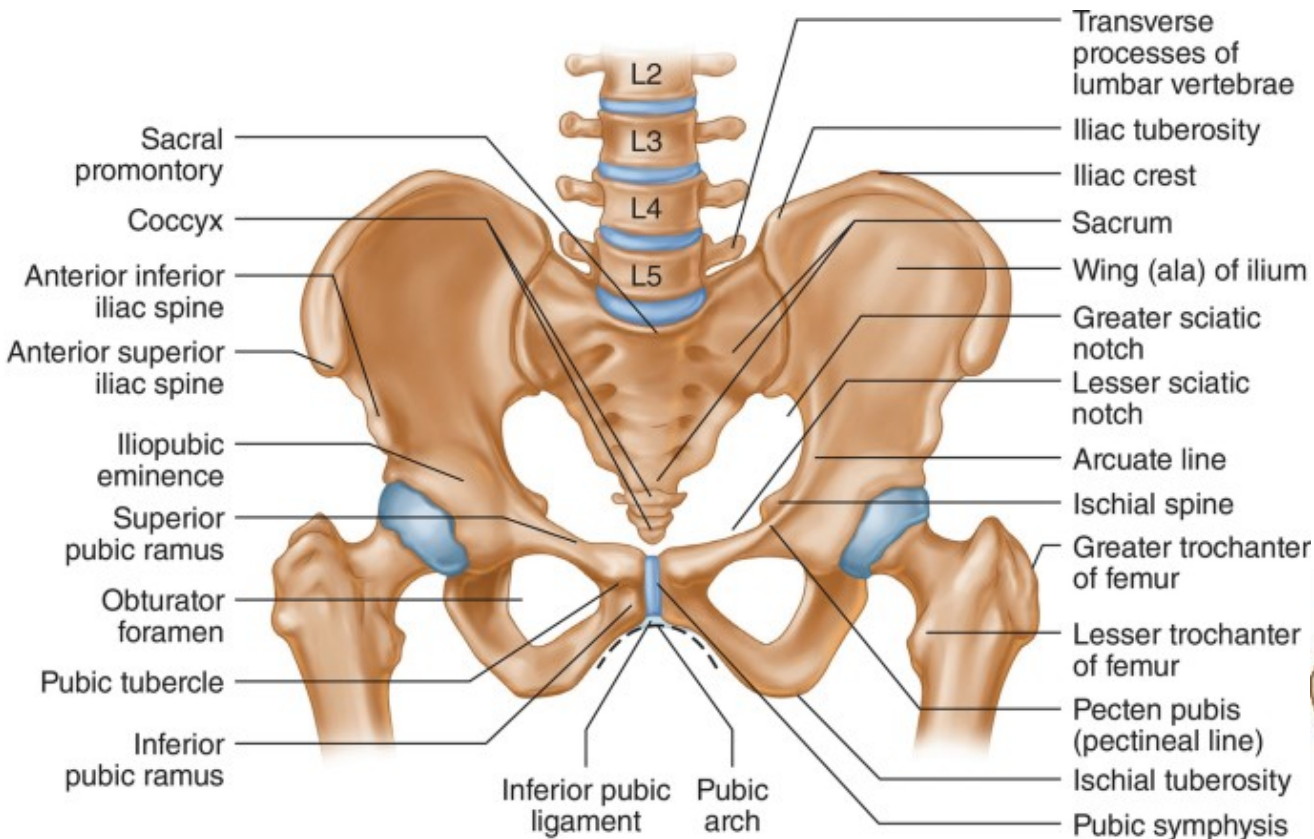

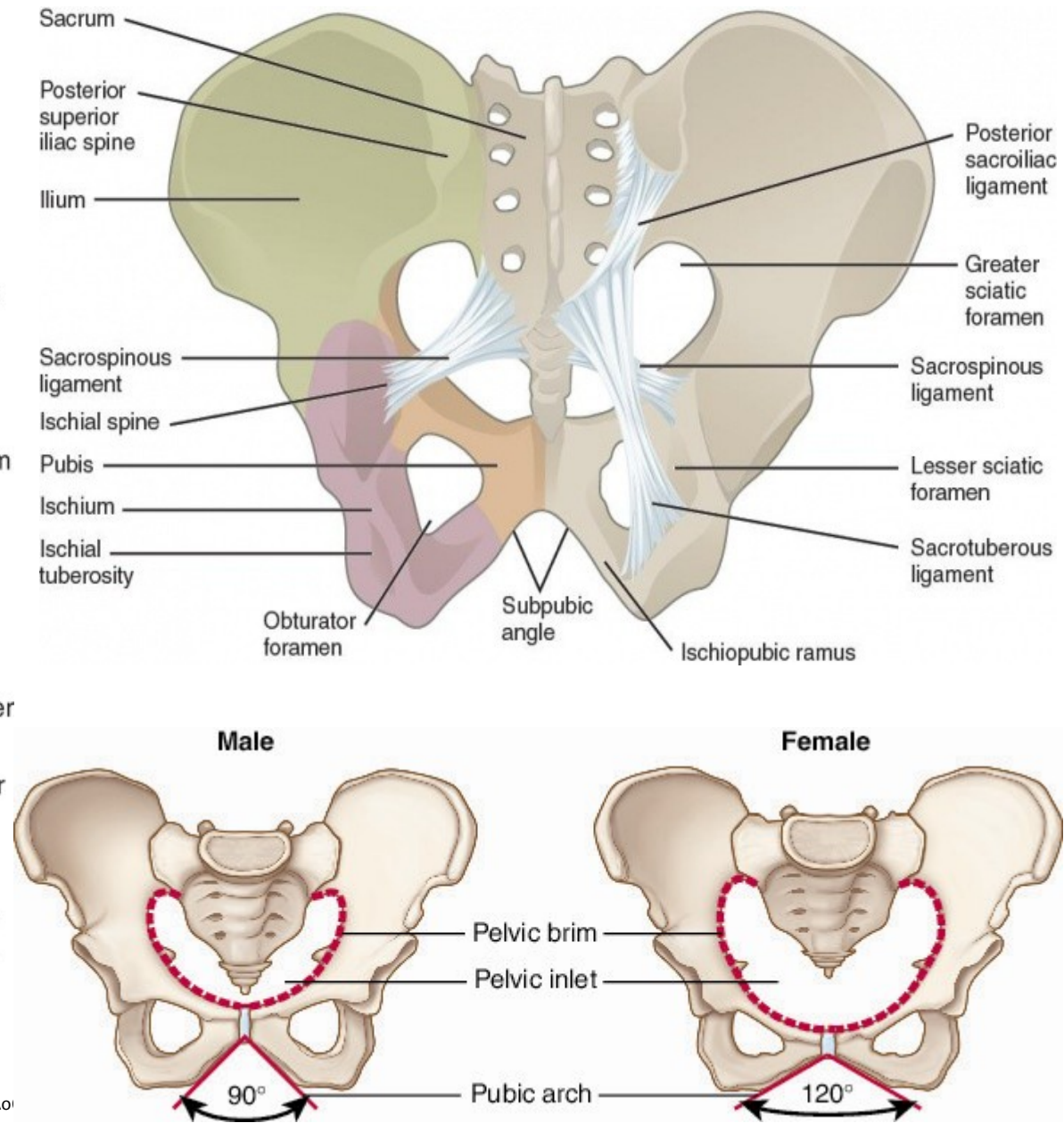

https://www.google.cz/search?q=pelvis&hl=cs&tbm=isch&source=lnms&sa=X&ved=2ahUKEWiqjrHI28z7AhX7iv0HHQ9XAGwQ_AUoAXoECAoAw&biw=1280&bih=609&dpr=1.5#imgrc=BlqFcEMwMyHyOM

<https://nursing.unboundmedicine.com/nursingcentral/view/Tabers-Dictionary/764020/all/pelvis>

Pletenec dolní končetiny

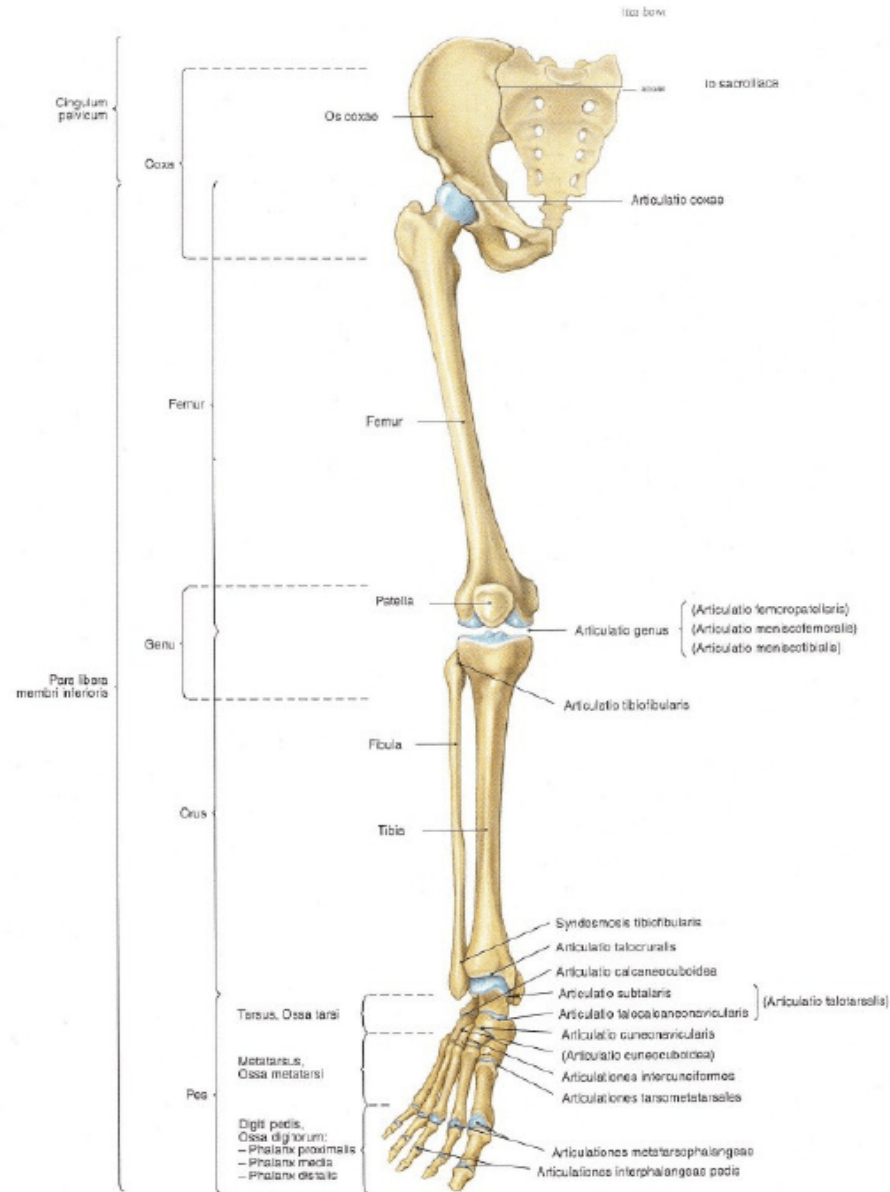

Stavba kloubu

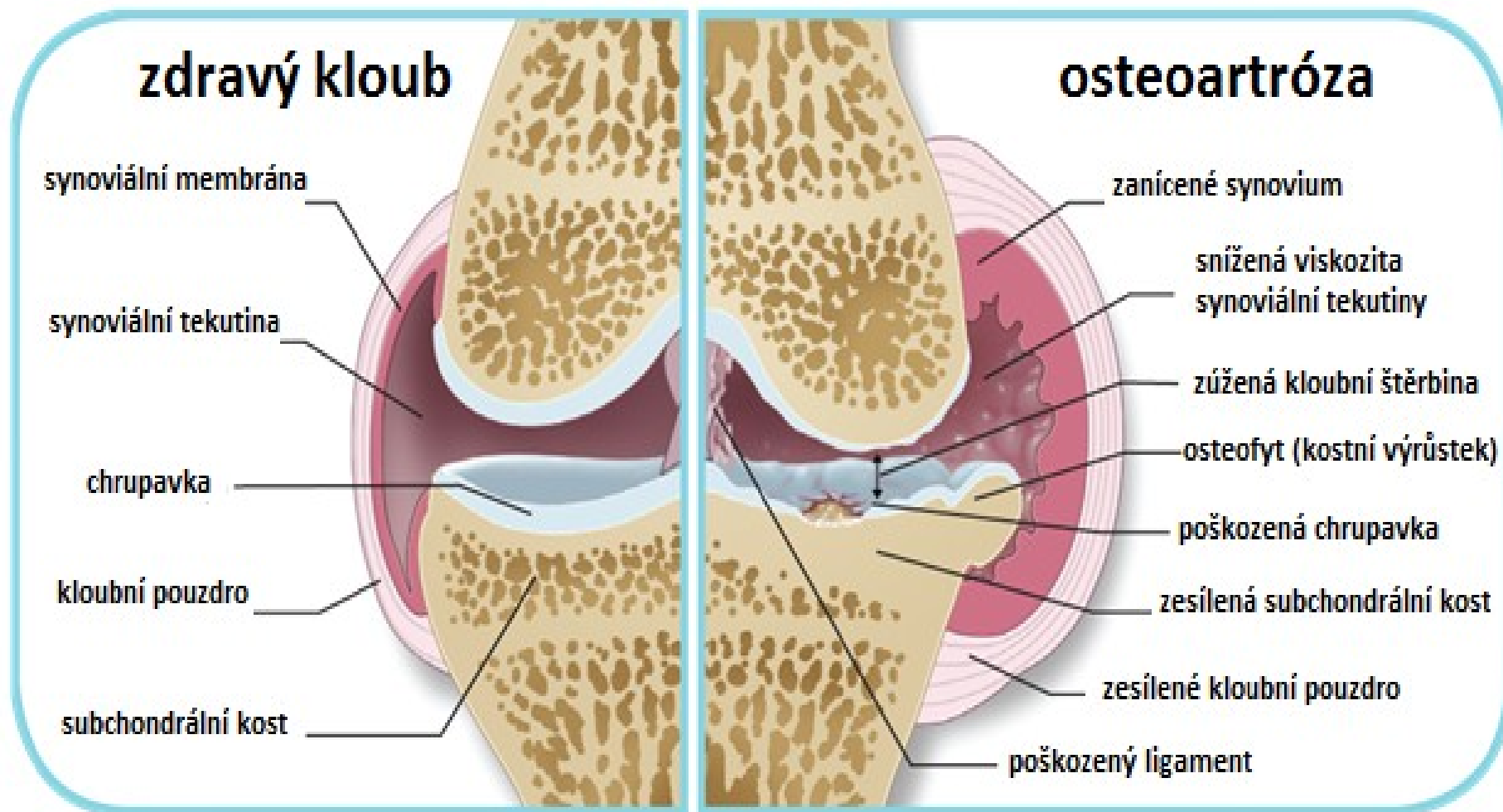

Ramenní kloub

- <https://www.youtube.com/watch?v=D3GVKjeY1FM>



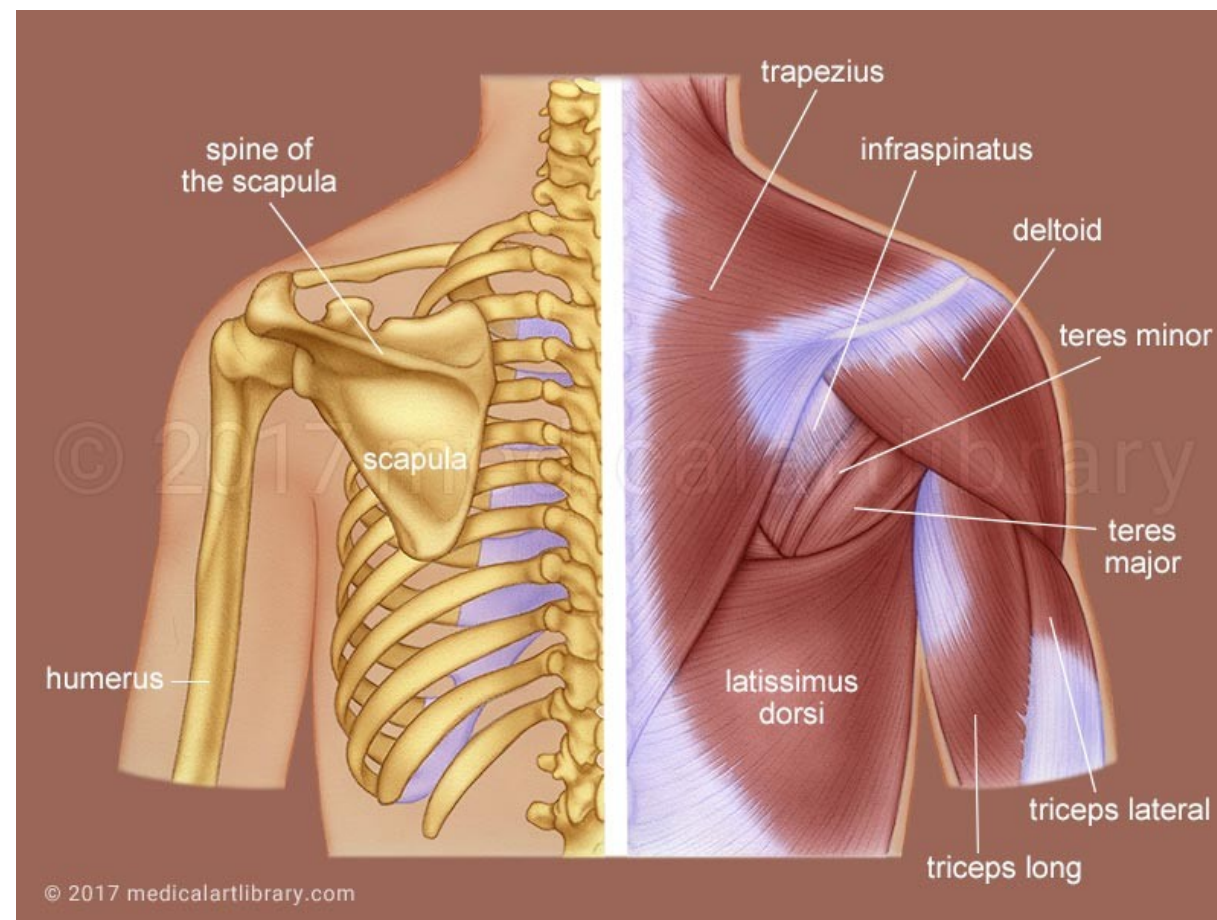

Loketní kloub – articulatio cubiti



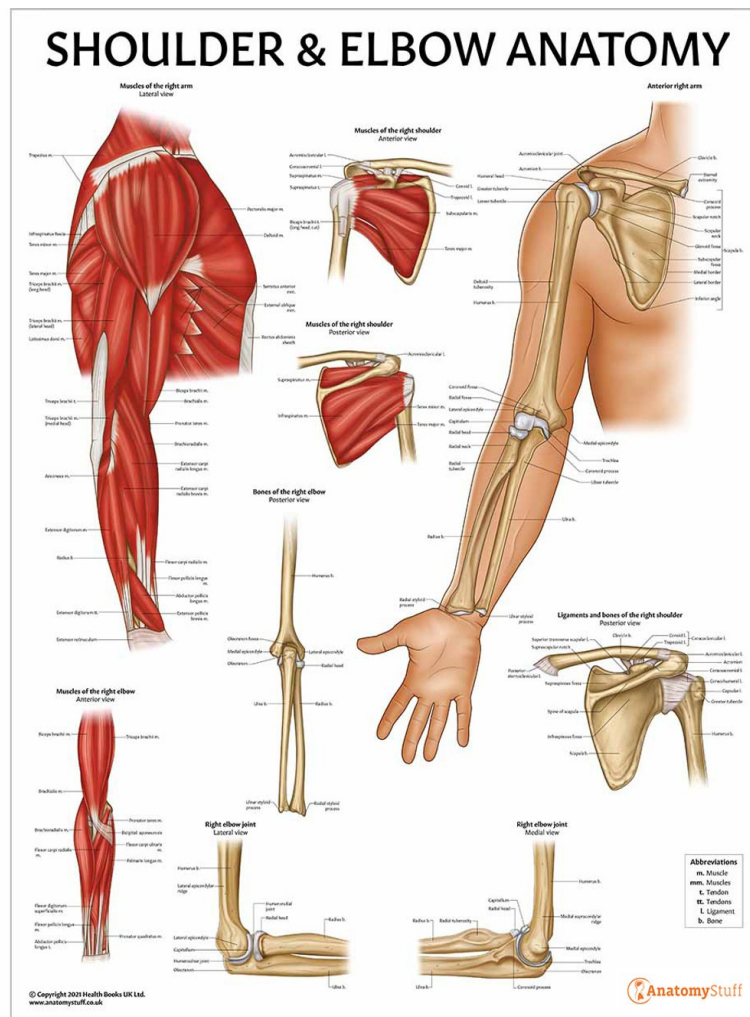

Klouby ruky – articulatio manus



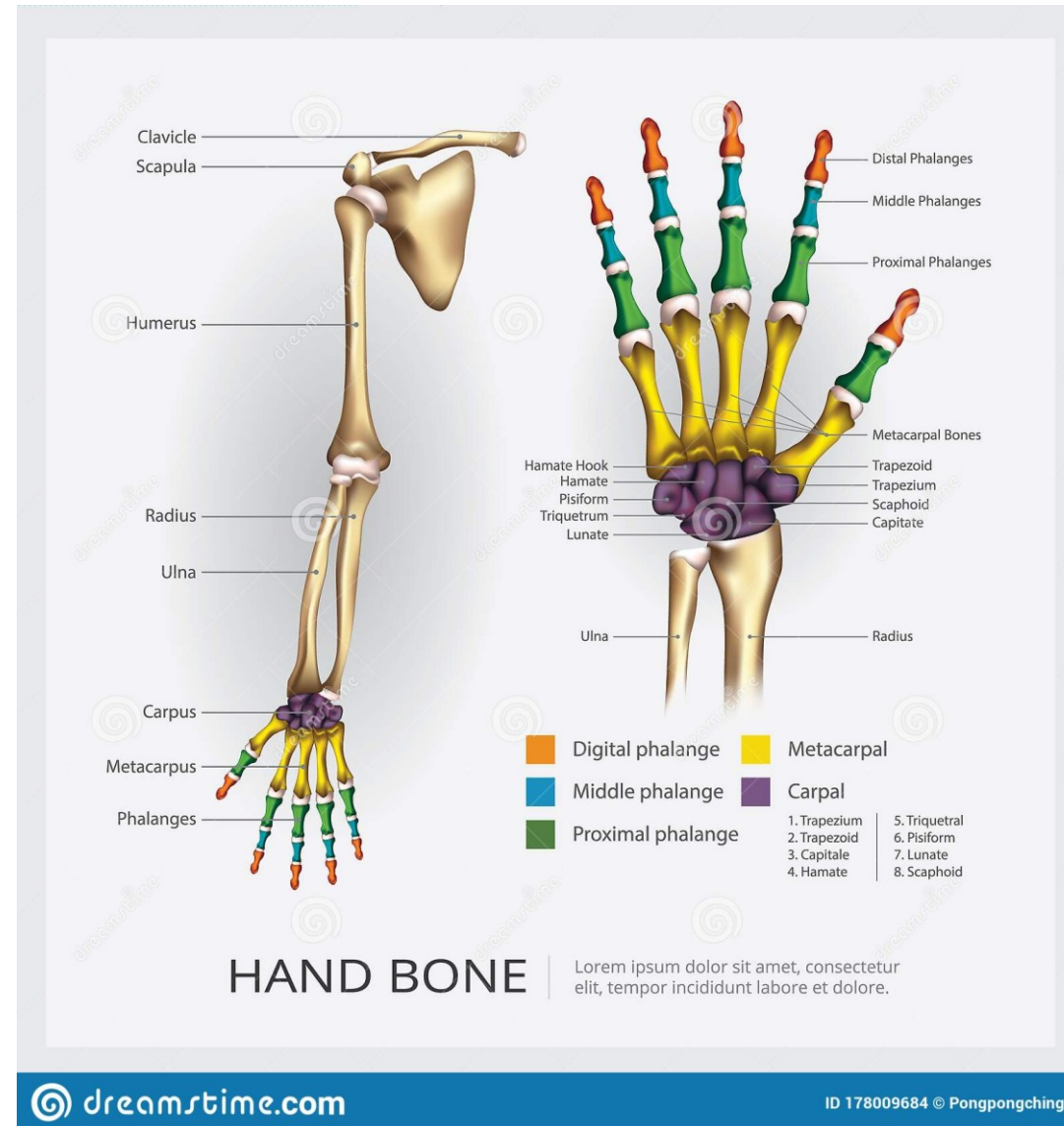

<https://www.dreamstime.com/arm-hand-bone-vector-illustration-arm-hand-bone-image178009684>

Kolenní kloub

- <https://www.youtube.com/watch?v=q-Jxj5sT0g>



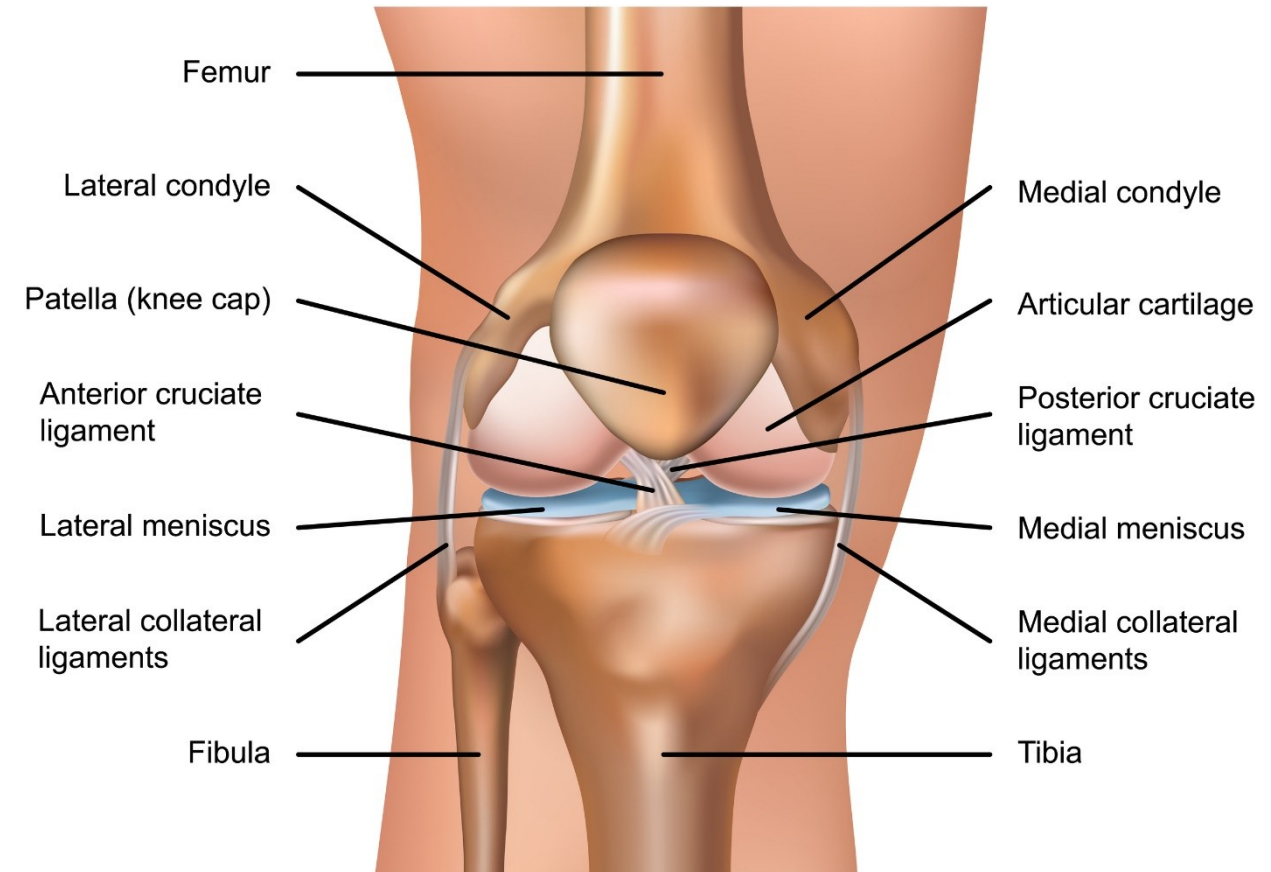

Kloub hlezenní articulatio talocruralis



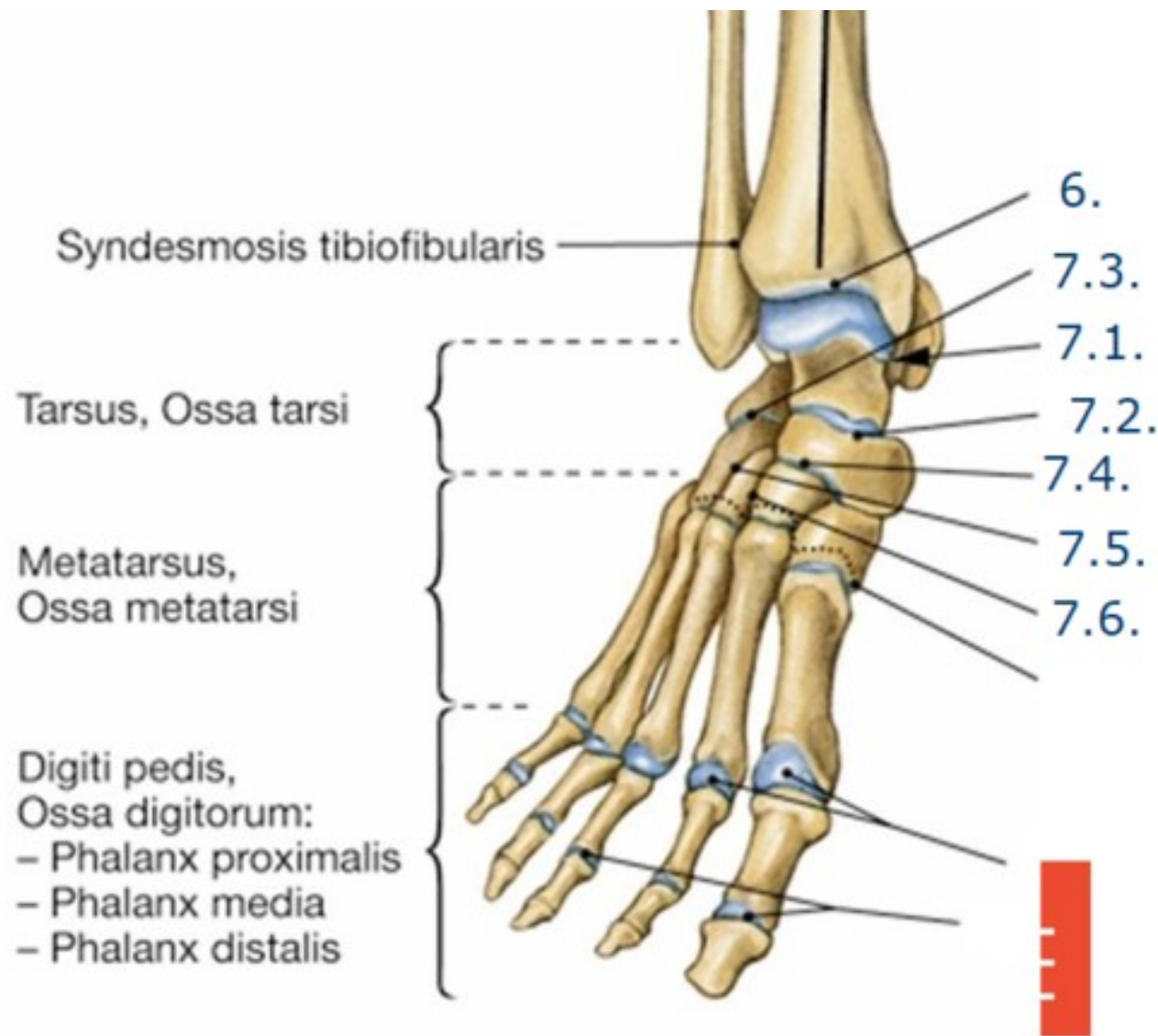

Inervace svalů



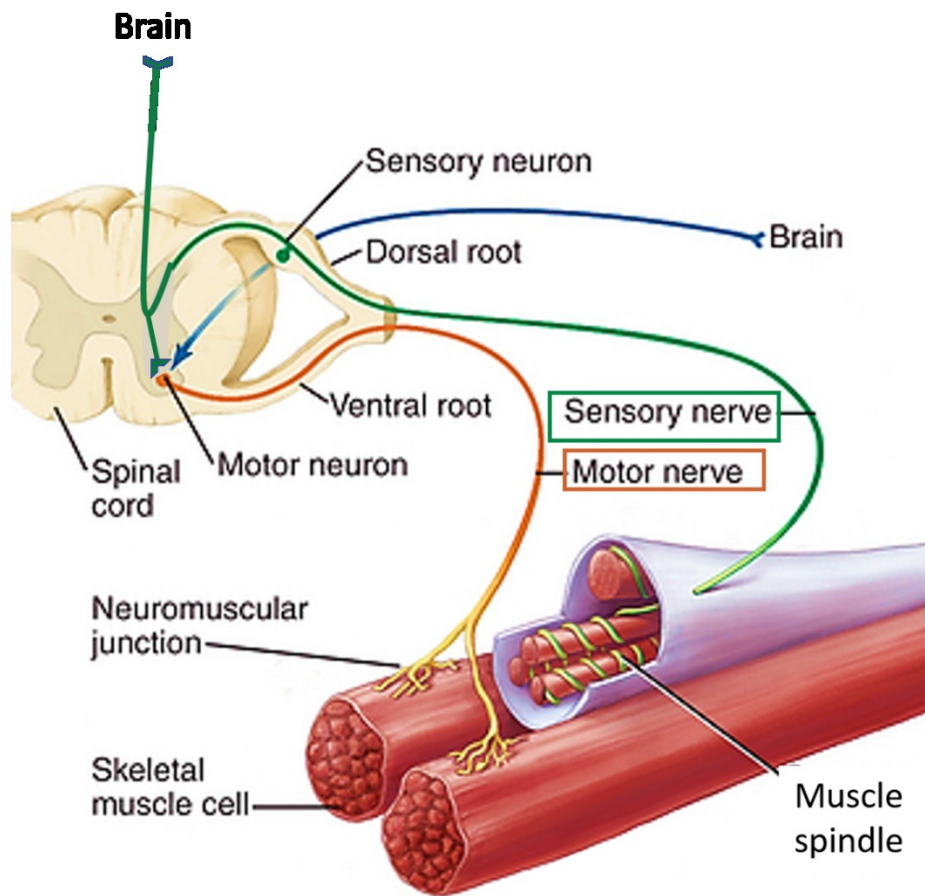

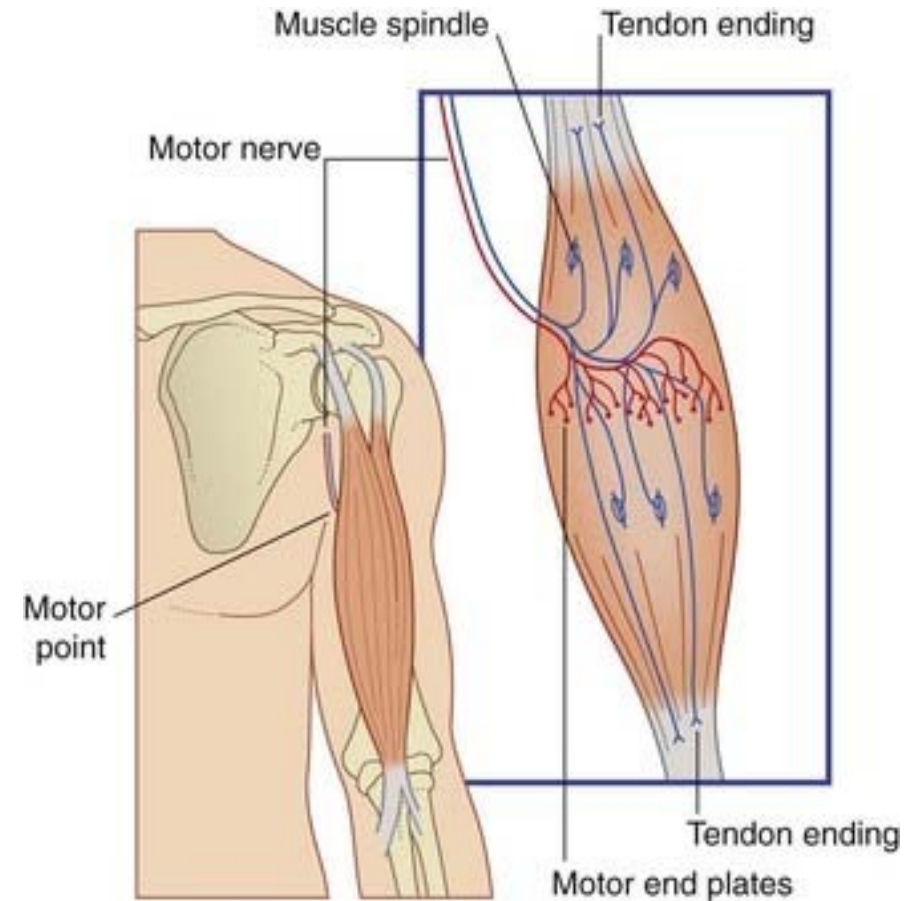

Šlachy - tendinum, vazy - ligamenta



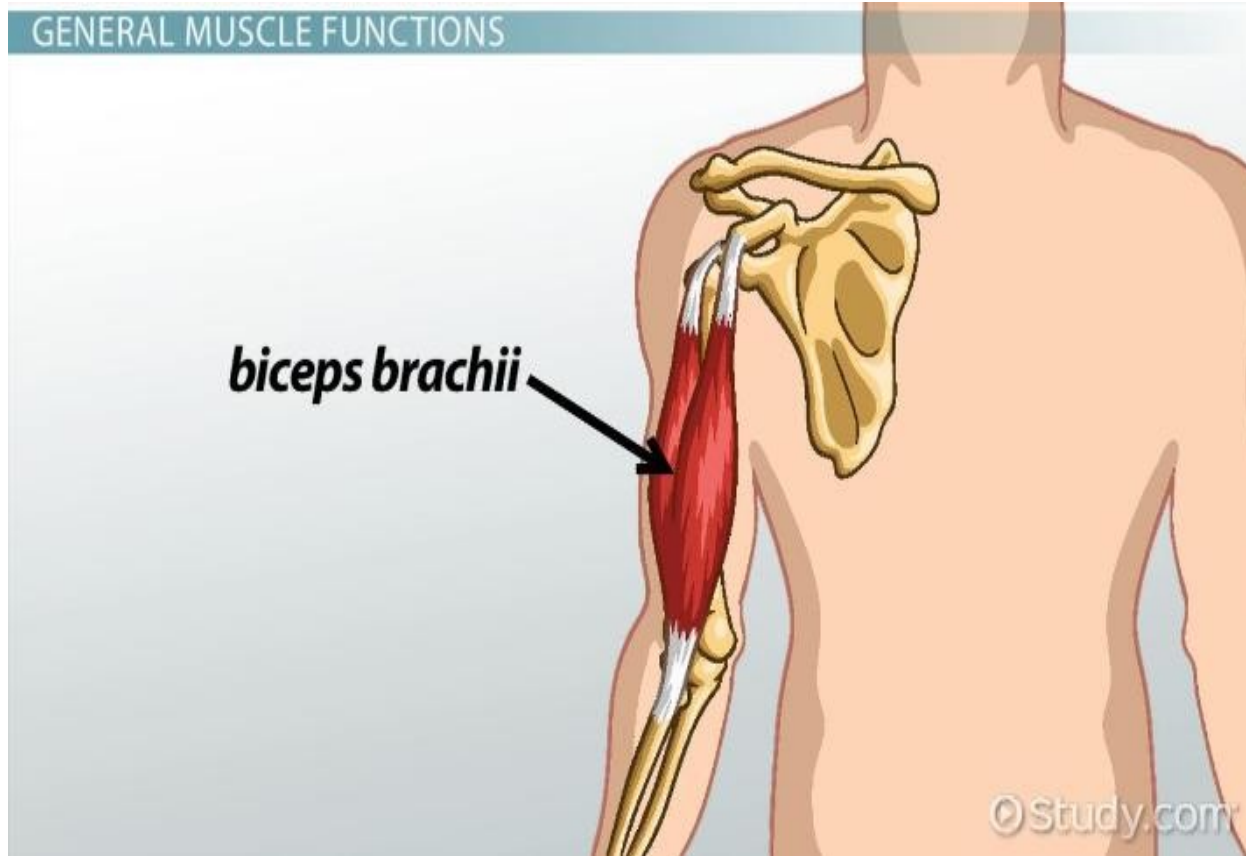

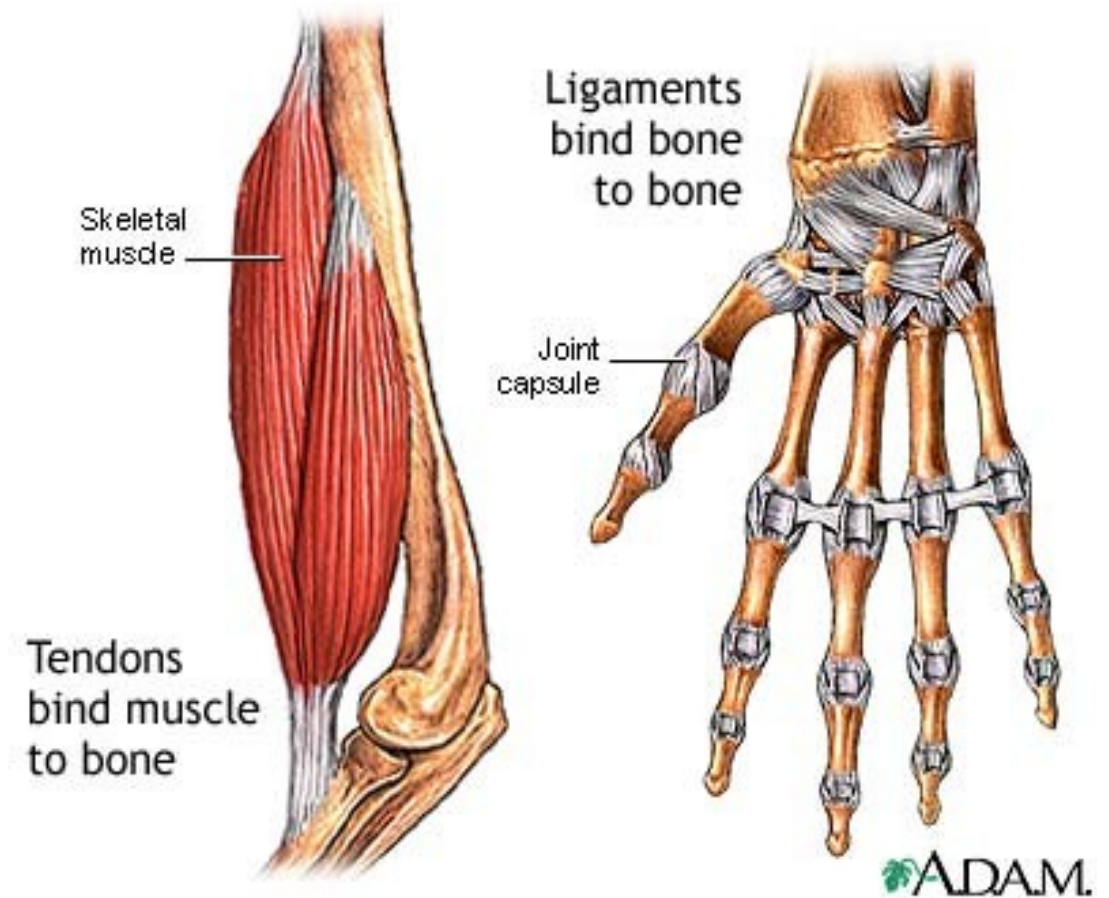

https://www.google.cz/search?q=muscles+head&btn=ischn&ved=2ahUKEwiXqxyQ05cz7AhYhUuQKHQKHOUCCHwQz-cCgGQLABAA&oeq=muscles+head&gs_lcp=cgNbdWwCaZlHCAAOQOQEJHCACAOAQOEZHICAAOQOQEJHCACAOQBRAEBMVCAGAEAUQHnATtMgIBAFEBQDEZILICAACBRAEBMVCAGAEAUQHnATtMgIBAFEBQDEZILICAACBRAEBMB6BQDEIAEIOGQLIABBDOegLlABCBBCAIDxcVjnODGcqrGybcAB4BA0BWA4e8xkGEUNNC4LjluYm54LUJuMZgBAKAABAoBc2d3cy3taotWlnwaEFB&scitnt=img&ei=AowCVSehnvdtTlkGWfHkDgBw&wh=60&biw=1280#imgrc=FUPZWZTXFTY_M



[illegible]

Copyright © 2013 Wolters Kluwer Health | Lippincott Williams & Wilkins

LOWER BACK MUSCLES



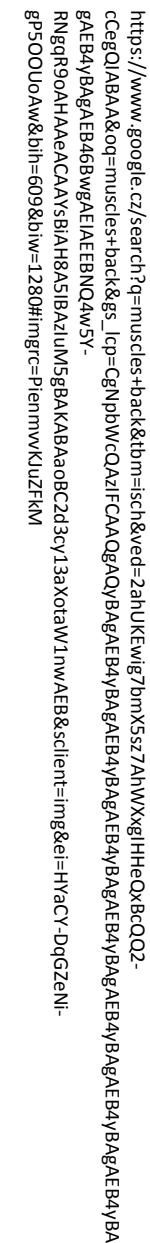

Svaly horní končetiny

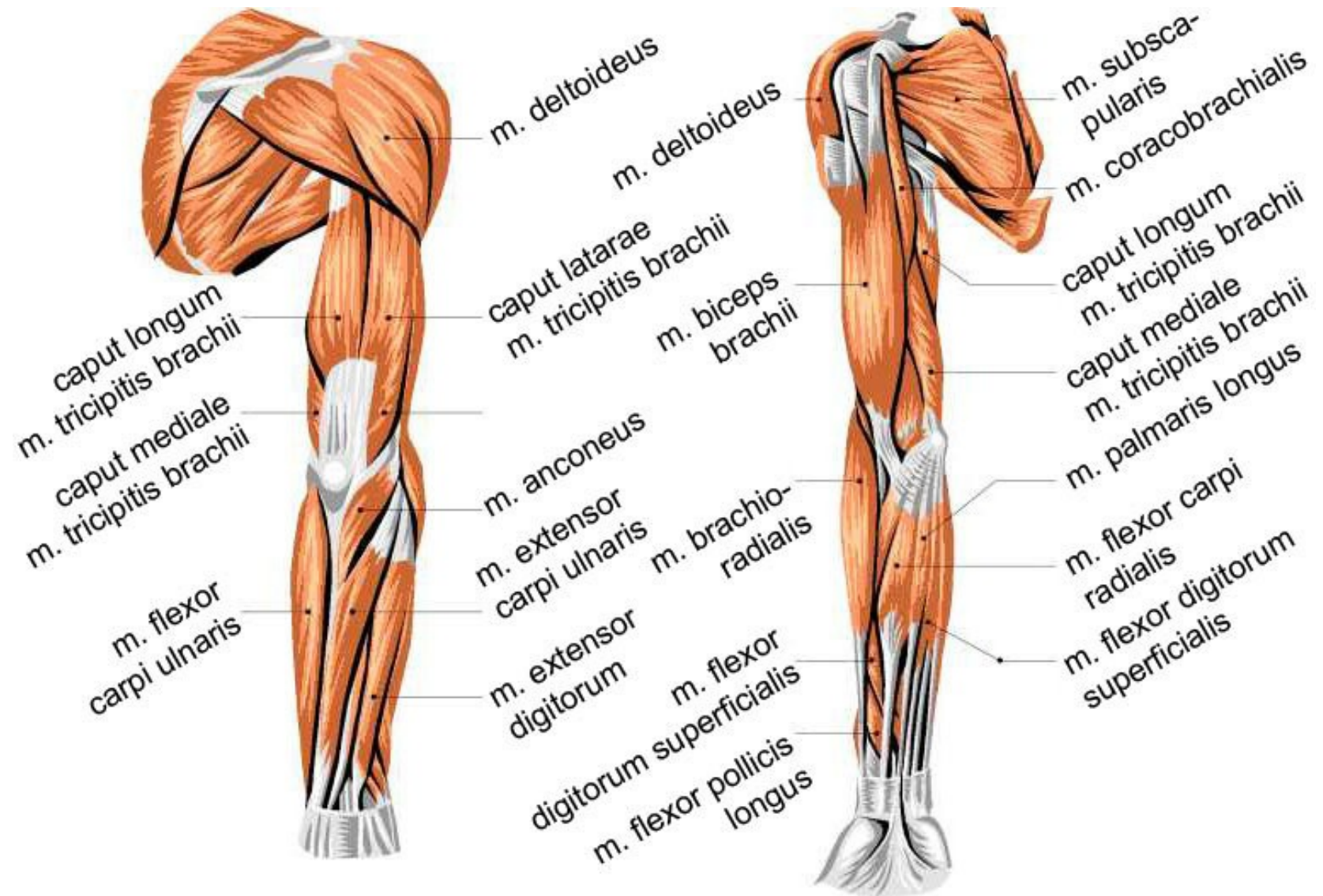

Svaly břicha



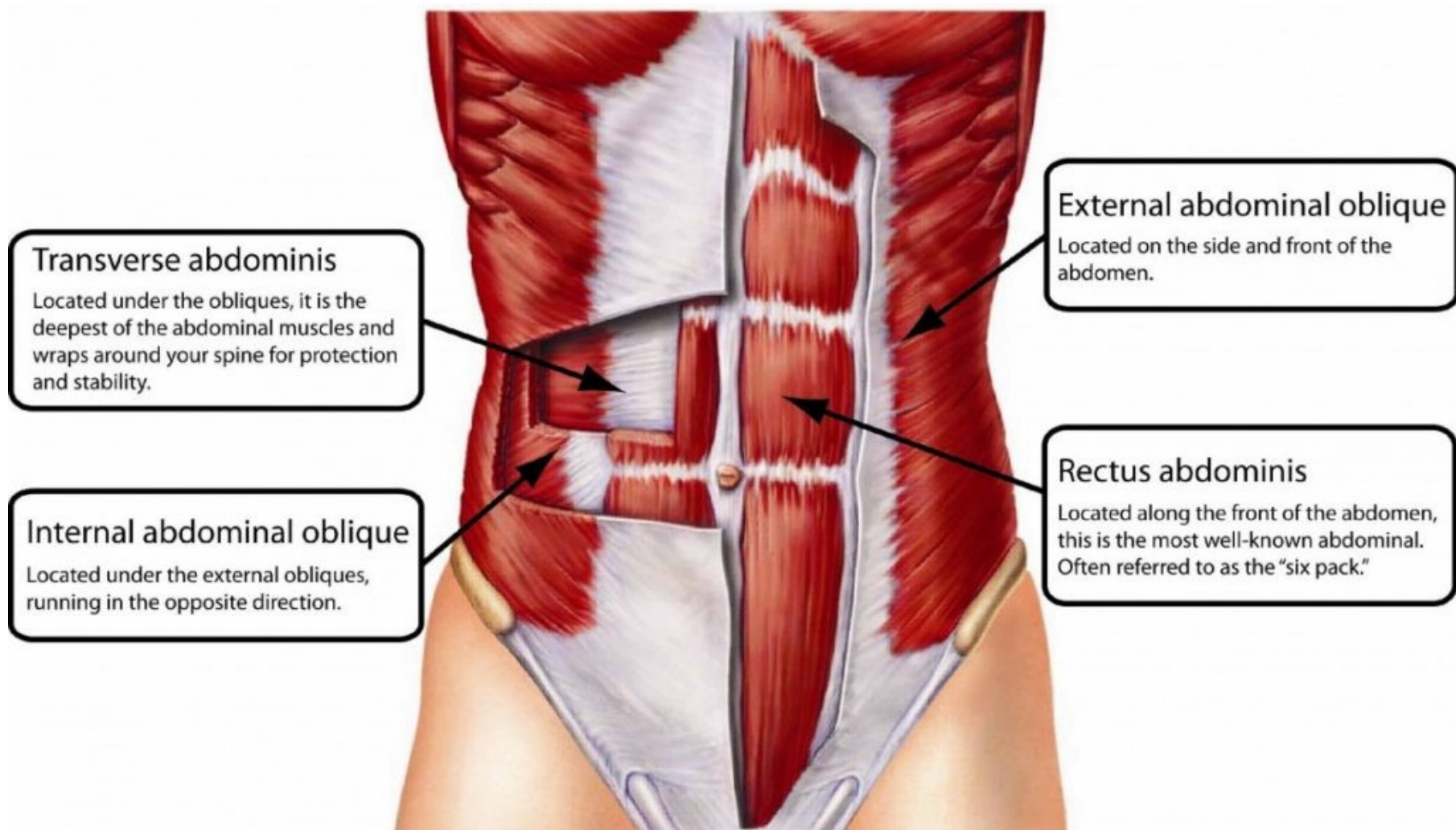

Svaly dolní končetiny

Figure 11-3a An Overview of the Major Skeletal Muscles (Part 6 of 6)



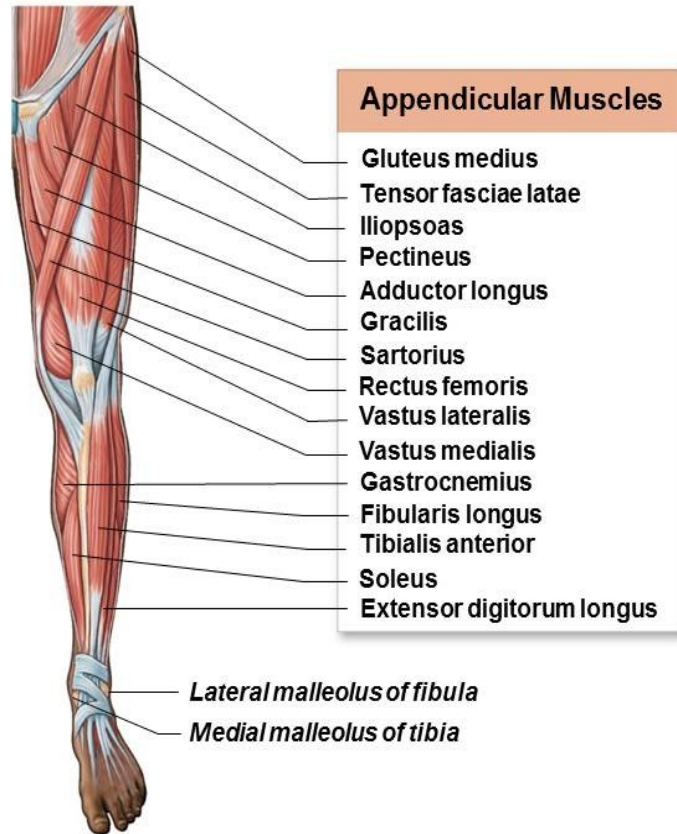

a An anterior view.
ATLAS: Plates 1a; 39a–d

Figure 11-3b An Overview of the Major Skeletal Muscles (Part 5 of 6)



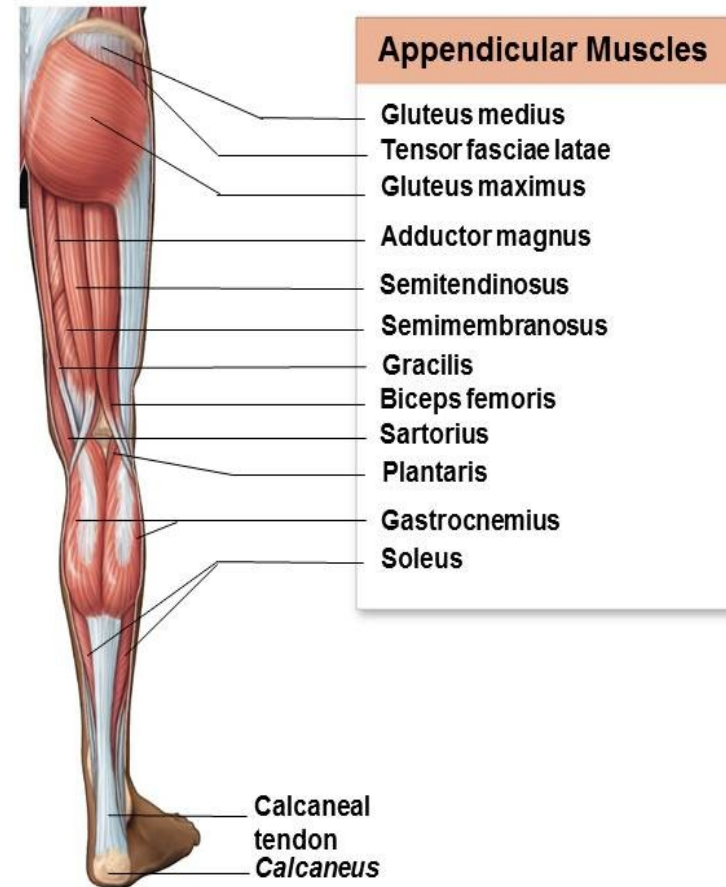

b A posterior view
ATLAS: Plates 1b; 40a,b

Krev – tekutá tkáň

<https://www.youtube.com/watch?v=PK5YbDZODYk>
[Hematopoeza](#)

- <https://www.youtube.com/watch?v=0deCbmh7PHs>
- <https://www.youtube.com/watch?v=IXfEK8G8CUI>
- Přenos kyslíku Ery
- <https://www.youtube.com/watch?v=xEHGIRpGyh4>
- Srážení krve
- <https://www.youtube.com/watch?v=PK5YbDZODYk>
- <https://www.youtube.com/watch?v=DKFSH5MMPLM>
- <https://www.youtube.com/watch?v=R8JMfbYW2p4>
- https://www.youtube.com/watch?v=cy3a_OOa2M
- <https://www.youtube.com/watch?v=x8TLTTyyPfl>
- https://www.wikiskripta.eu/w/Von_Willebrand%C5%AFv_faktor

Lymfatický systém



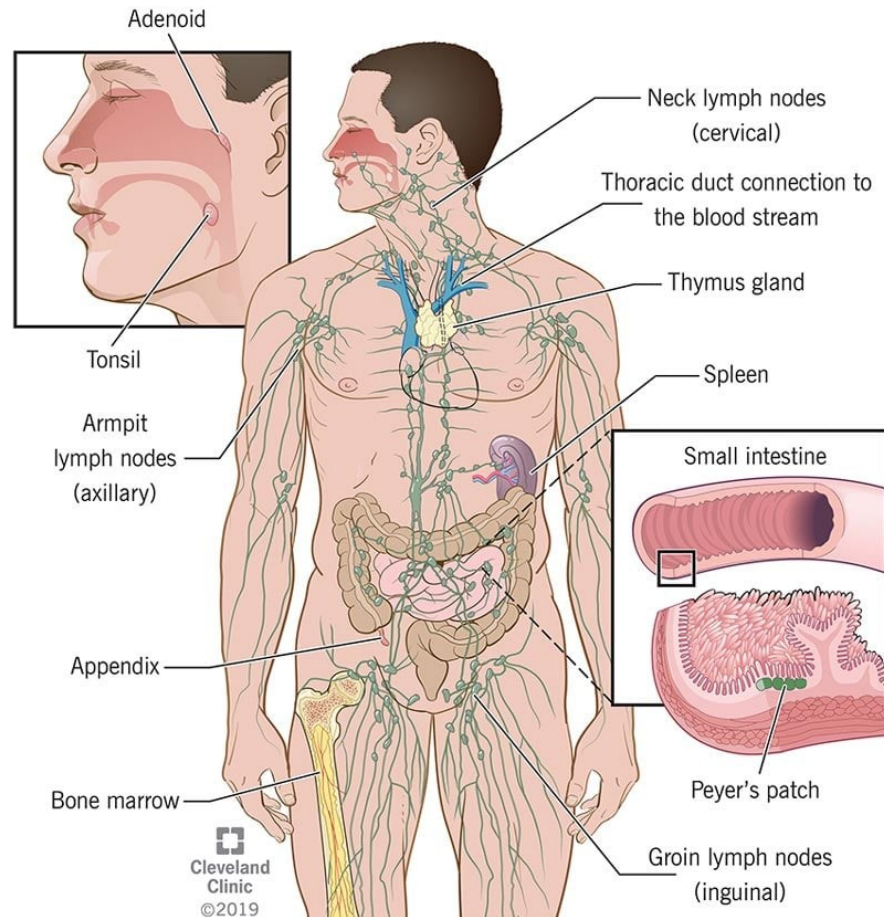

Lymph Capillaries in the Tissue Spaces



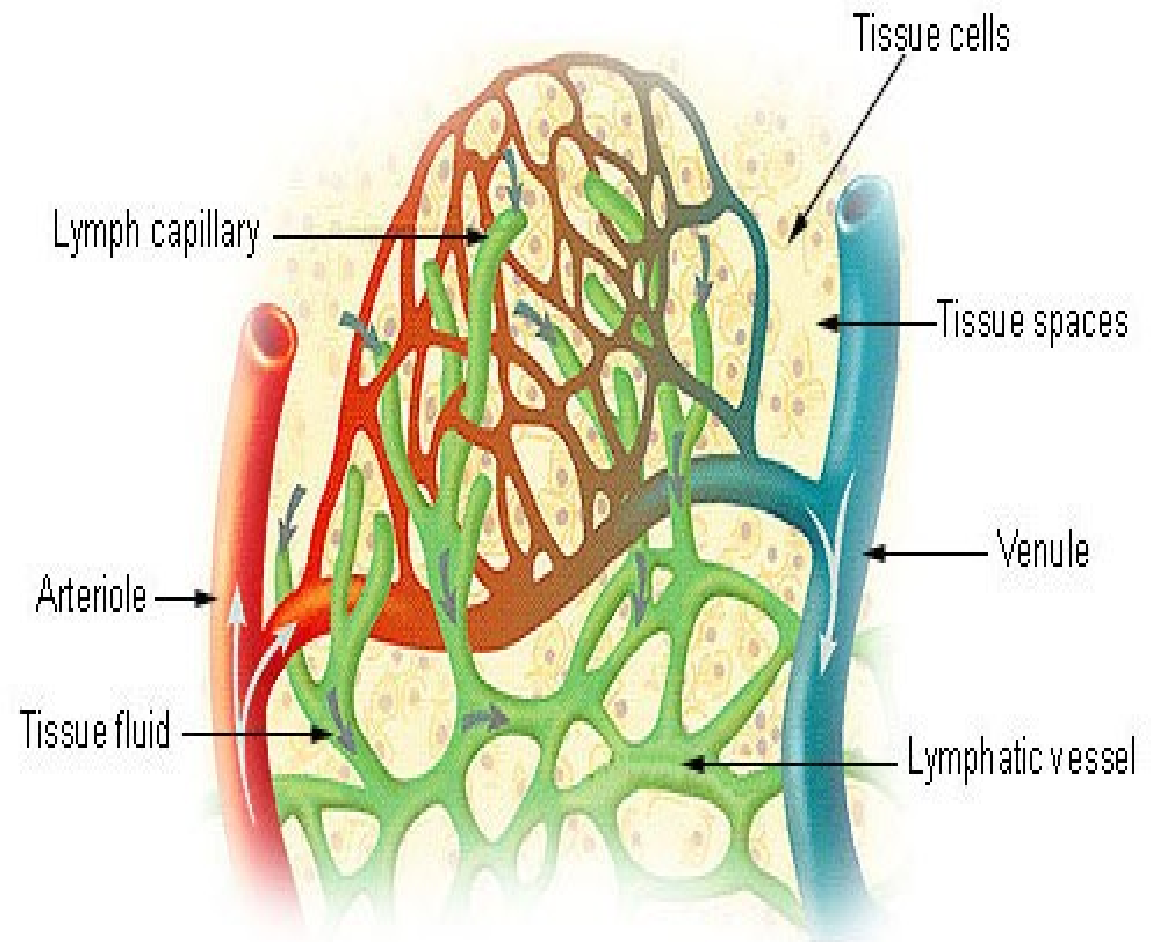

Slezina, *lat. lien, řec. splen*



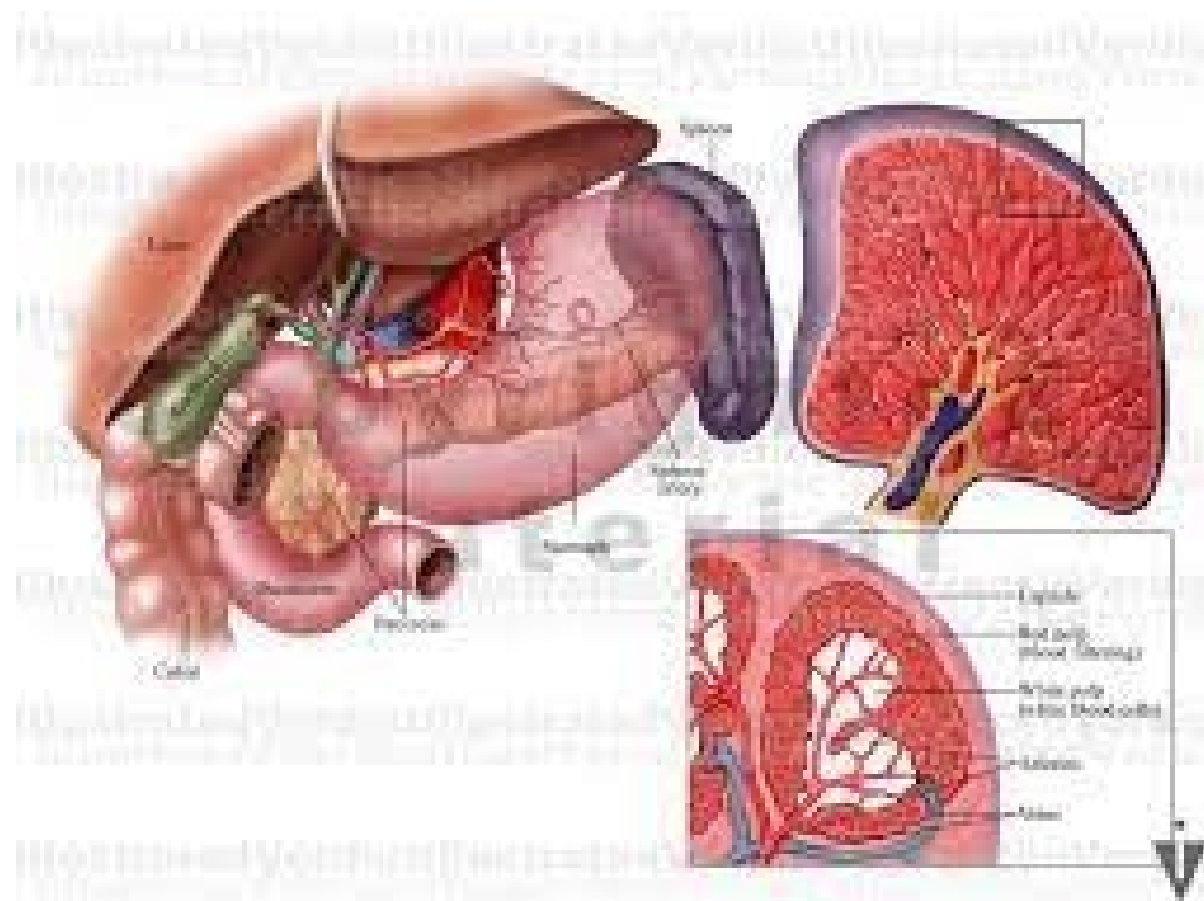

Stavba lymfatické uzliny



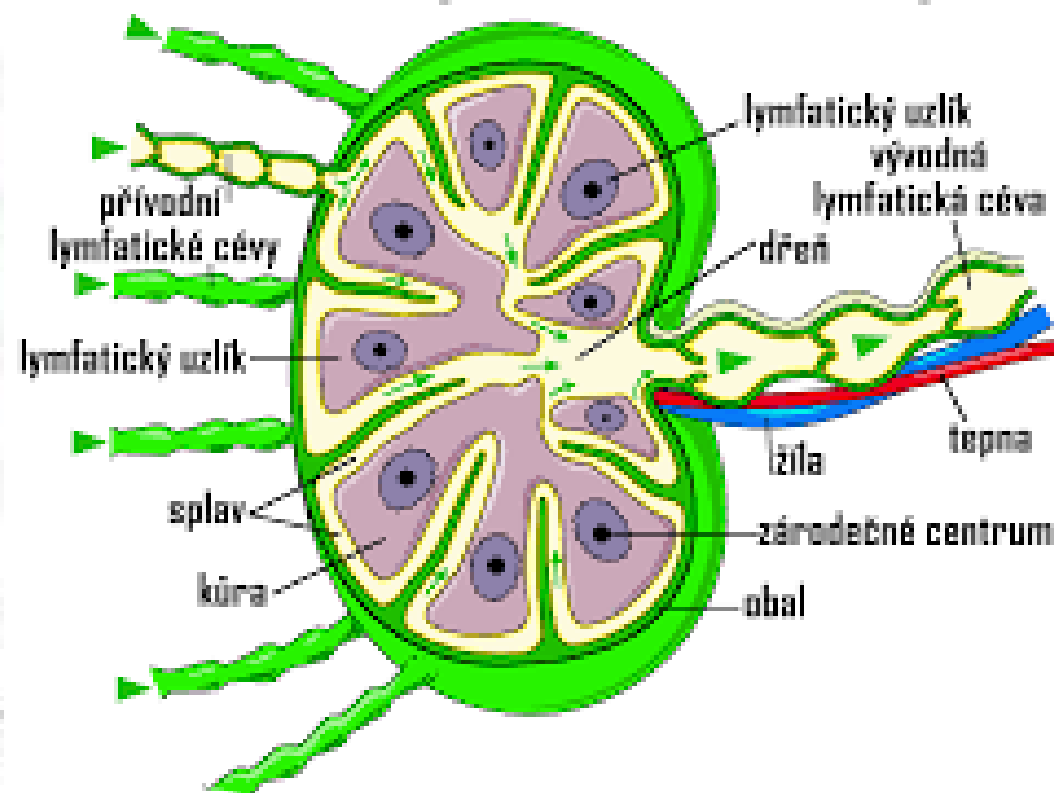

Lymfatický systém

- <https://www.youtube.com/watch?v=cCPyWFK0IKs>
- <https://www.youtube.com/watch?v=IxC-3MpIMUo>
- <https://www.youtube.com/watch?v=IXfEK8G8CUI>

Dýchací systém

Respiratory System

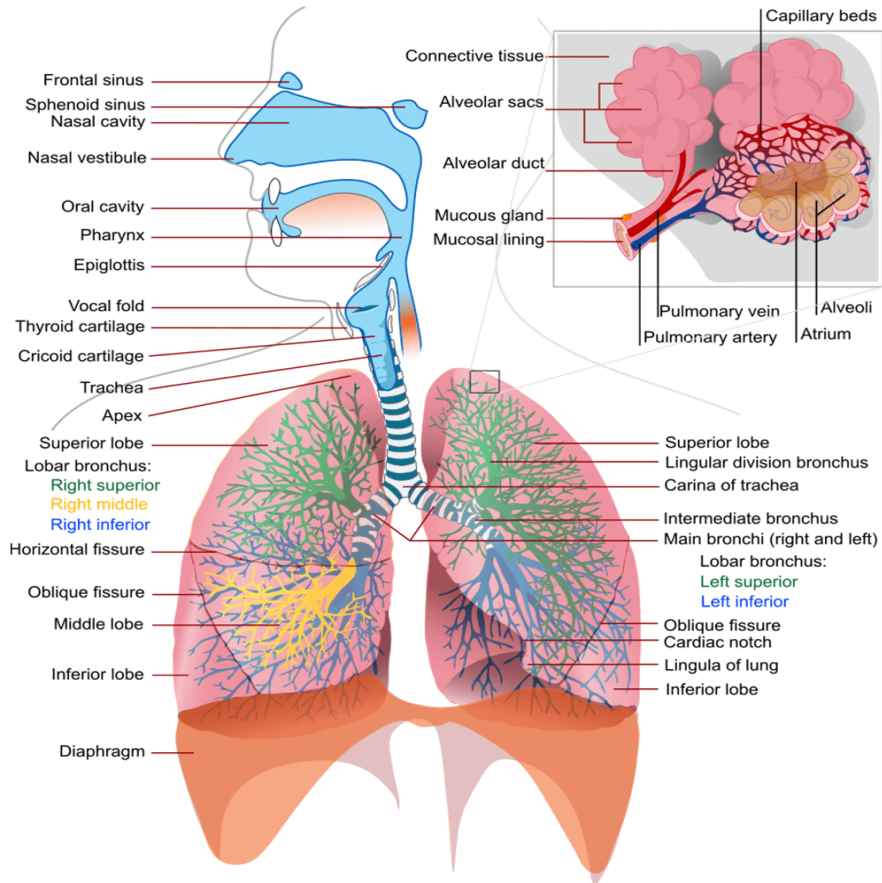

image via: wikipedia.com

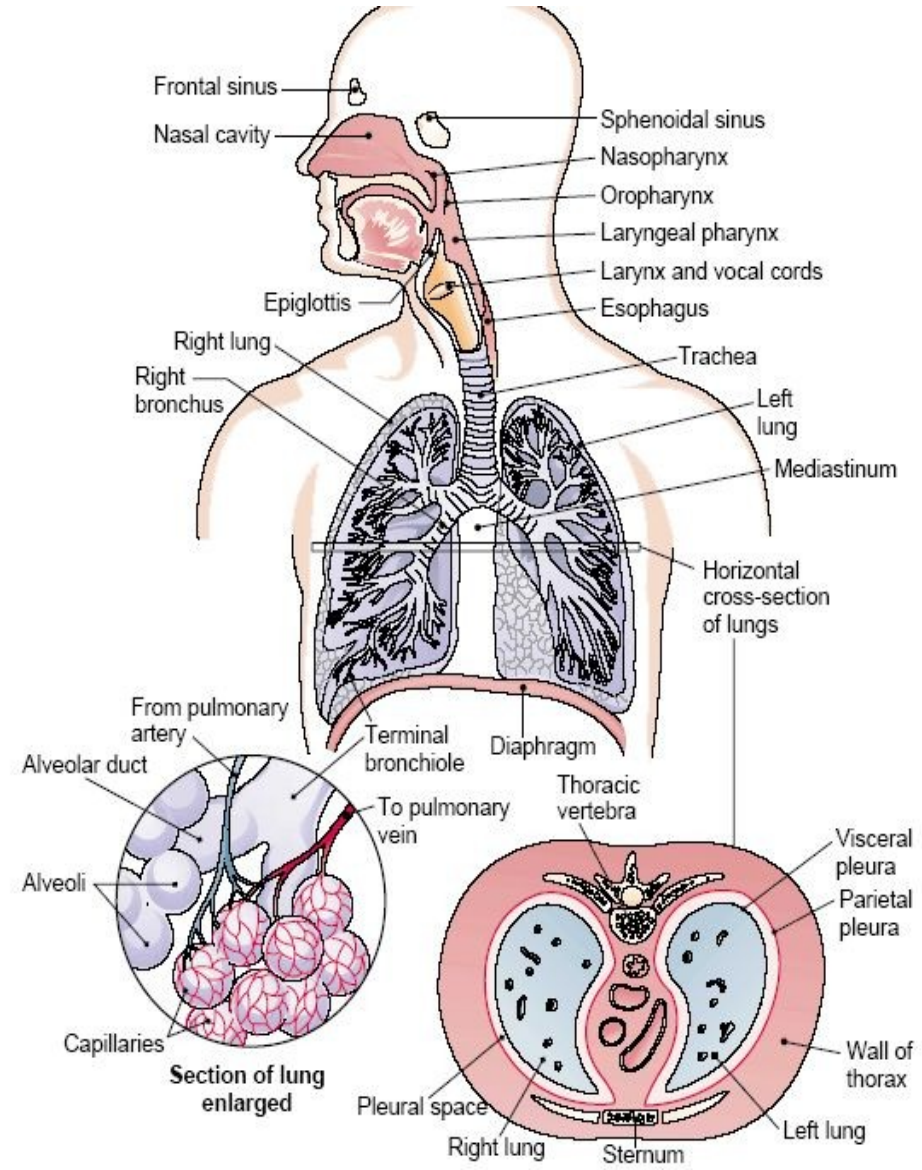

<https://nurseslabs.com/respiratory-system/>

[illegible]

Hrtan, lat. Larynx

<https://youtu.be/b89RSYCaUBo>



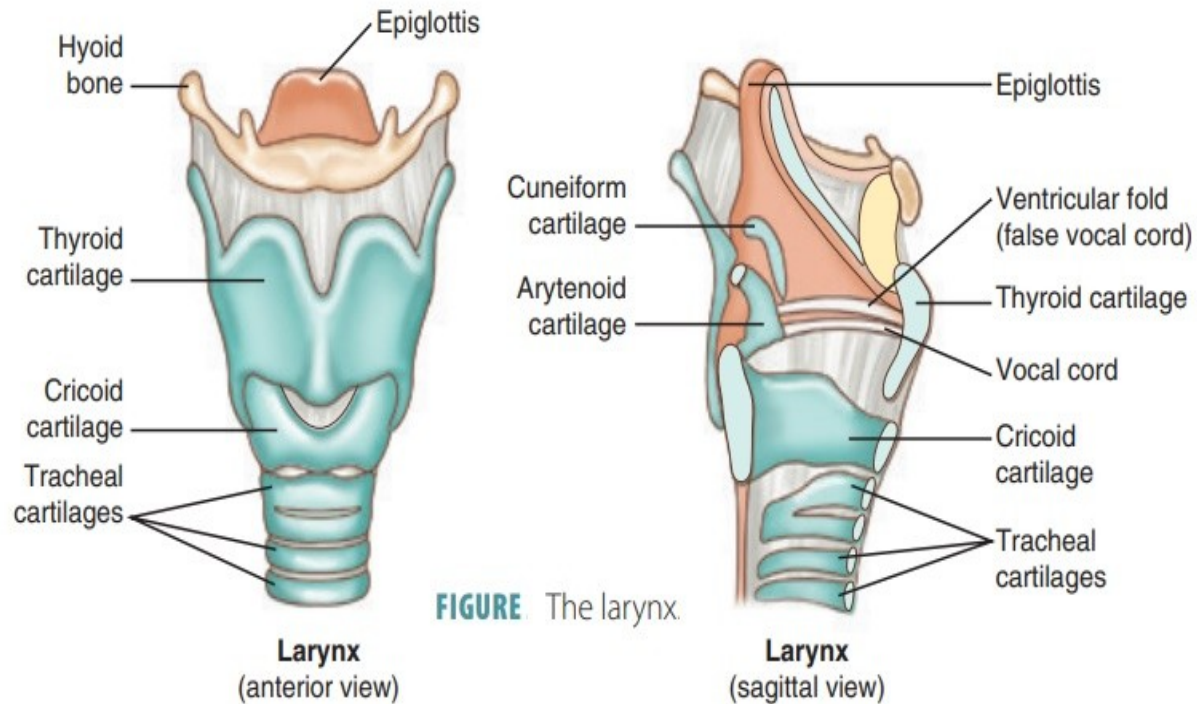

<https://healthjade.com/what-is-the-larynx/>

<https://www.pharmacy180.com/article/larynx-3656/>

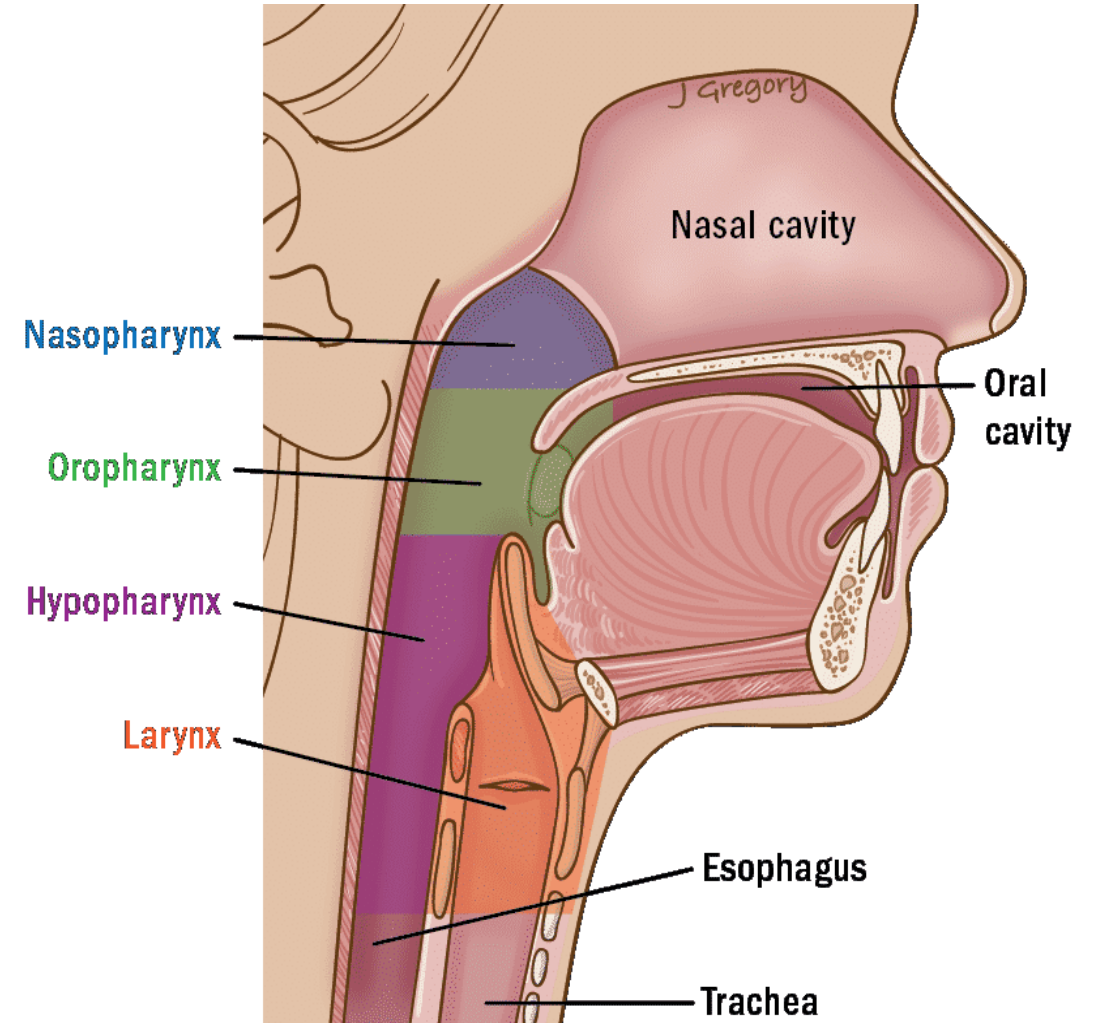

Respirační systém

- <https://www.youtube.com/watch?v=B75kBvjJink>
- Emfysém
- Spirometrie
- <https://youtu.be/hQzNG89pESQ>
- https://www.google.com/search?q=emphysema&tbm=isch&source=lnms&sa=X&ved=2ahUKewiw94Kk79v7AhV1SfEDHTIVAxYQ_AUoAXoECAoQAw&biw=1003&bih=497&dpr=1.5#imgsrc=ex-siDfAWuS7sM&imgdii=hXLB_vm-q3gXSM



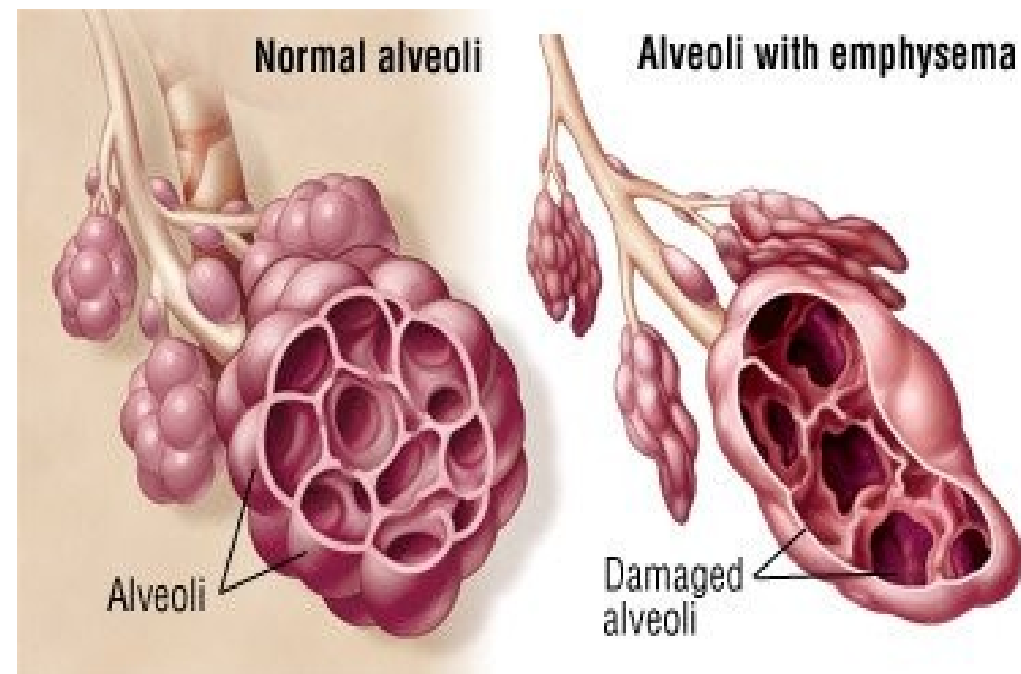

Alveoli Changes in Lung Diseases



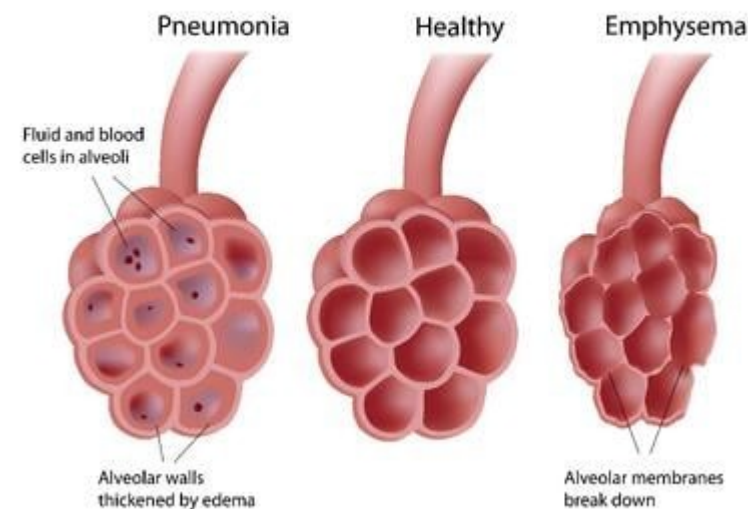

Pneumonie

- <https://lungfoundation.com.au/patients-carers/living-with-a-lung-disease/other-lung-conditions/pneumonia/>
- <https://youtu.be/3hTsve9jjsQ>

Spirometrie



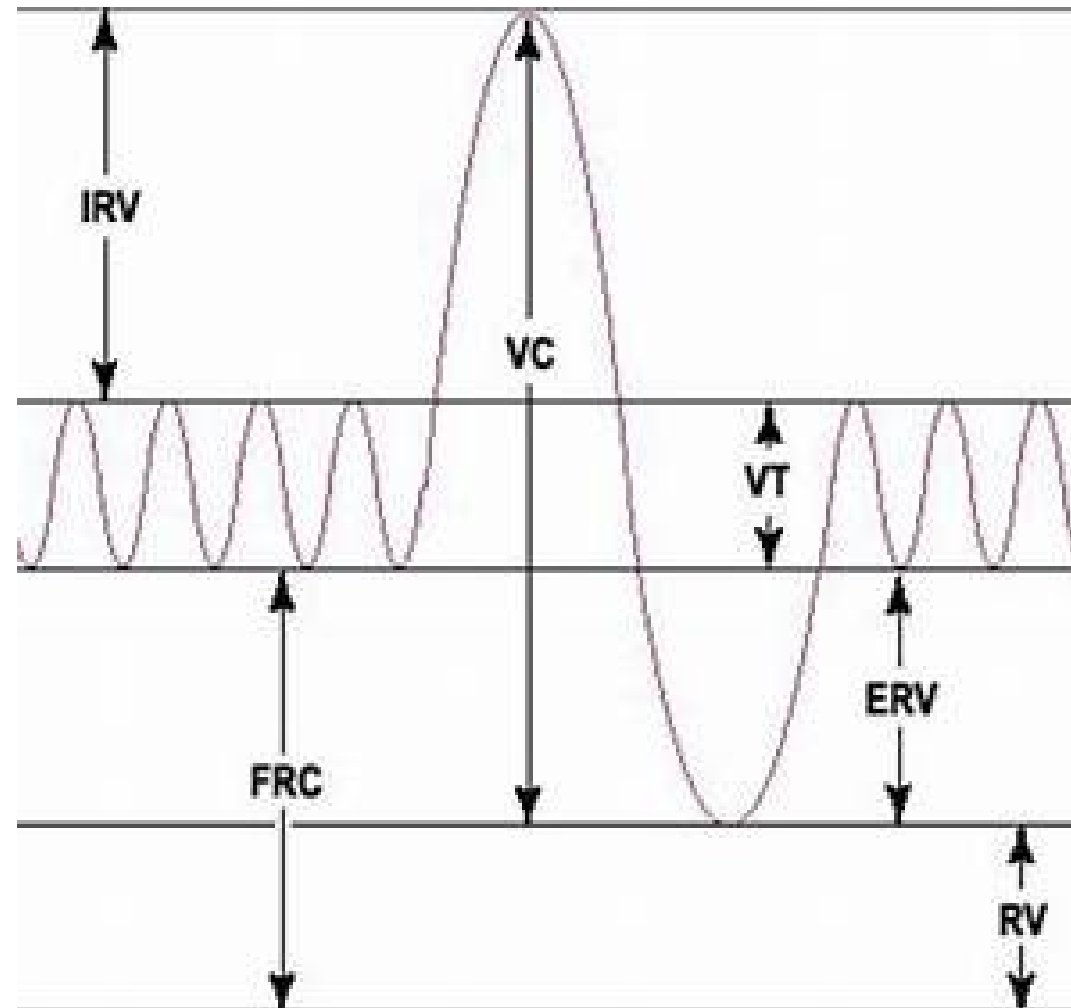

Bránice, *lat. diaphragma*



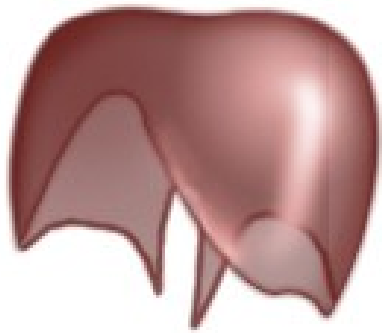

The diaphragm
is shaped
like a parachute



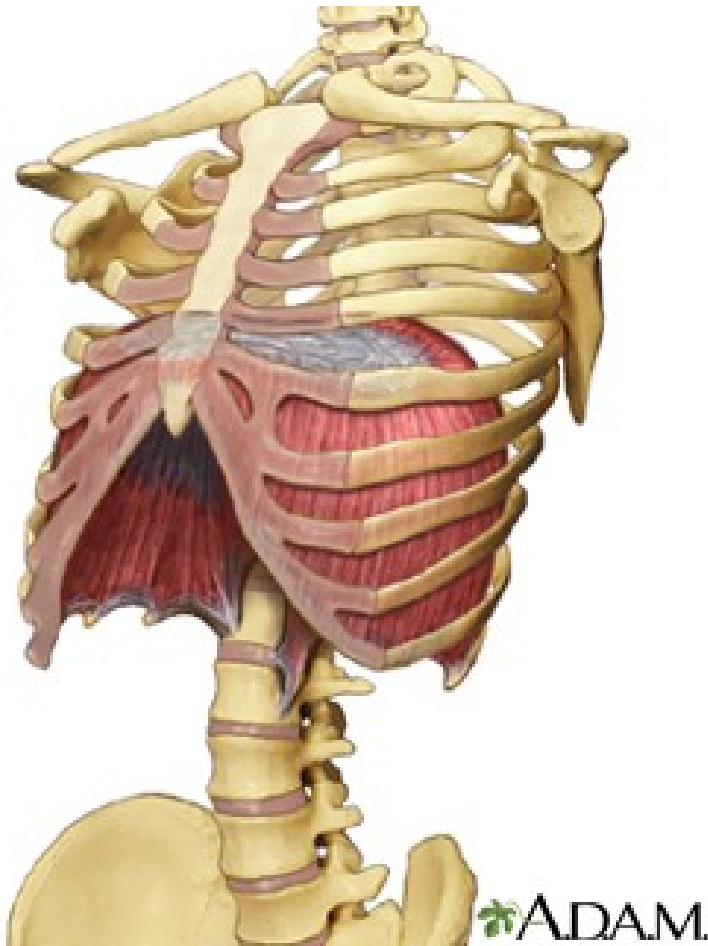

ADAM.



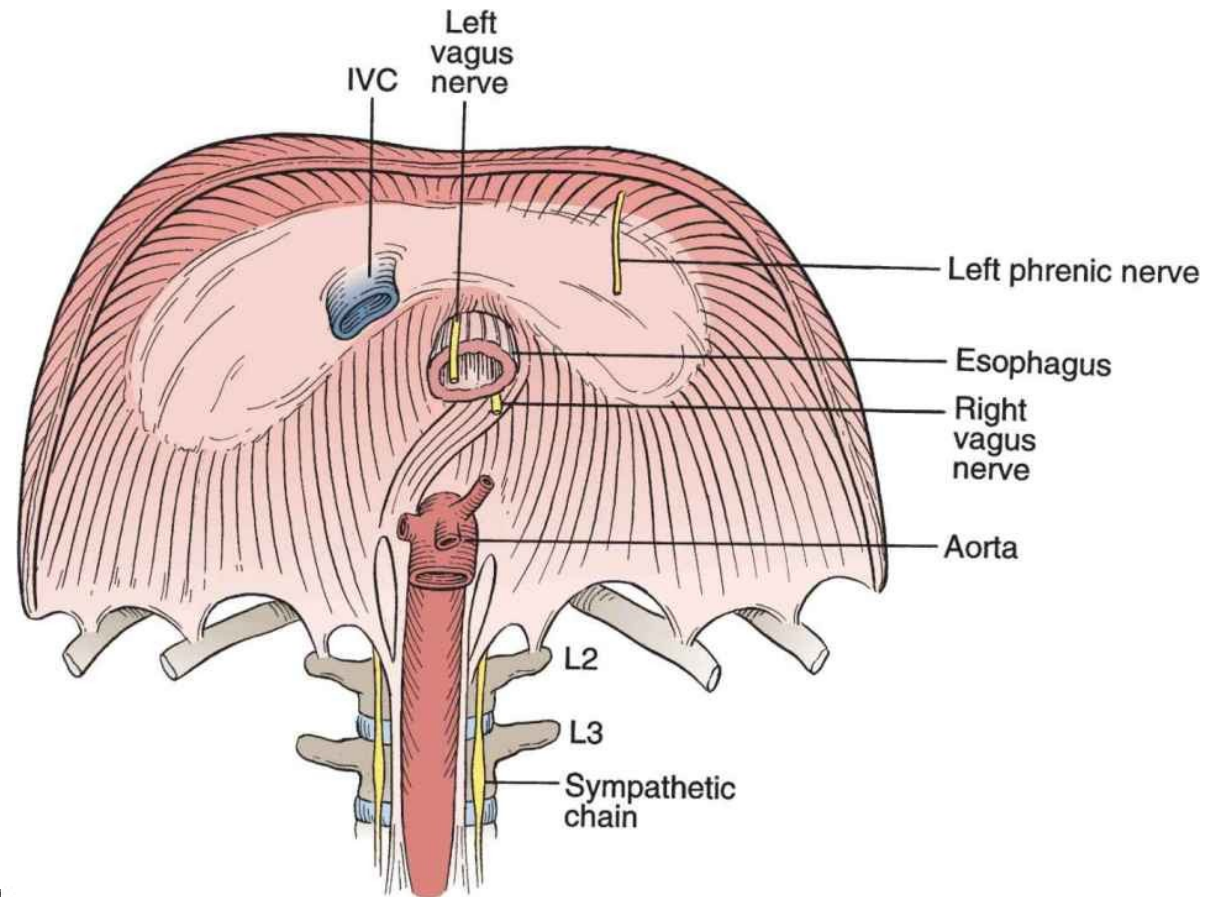

THE DIAPHRAGM FUNCTIONS IN BREATHING



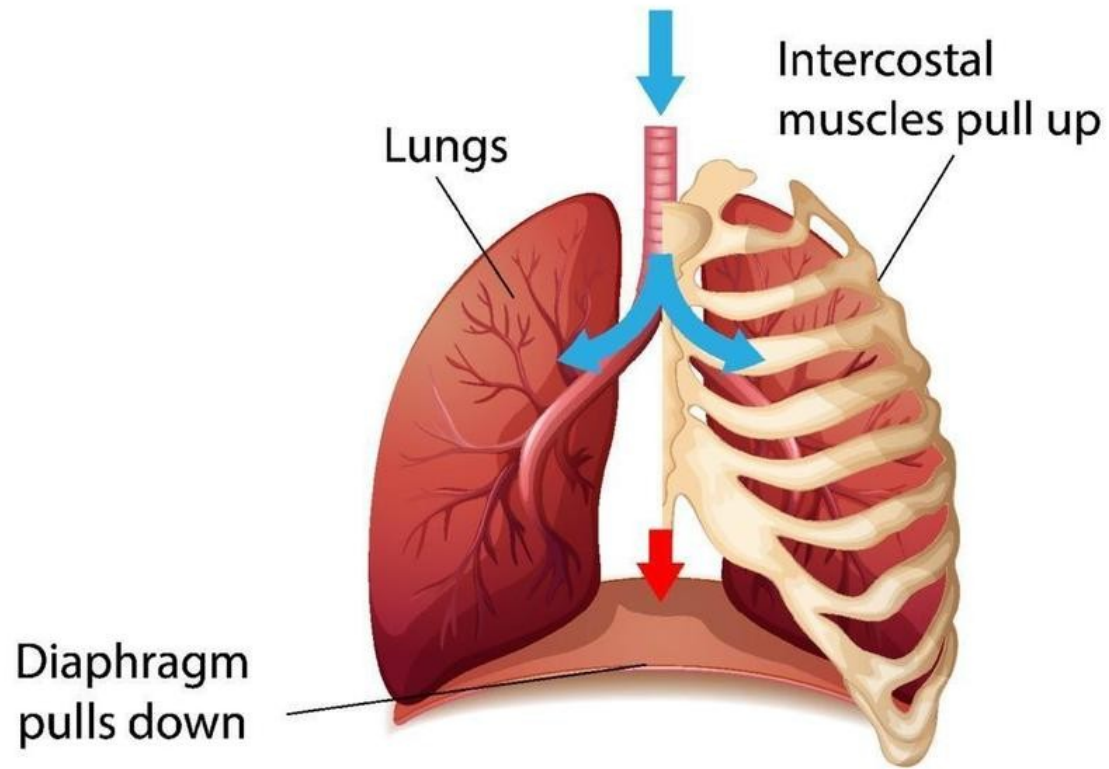

Inhalation



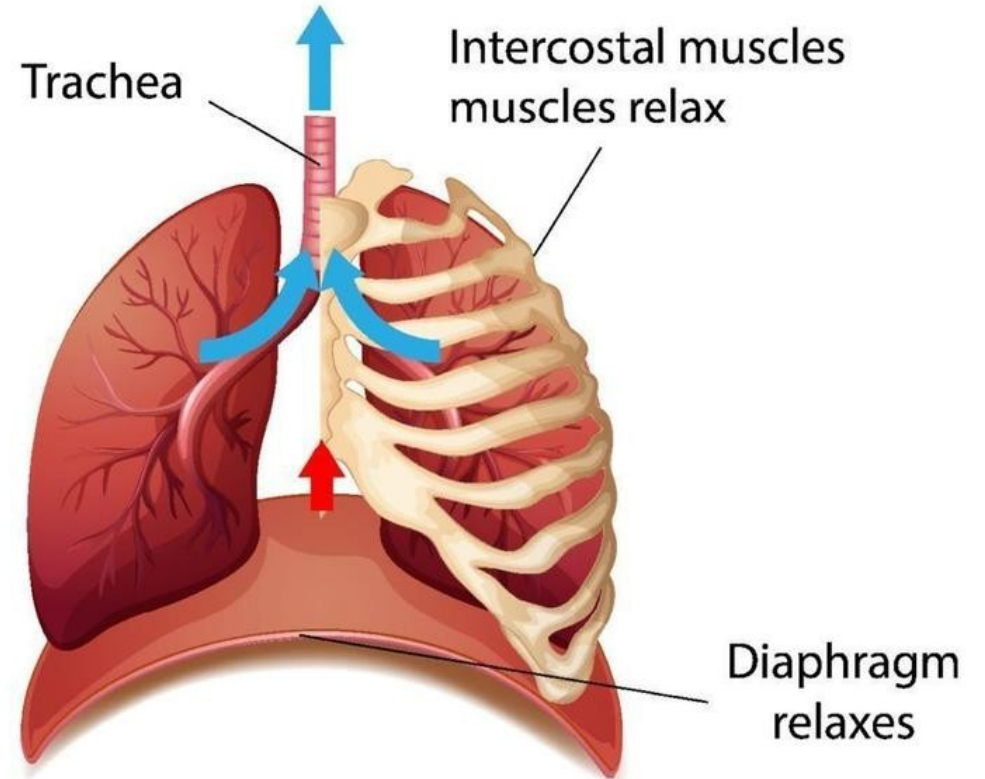

Exhalation

Srdce, oběh

- <https://www.youtube.com/watch?v=GMBSU-2GK3E>
- <https://www.youtube.com/watch?v=46u2ON6d4mg>
- <https://www.youtube.com/watch?v=CWFyxn0qDEU>
- https://youtu.be/_qmNCJxpsr0

Koronární artérie

<https://www.youtube.com/watch?v=ggi4OWNkBbw>

IM

<https://www.youtube.com/watch?v=QllguanpKic>



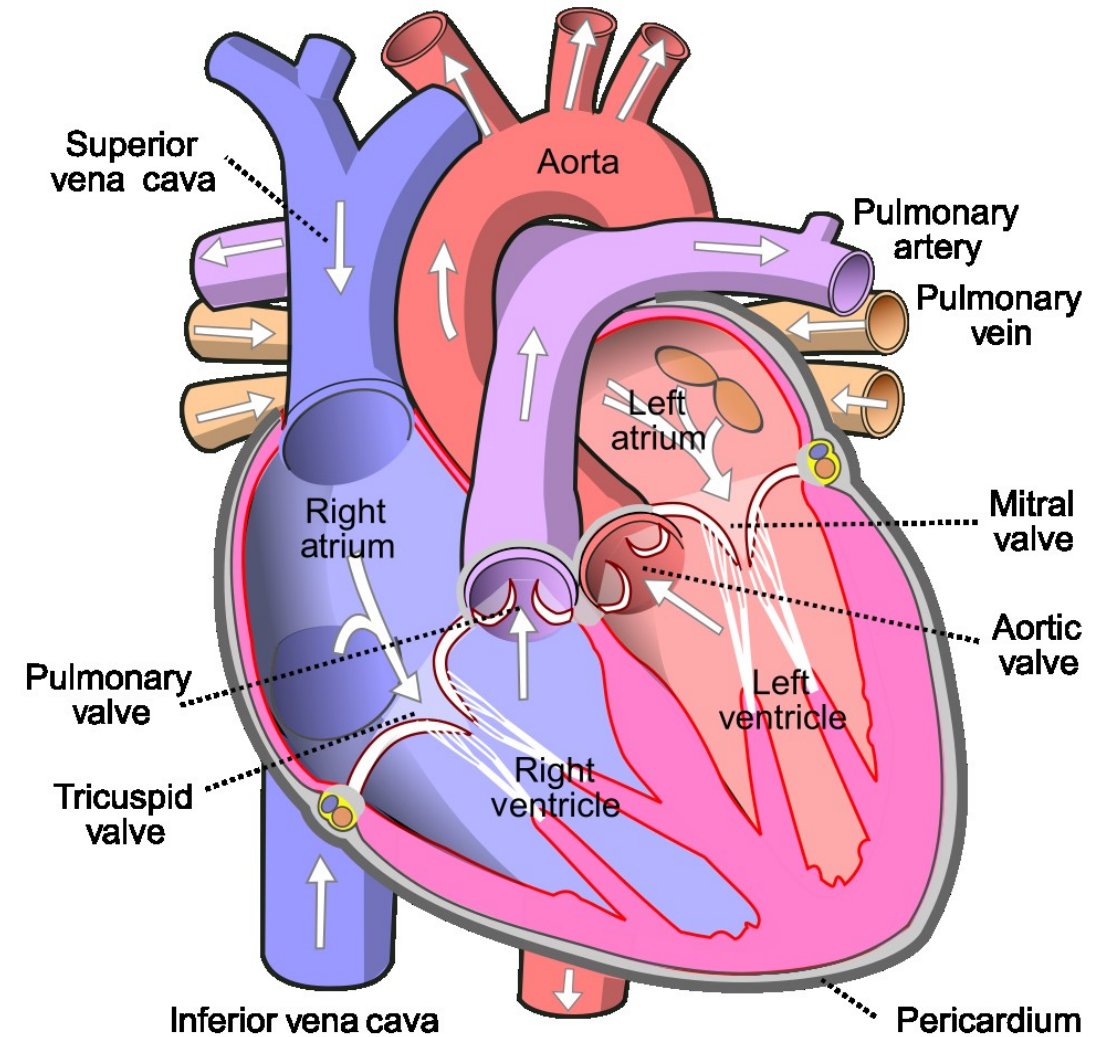

Krevní oběh

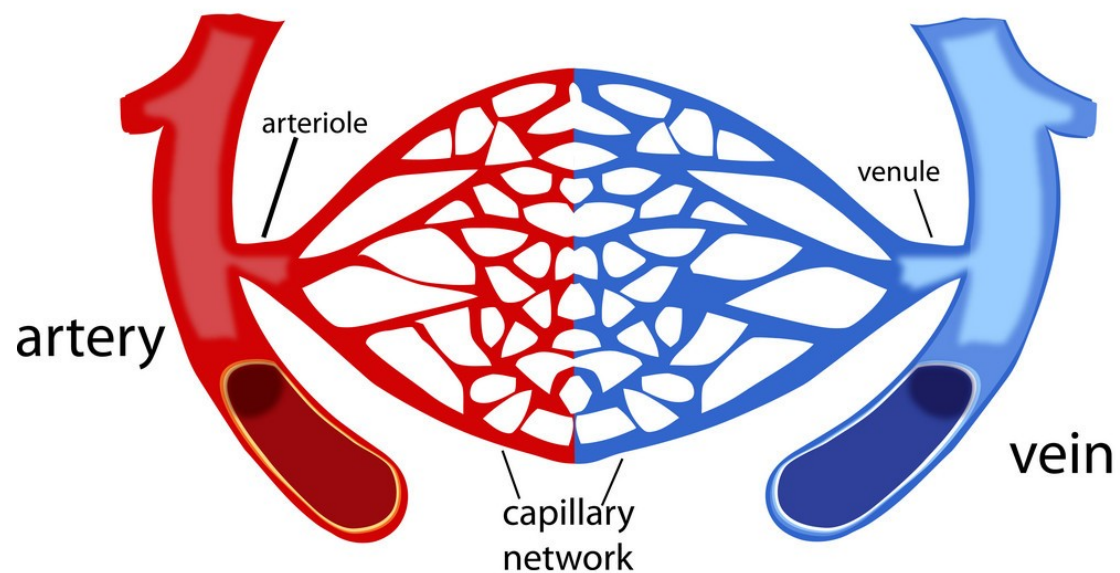

VectorStock®

VectorStock.com/26868493

https://www.google.com/search?q=red+blood+cells+in+capilar+system&tbm=isch&ved=2ahUKEwi00tGT9cz7AhXUxwiHHZjuDLsQ2-cCegQIABAA&oeq=red+blood+cells+in+capilar+system&gs_lcp=CgNpbWcQAzoECAAQHIDzGFjVRGDWSWgAcAB4AIABnAGIAdUOkGEEMTUuNZgBAKABAaoBC2d3cy13aXotaW1nwAEB&sclient=img&ei=z5WCY_SuOtSPi-gPmN2z2As&bih=609&biw=1280&rlz=1C1CHBF_enCZ924CZ924#imgsrc=WX2cmWZbd_rVRM&imgdii=jlgVhH3P1WEwoM

- <https://www.google.com/search?q=kardiovscular+system&tbm=isch&ved=2ahUKEwij6b-J88z7AhWMMyAIHHRToArEQ2-cCegQIABAA&oeq=kardio>



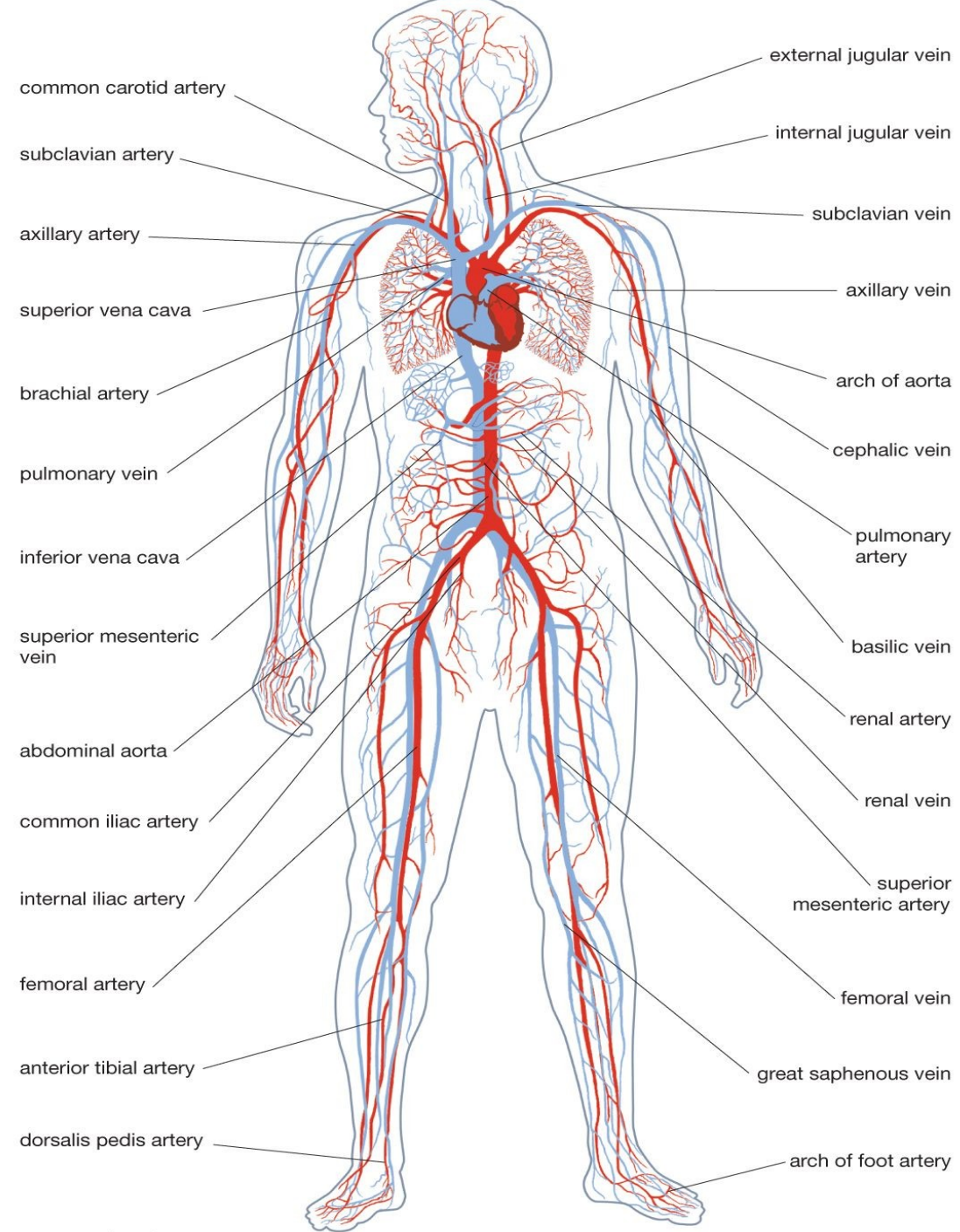

Oblouk aorty



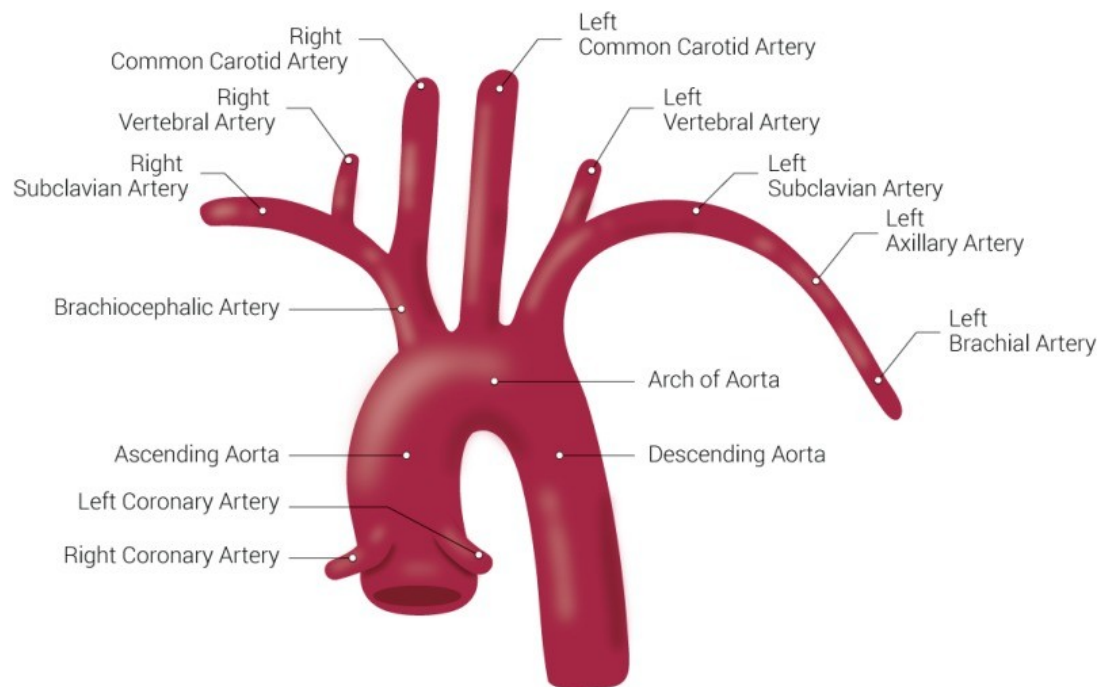

Odstupy aa. carotis



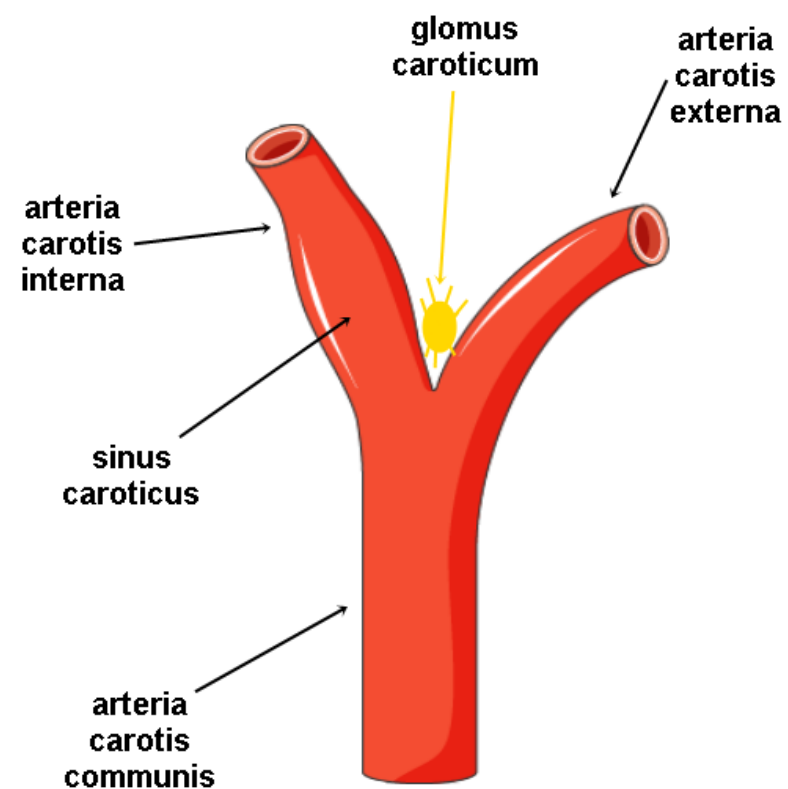

Wilisův okruž



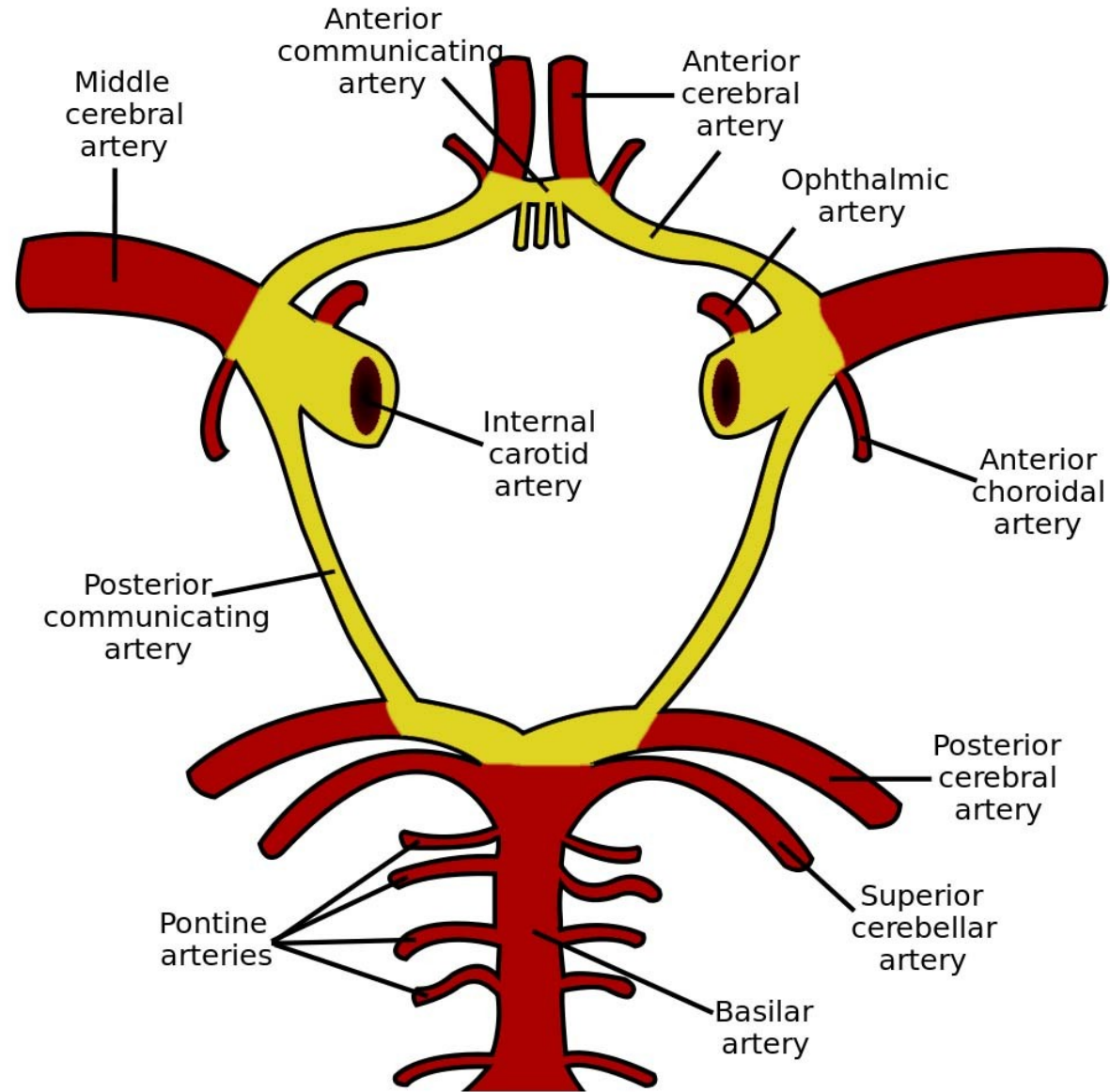

Odstupy břišní aor



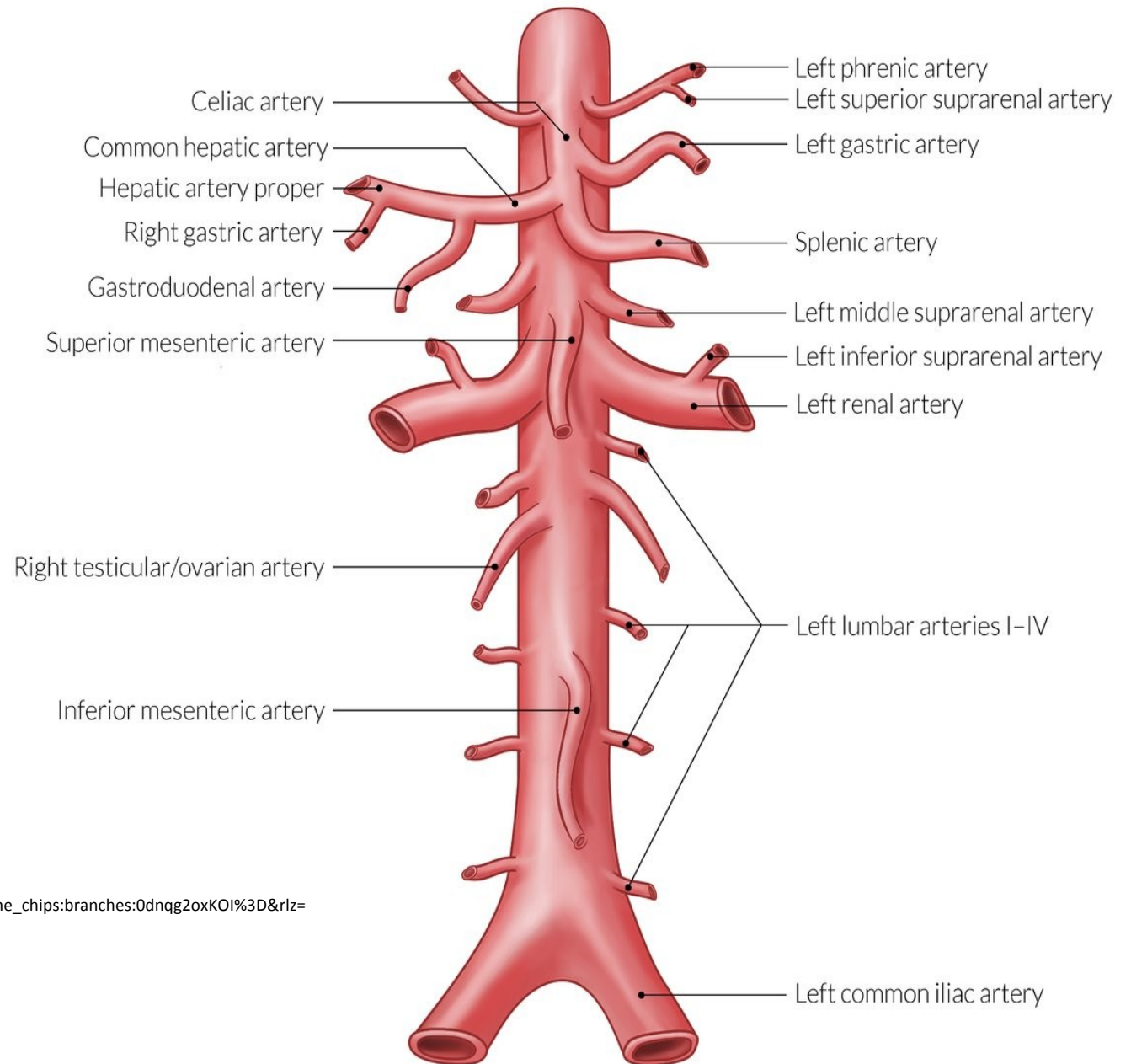

https://www.google.com/search?q=abdomen+aorta&tbm=isch&hl=cs&chips=q:abdomen+aorta,online_chips:branches:0dnqg2oxKOI%3D&rlz=1C1CHBF_enCZ924CZ924&sa=X&ved=2ahUKEwjGpL_R98z7AhWTxwIHHb-2D34Q4lYoAXoECAEQJA&biw=617&bih=243#imgrc=5Q991GRSN4nKAM

Převodní systém srdeční

- <https://www.youtube.com/watch?v=RYZ4daFwMa8>



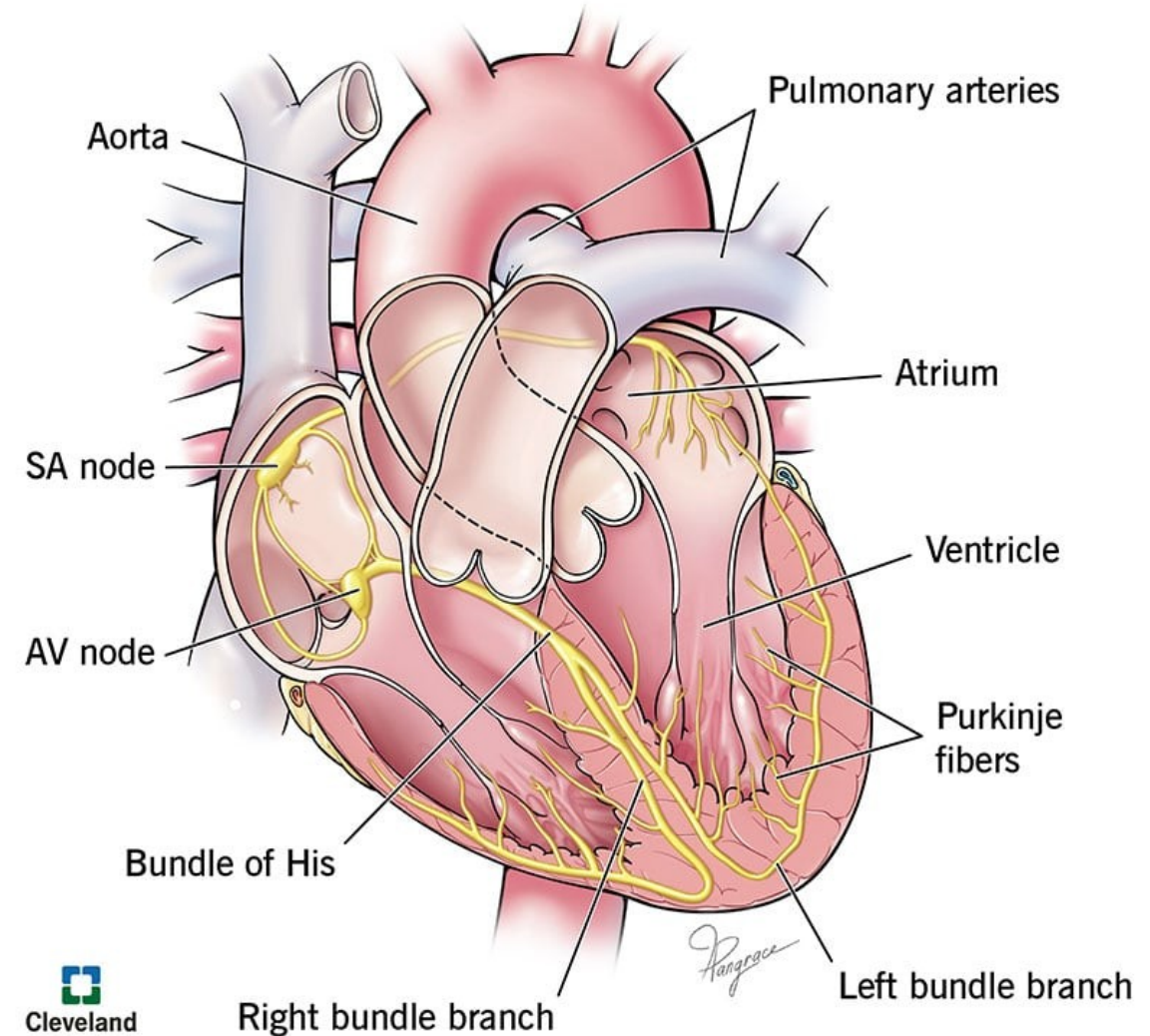

Infarkt

- <https://www.youtube.com/watch?v=QllguanpKic>
- Angioplastika
- <https://www.youtube.com/watch?v=p3z9FLYijrQ>



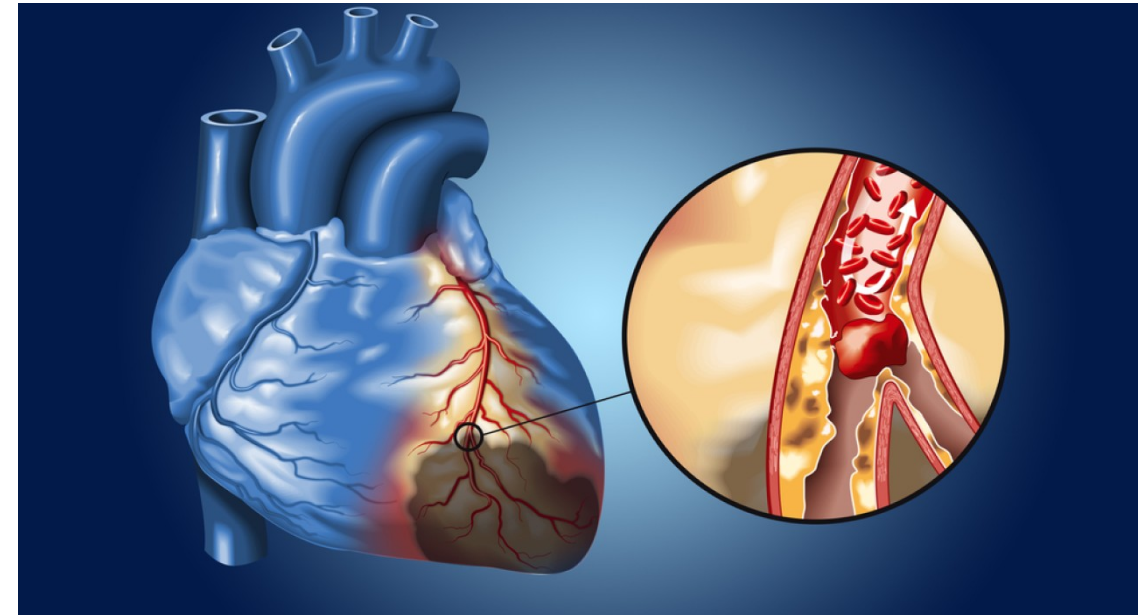

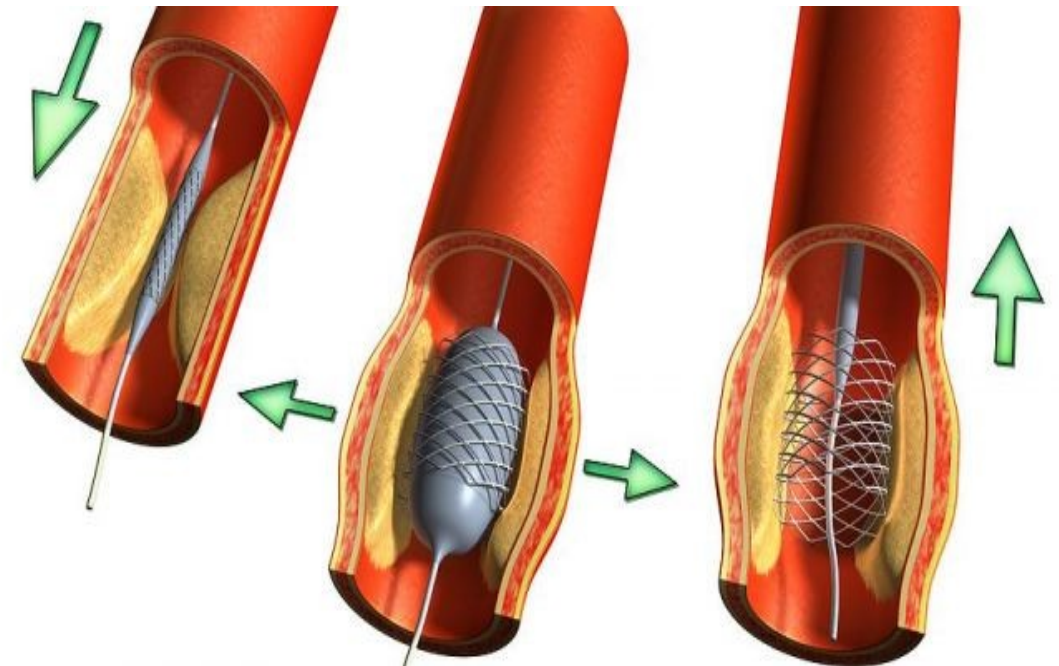

Srážení krve

- <https://www.youtube.com/watch?v=DKFSH5MMPLM>

CENTRAL ILLUSTRATION: Potential Fate of a Growing Aterial Thrombus, Depending on Thrombus Stability



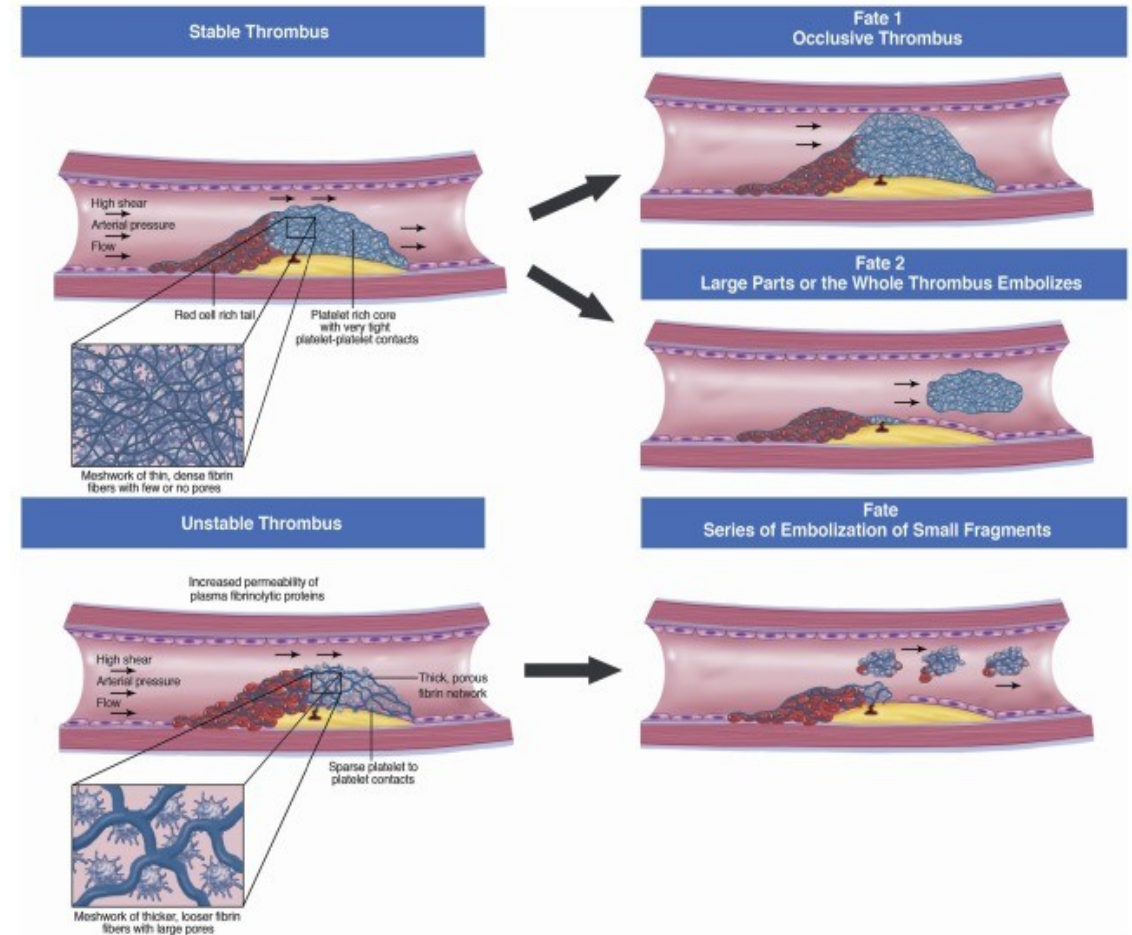

Gorog, D.A. et al. J Am Coll Cardiol. 2017;70(16):2036-47.

Trávicí systém

- <https://www.youtube.com/watch?v=X3TAR0otFfM>



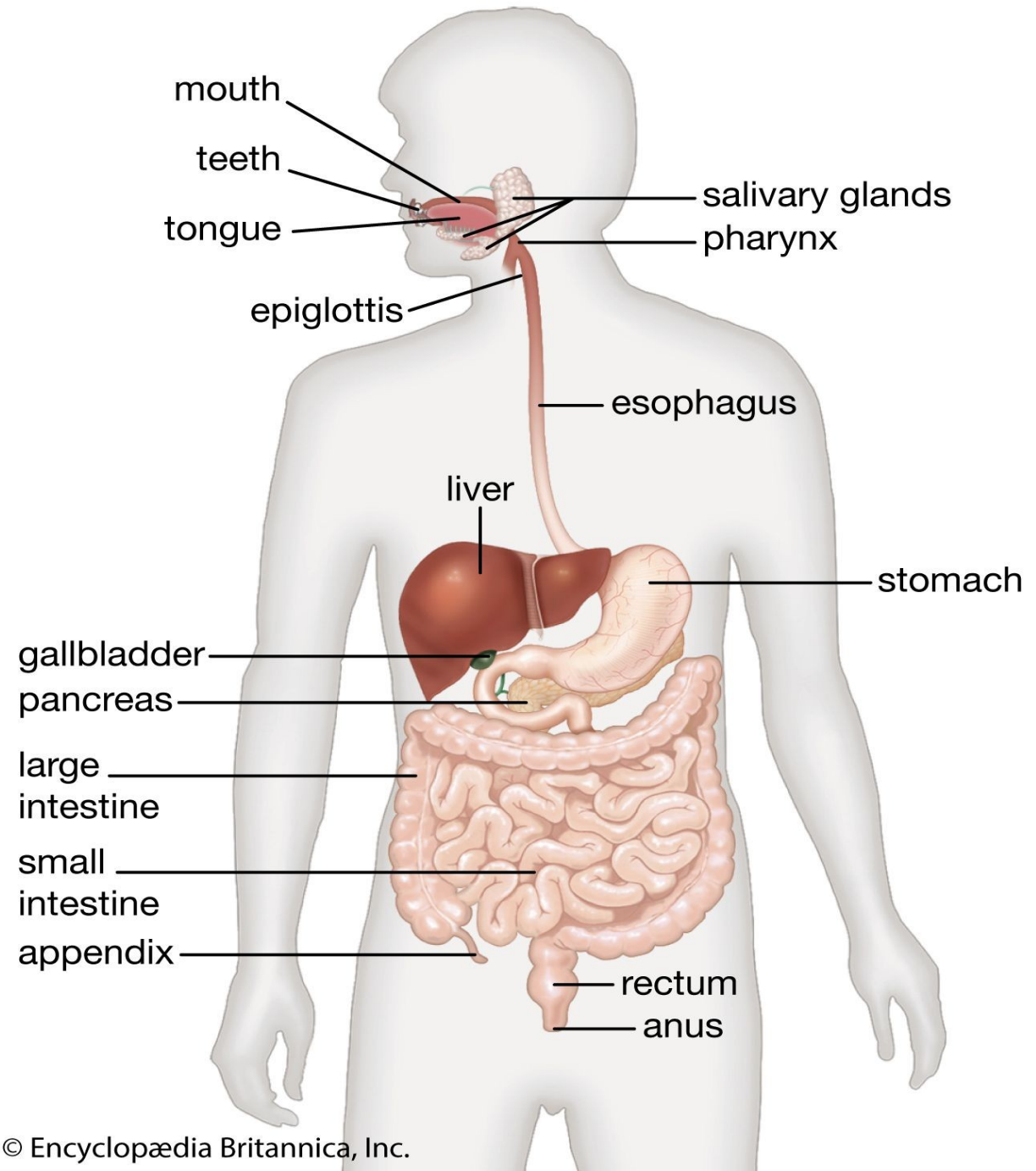

Slinné žlázy



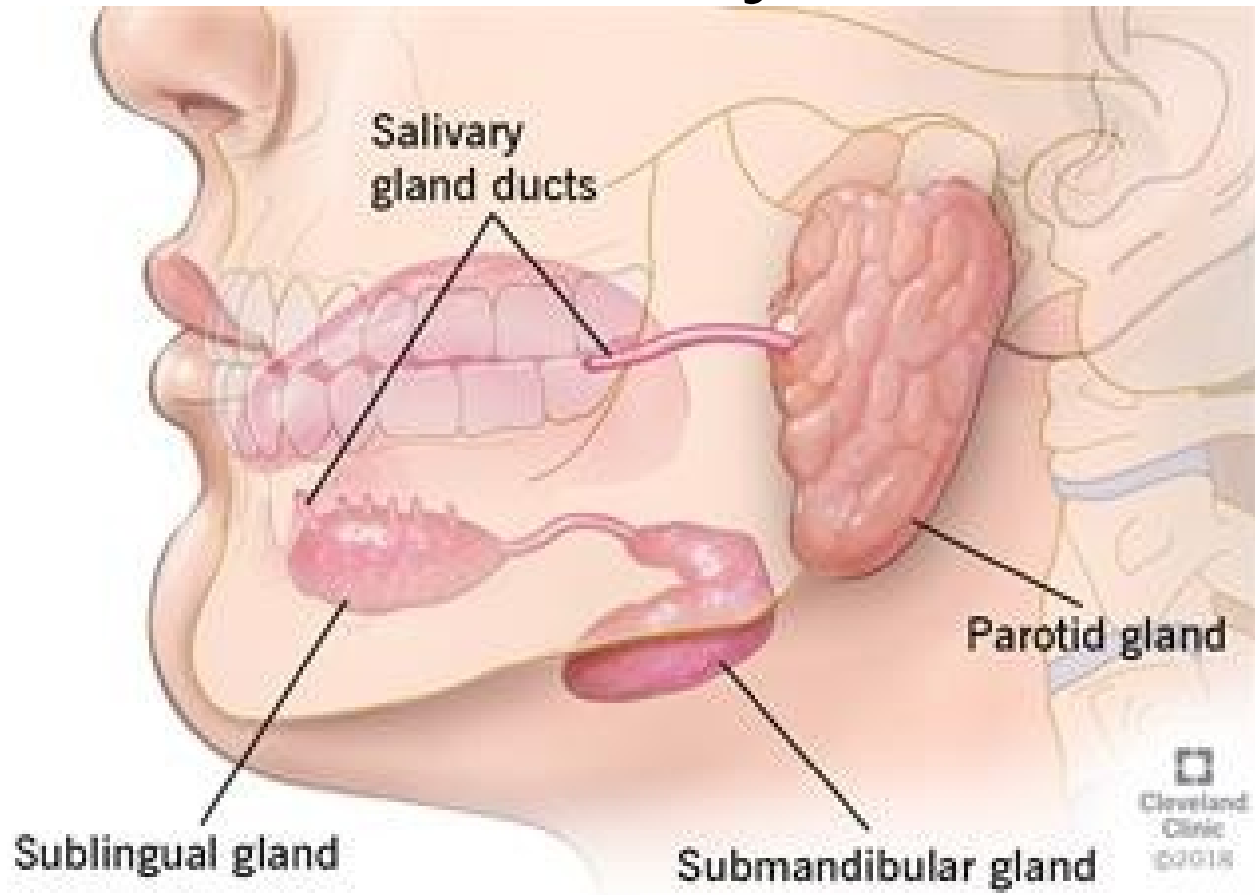

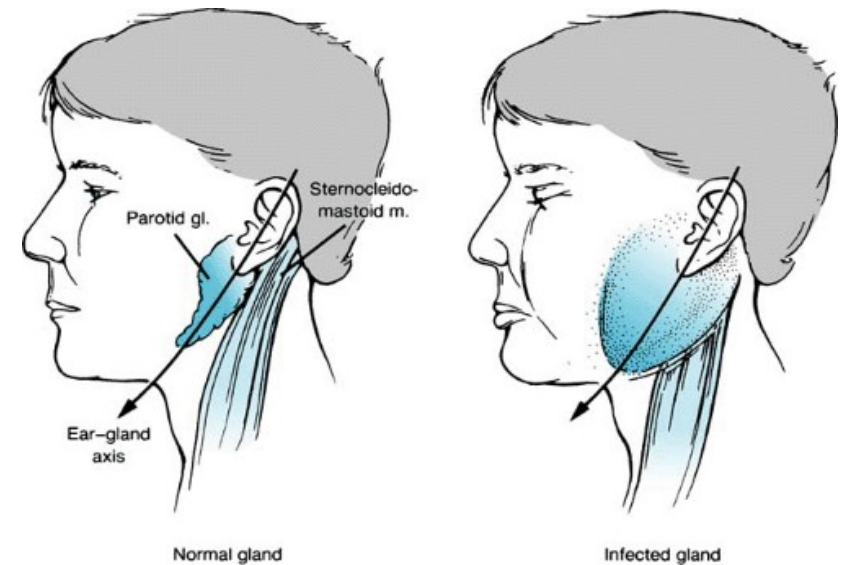

Zuby, denty

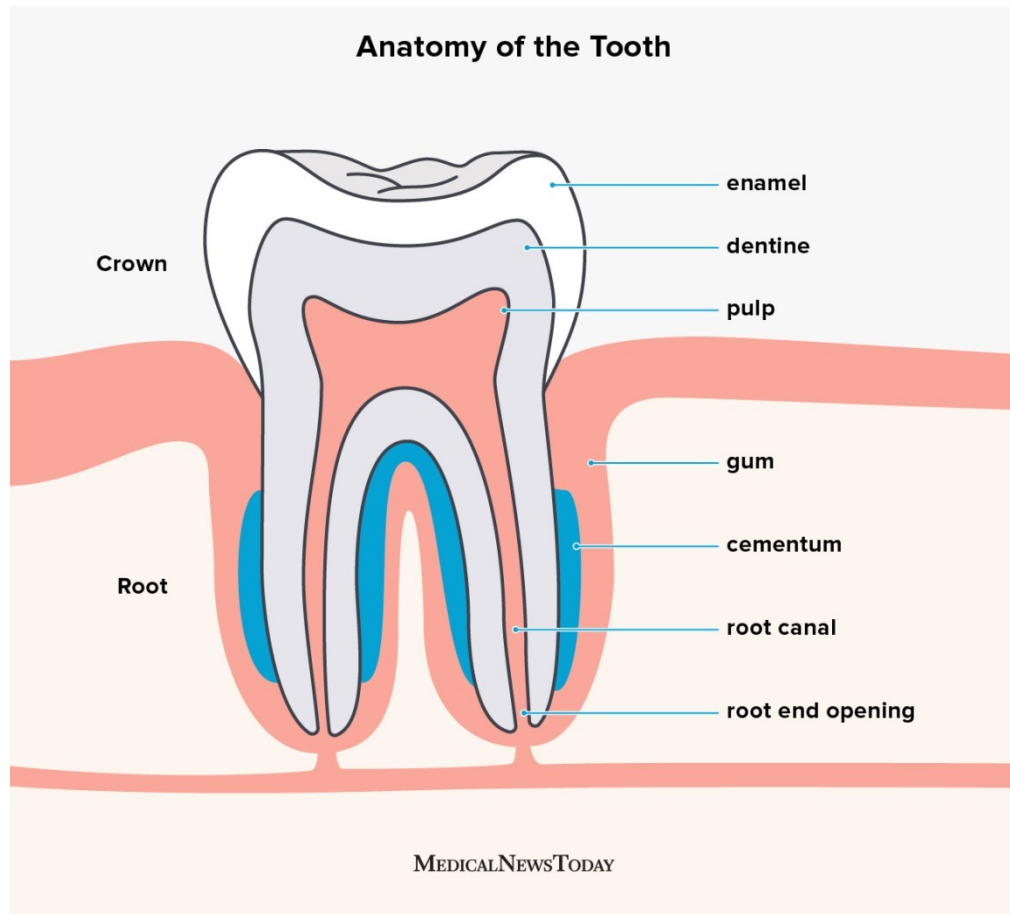

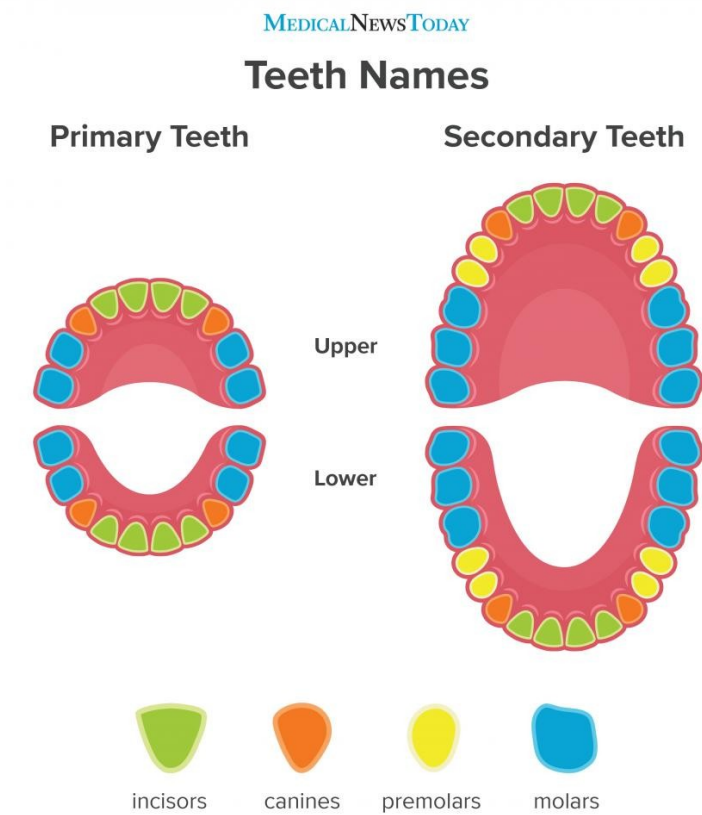

Žaludek

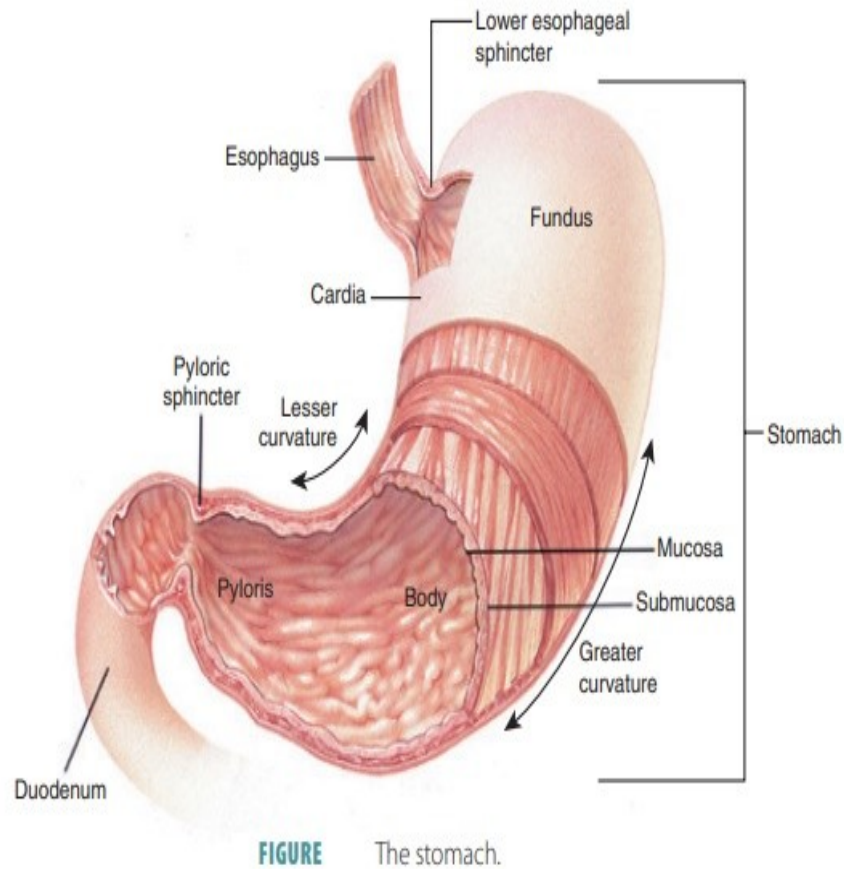

- Funkce:
- Mechanická
- Chemická
 - HCl
 - Pepsin
 - Vnitřní faktor
- Mucin
- <https://youtu.be/ZuJzYYIS9c4>

Játra



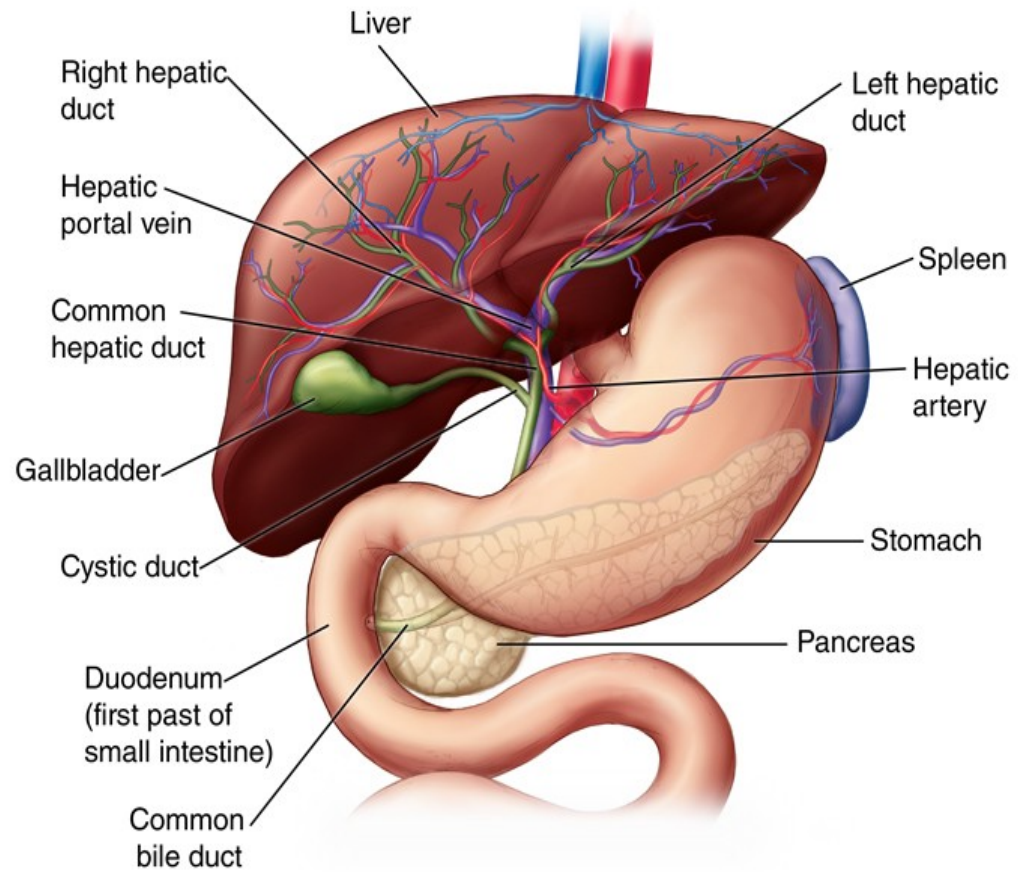

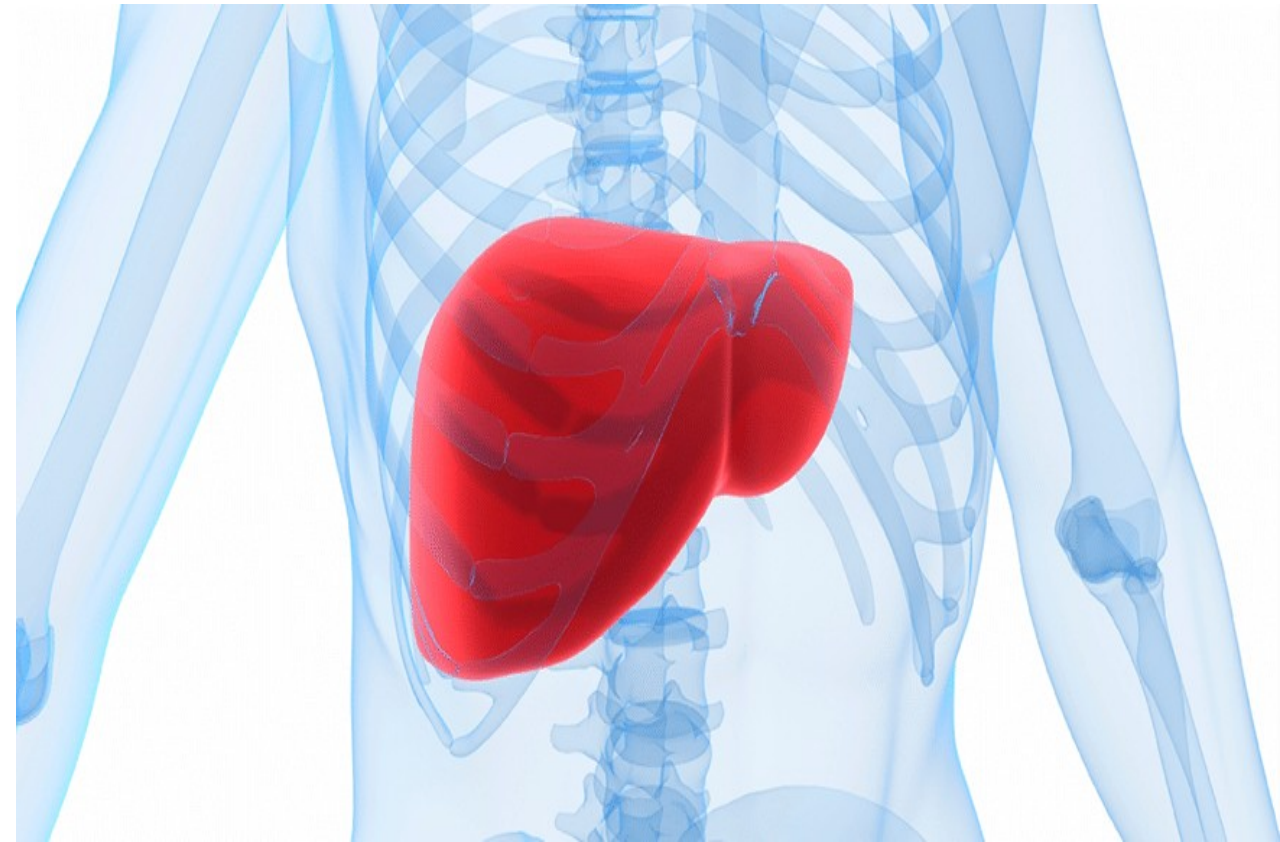

anterior view

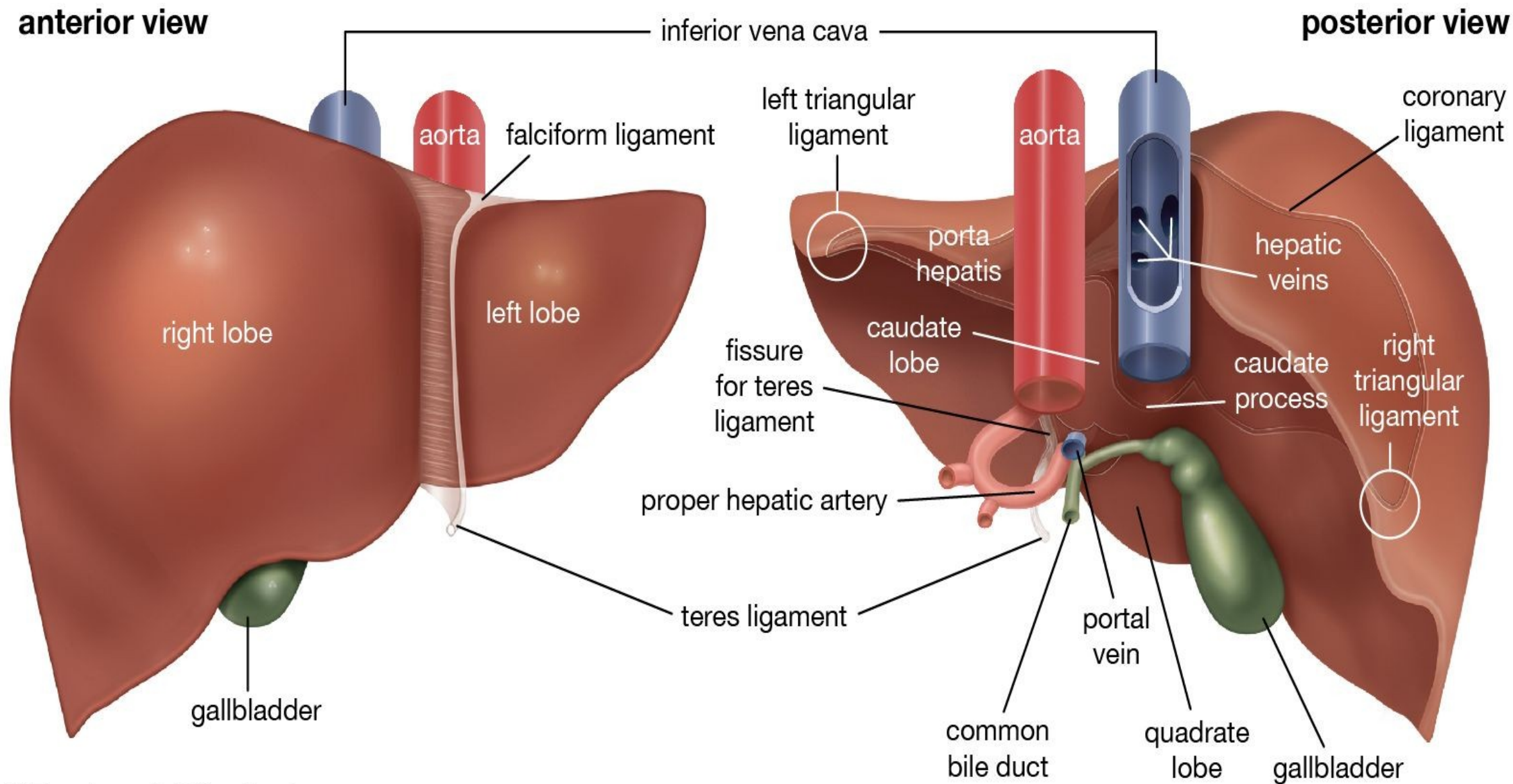

posterior view



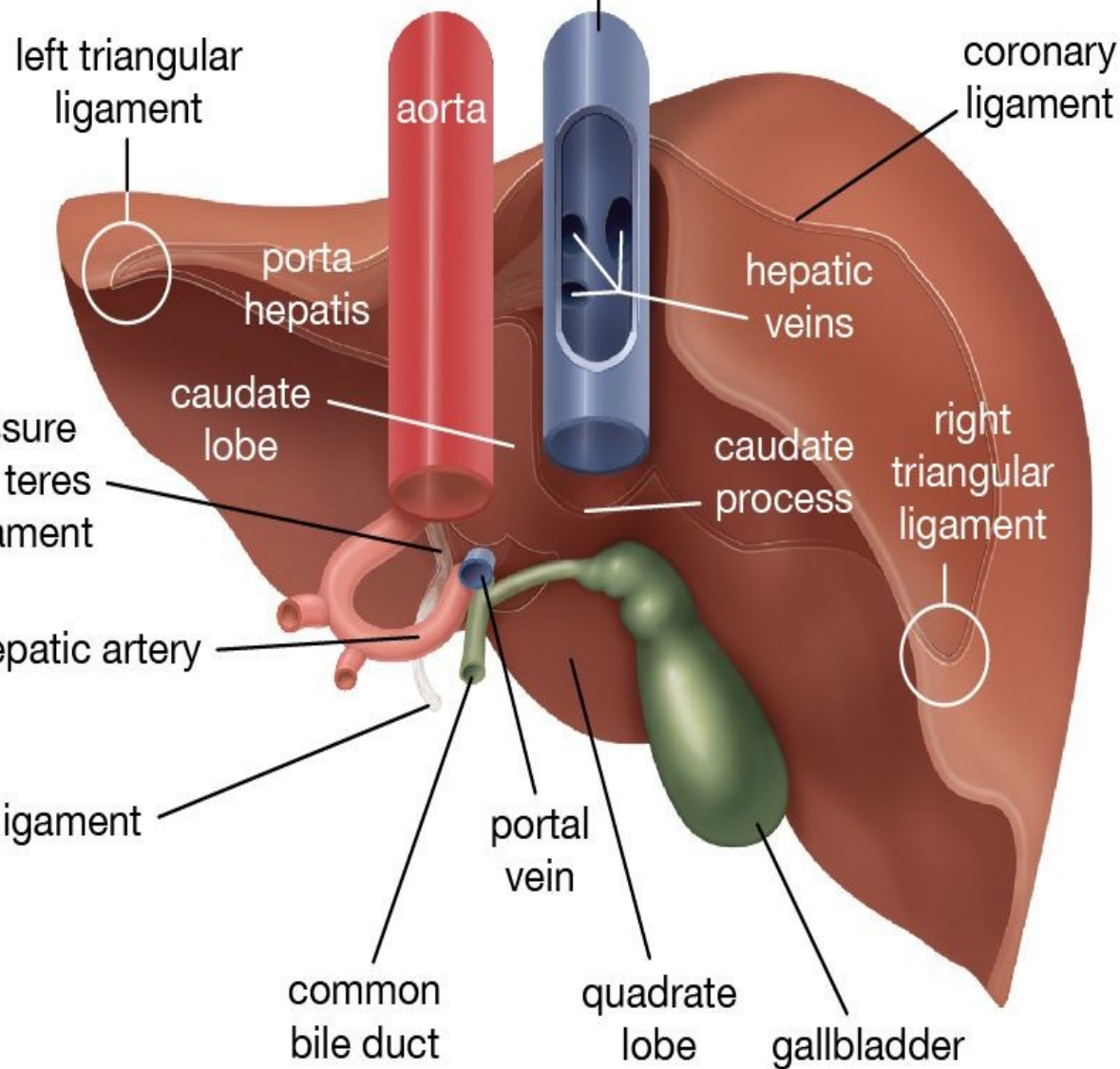

Portální oběh





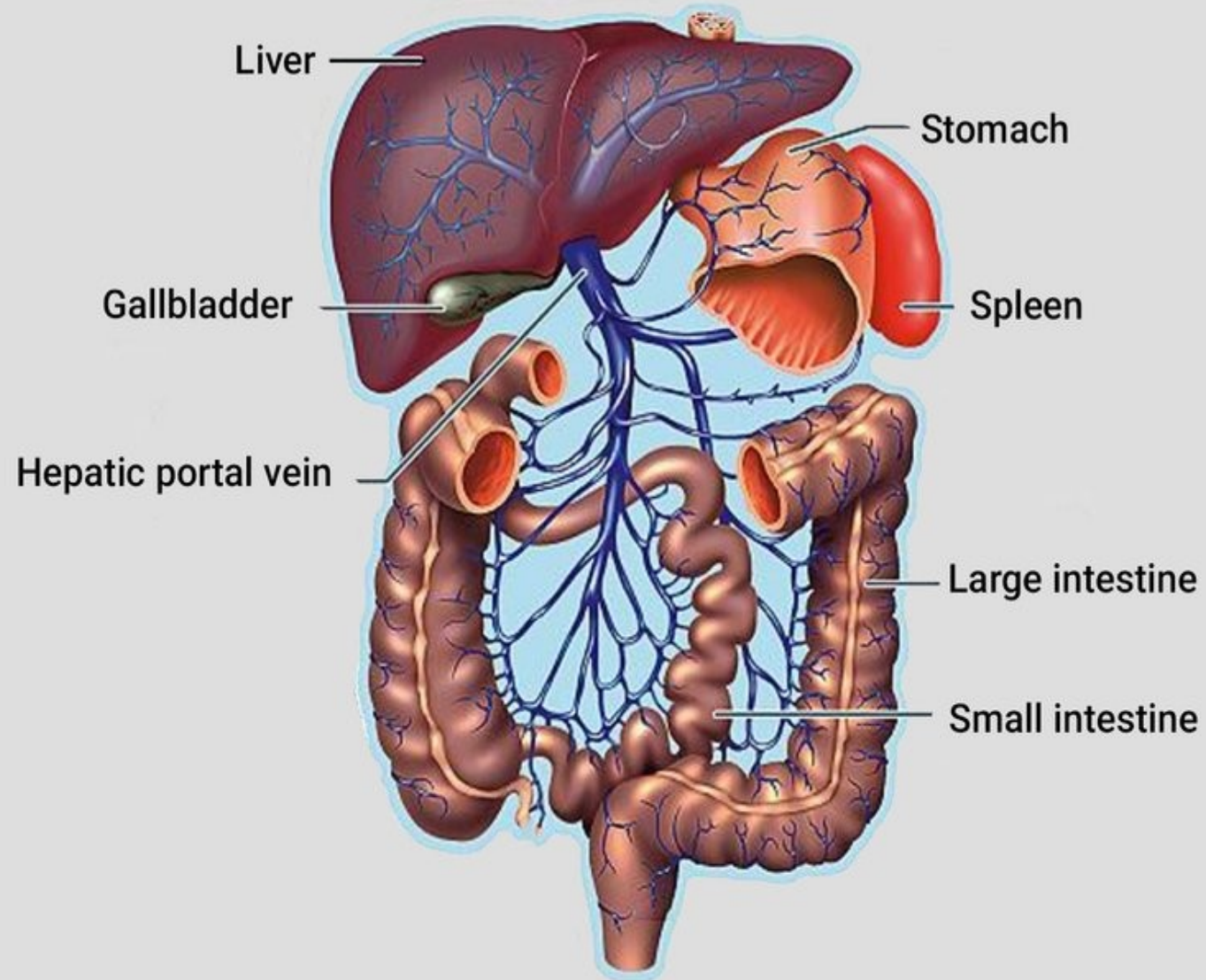

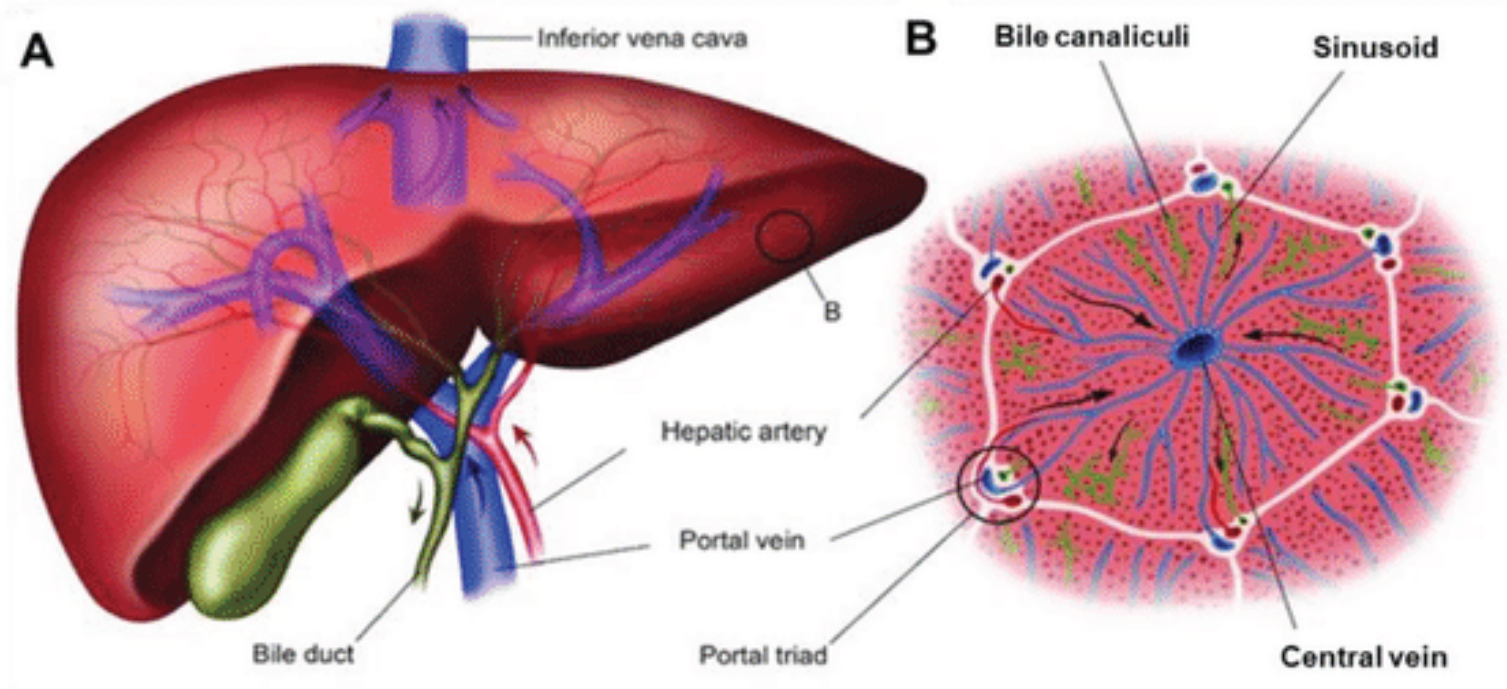

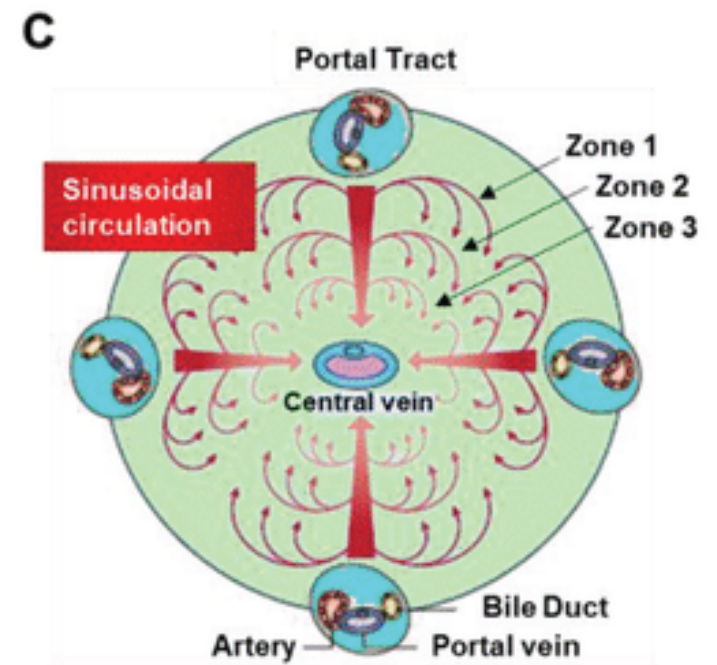

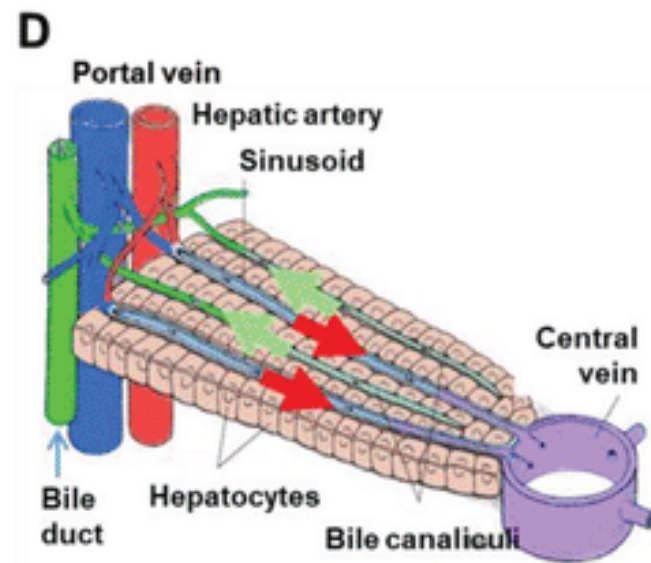

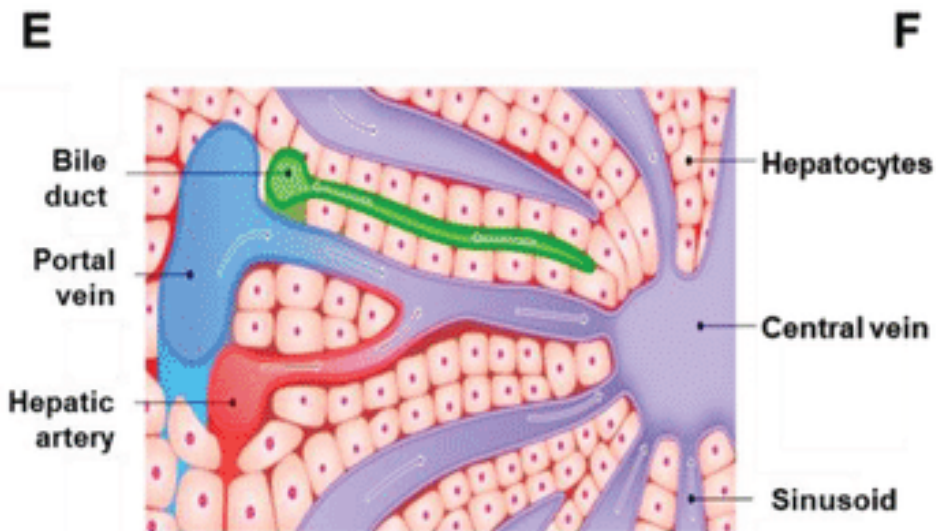

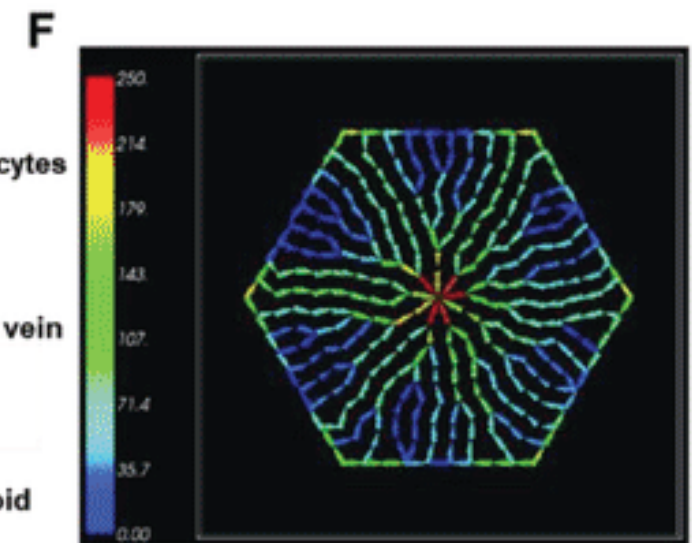

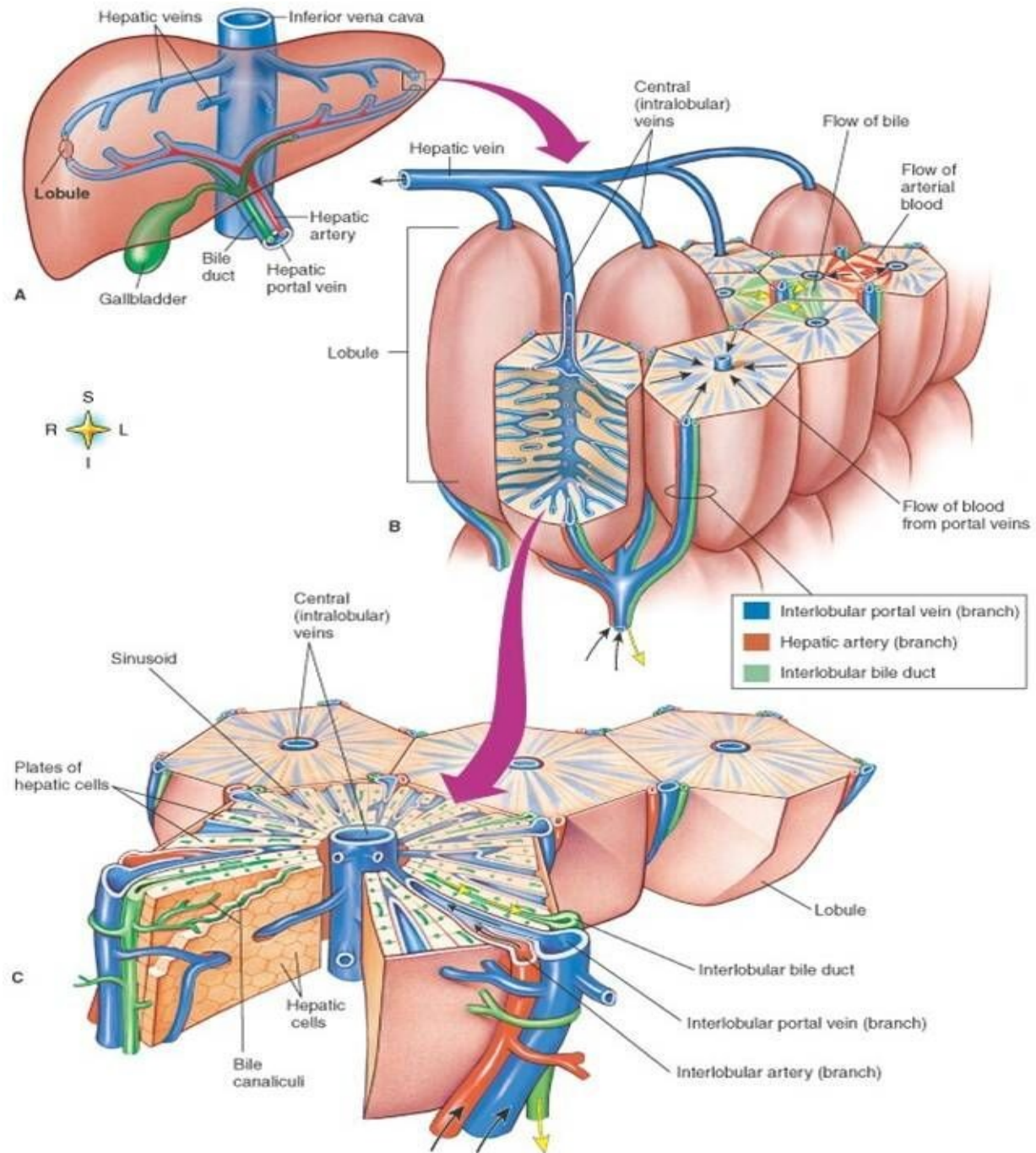

Funkce jater

- <https://youtu.be/Qxnq3gj8Pa4>

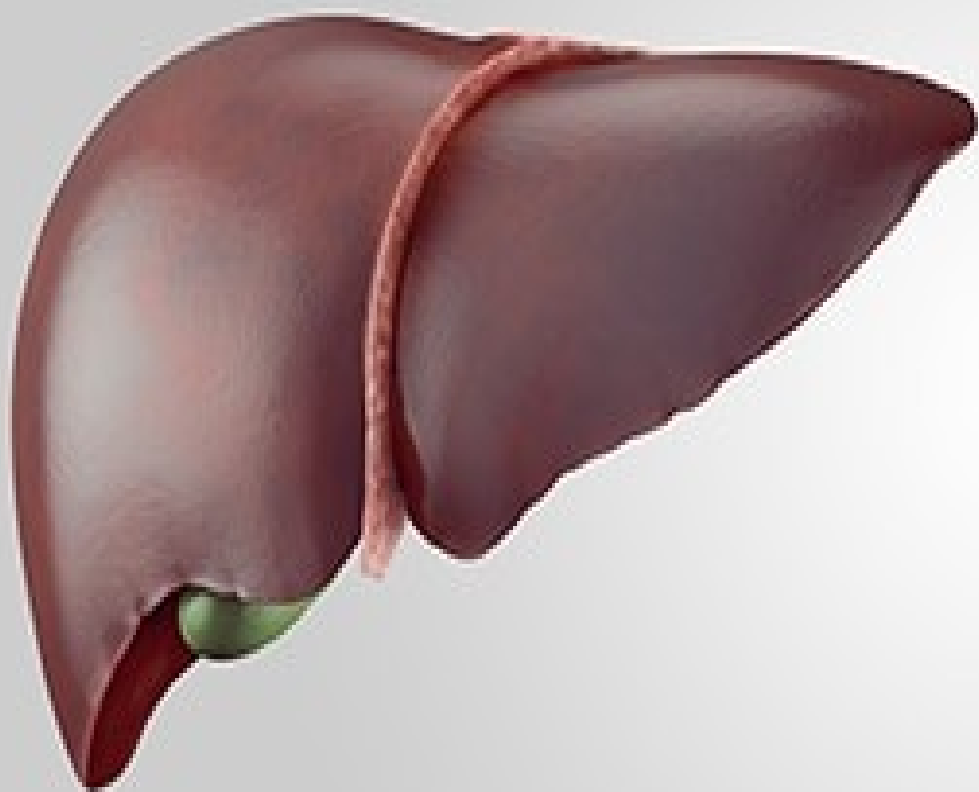

healthy liver

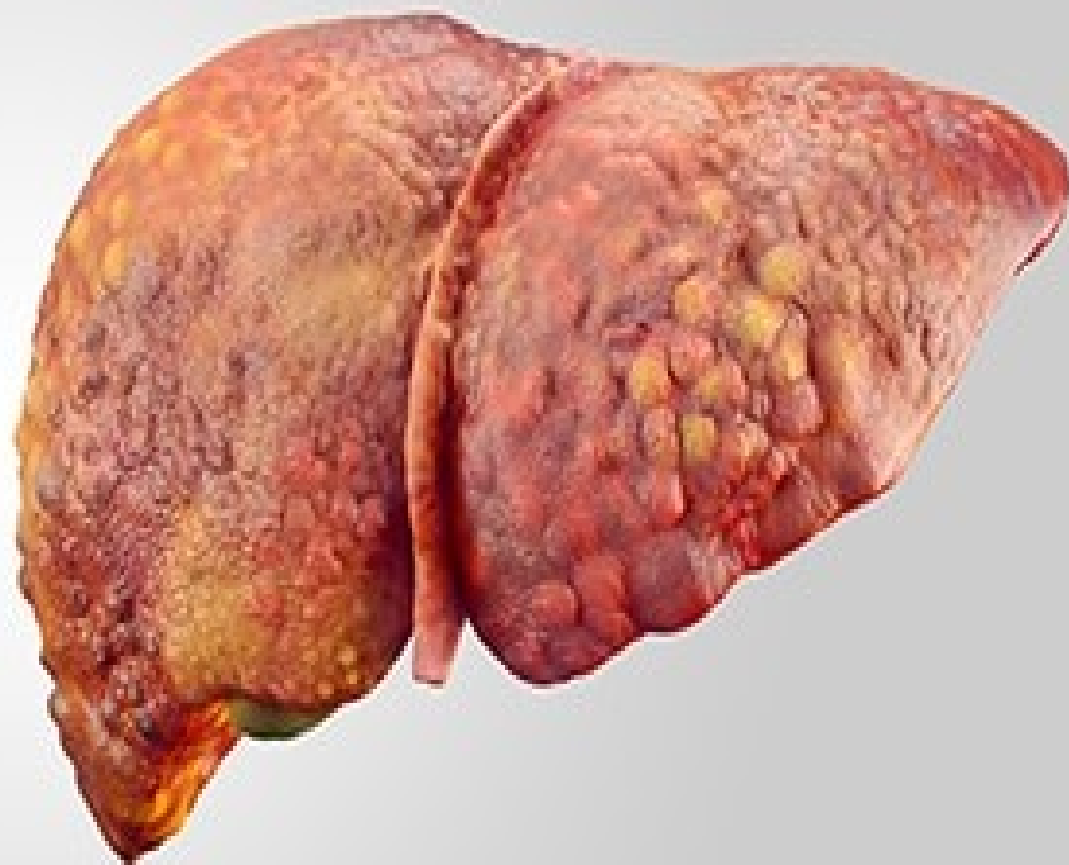

cirrhosis

Žlučové cesty



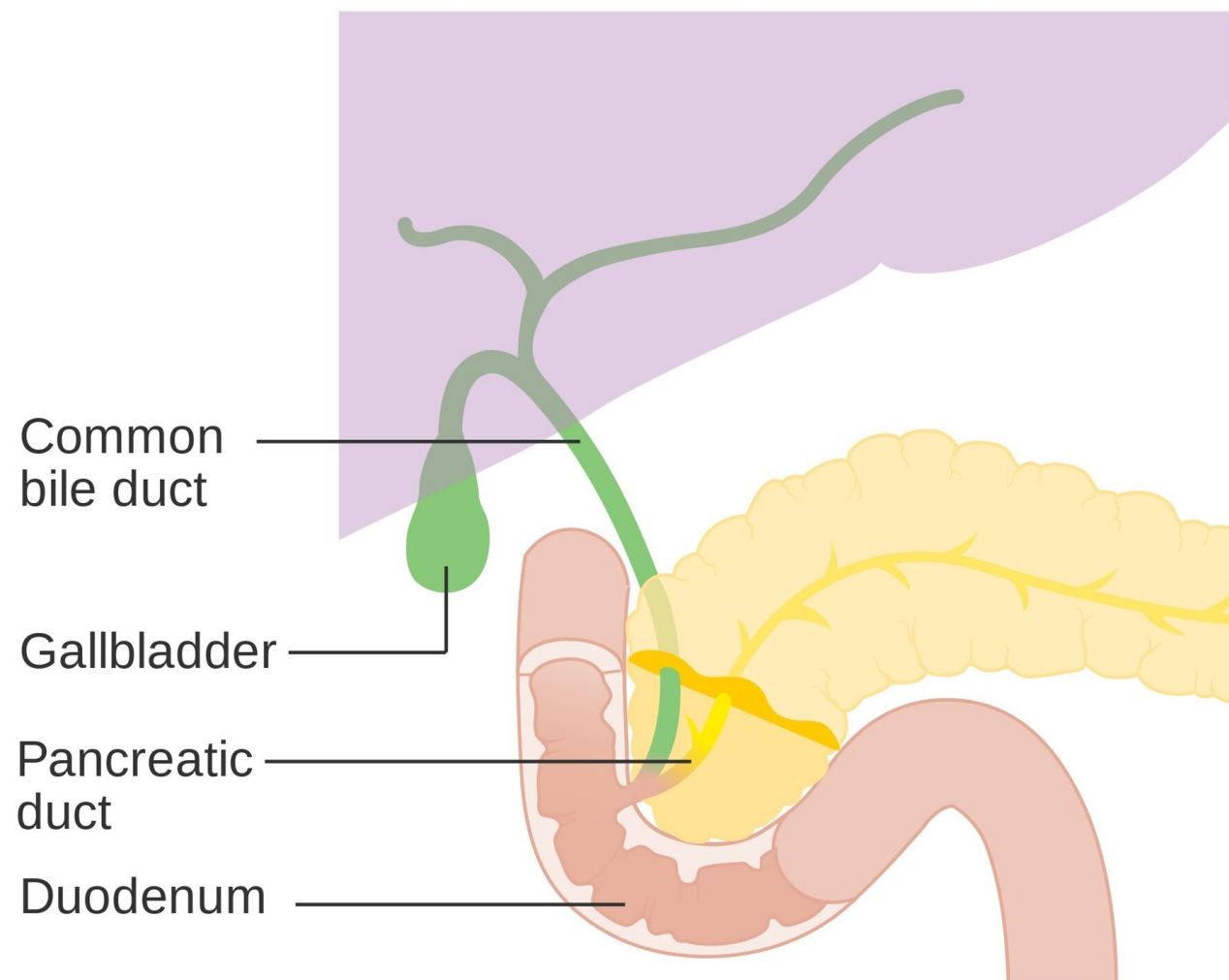

Slinivka břišní, pancreas

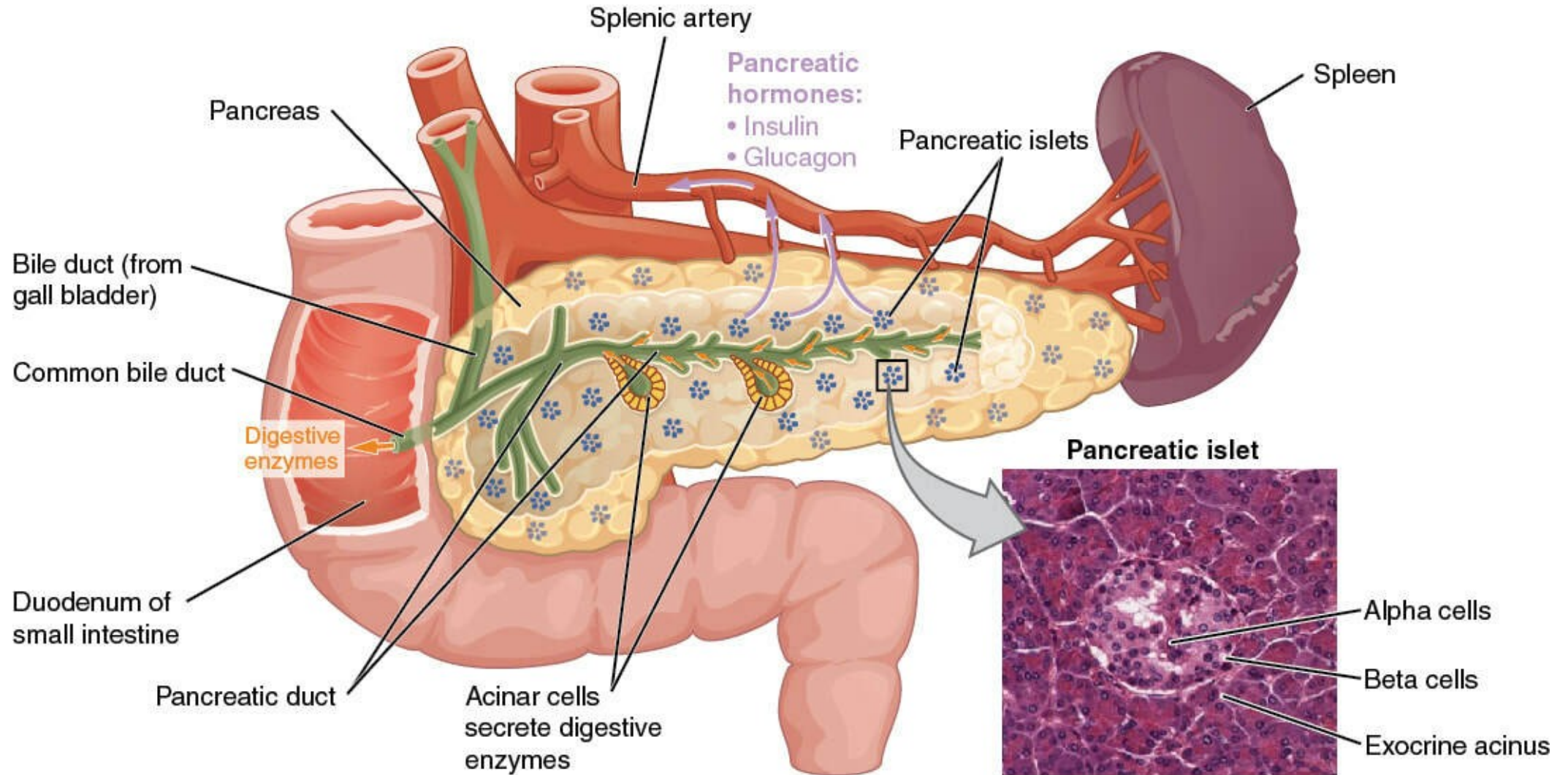

Střeva

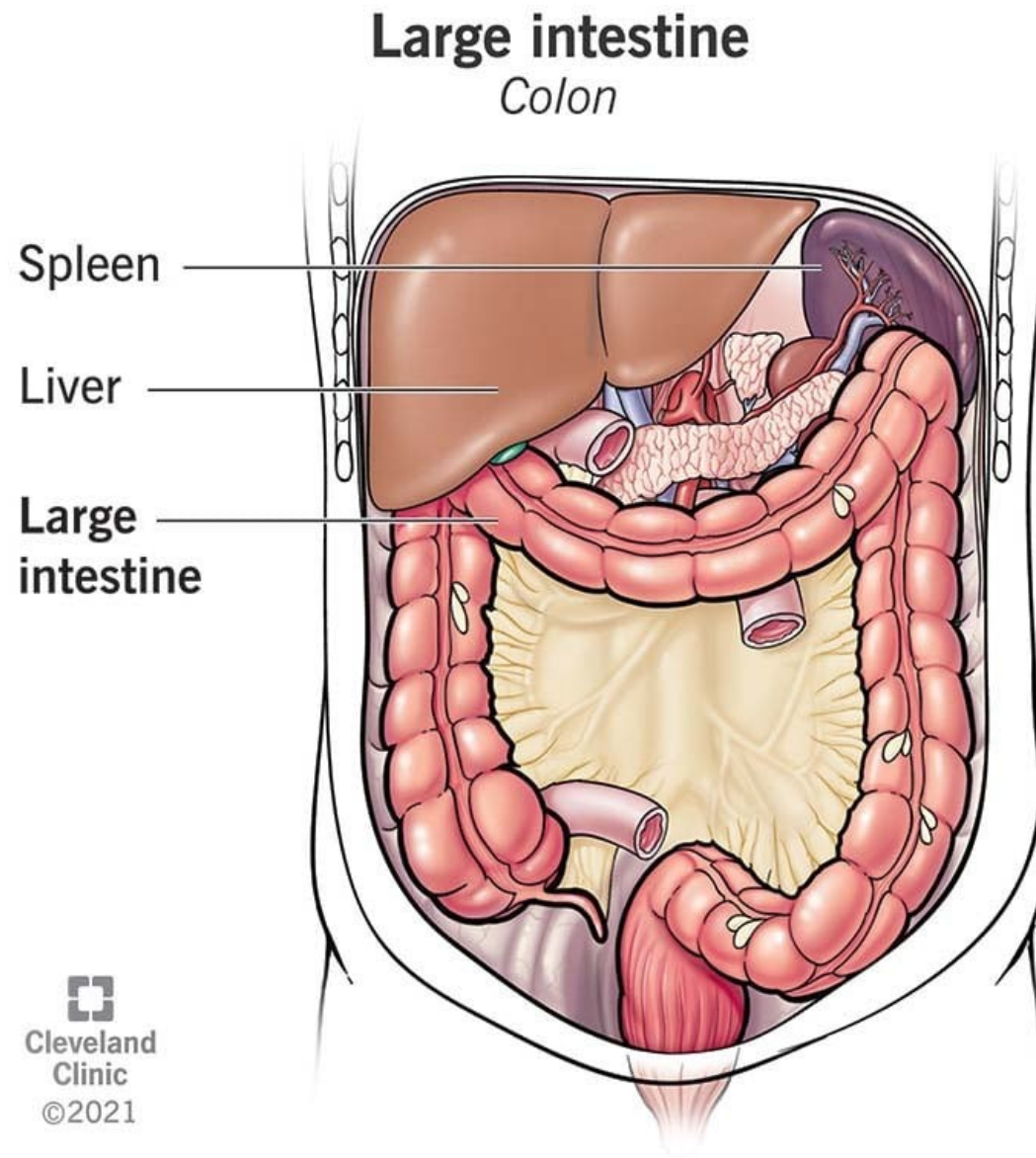

Peritoneum



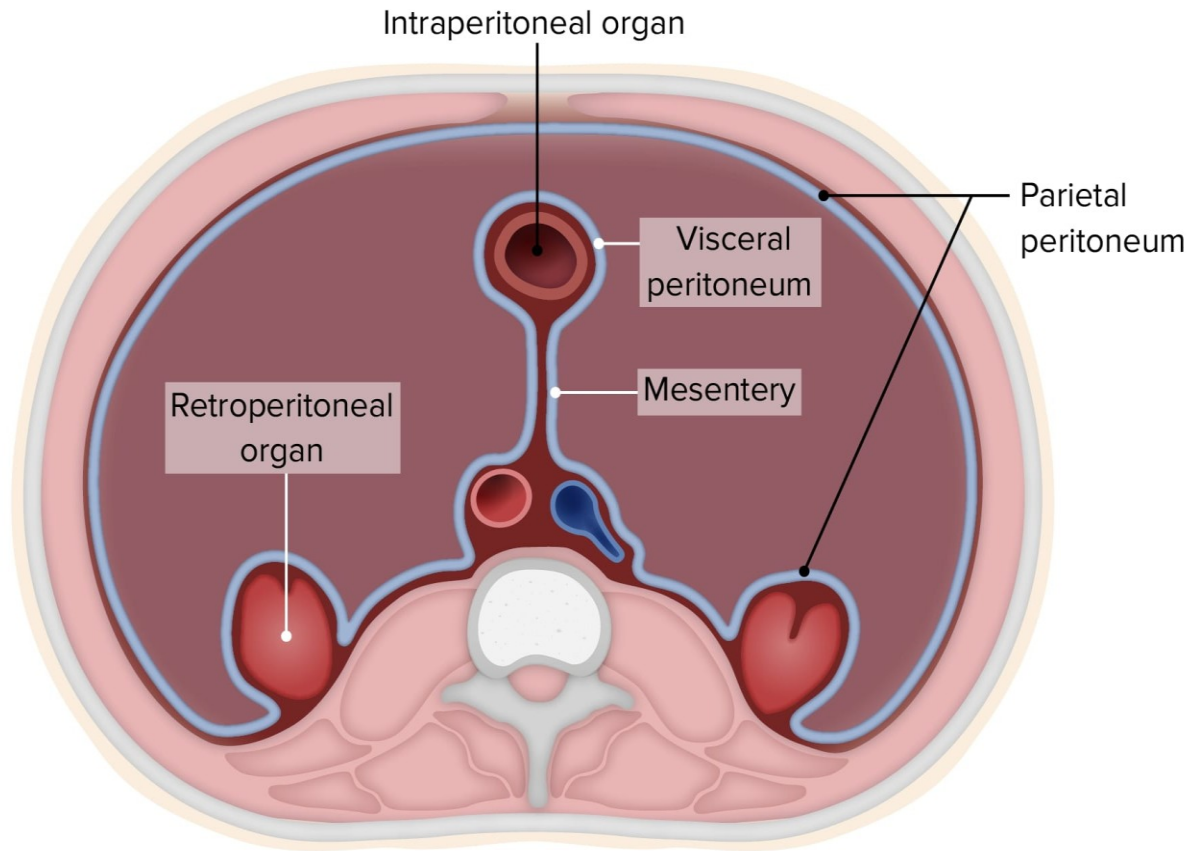

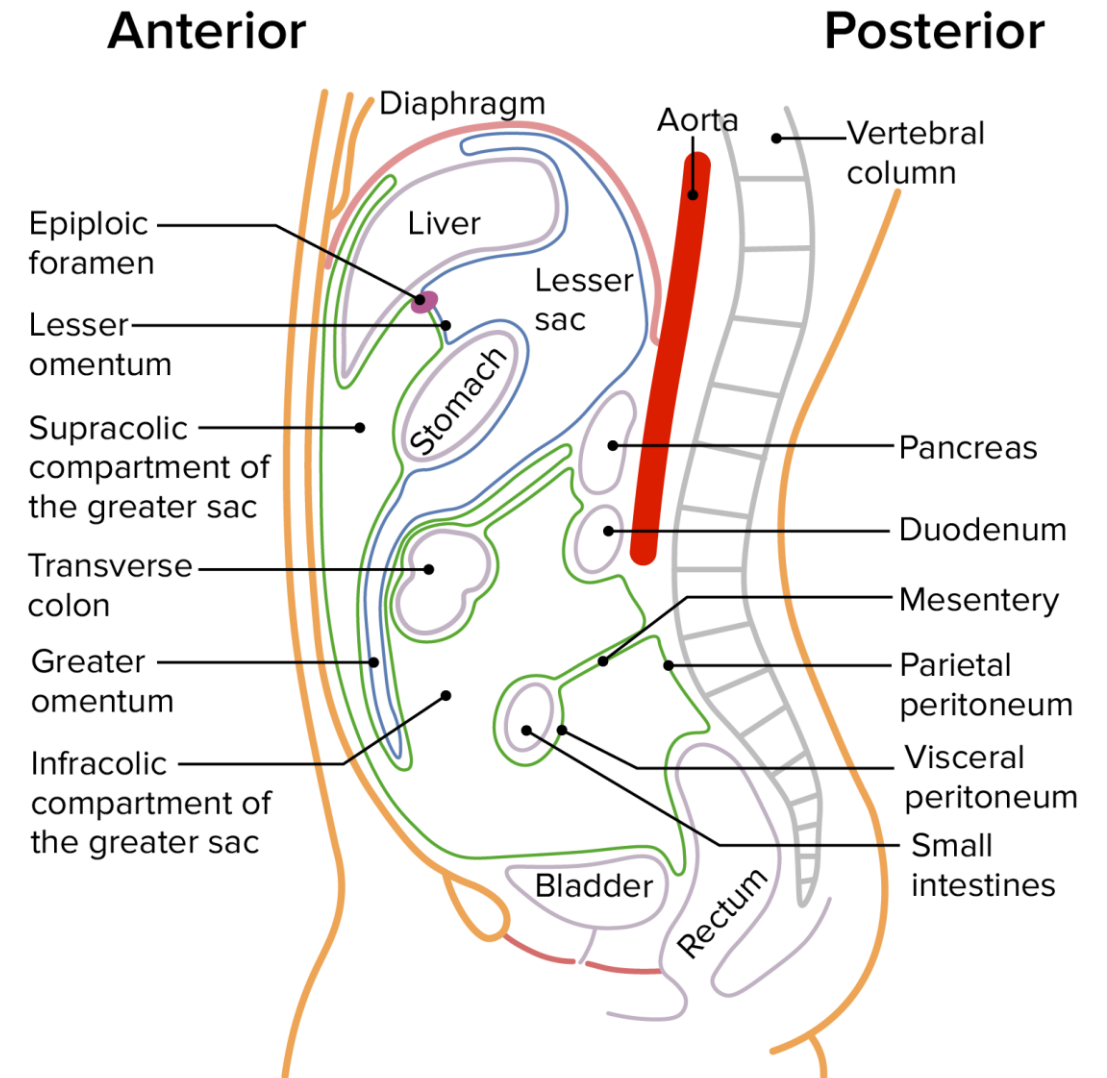

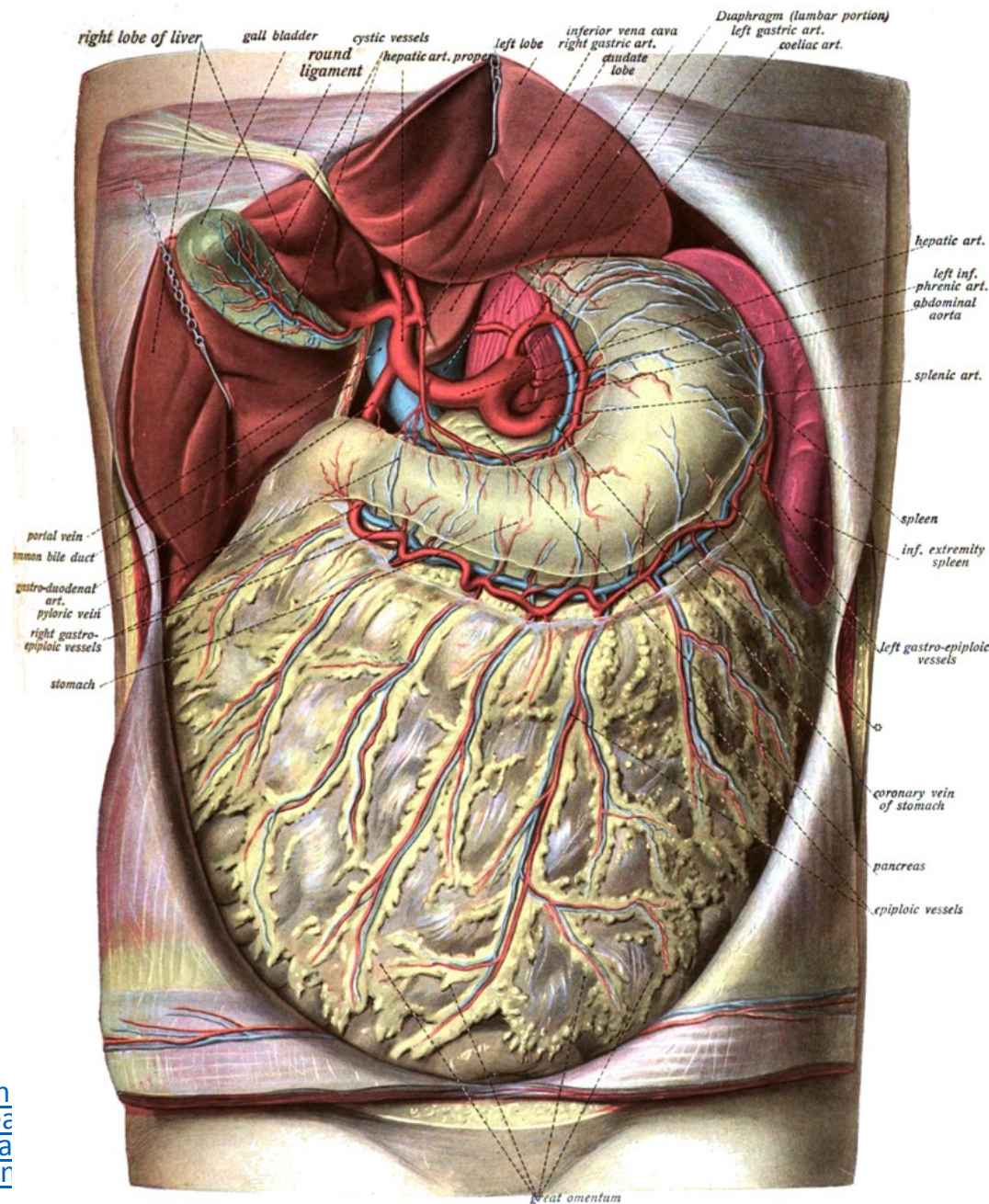

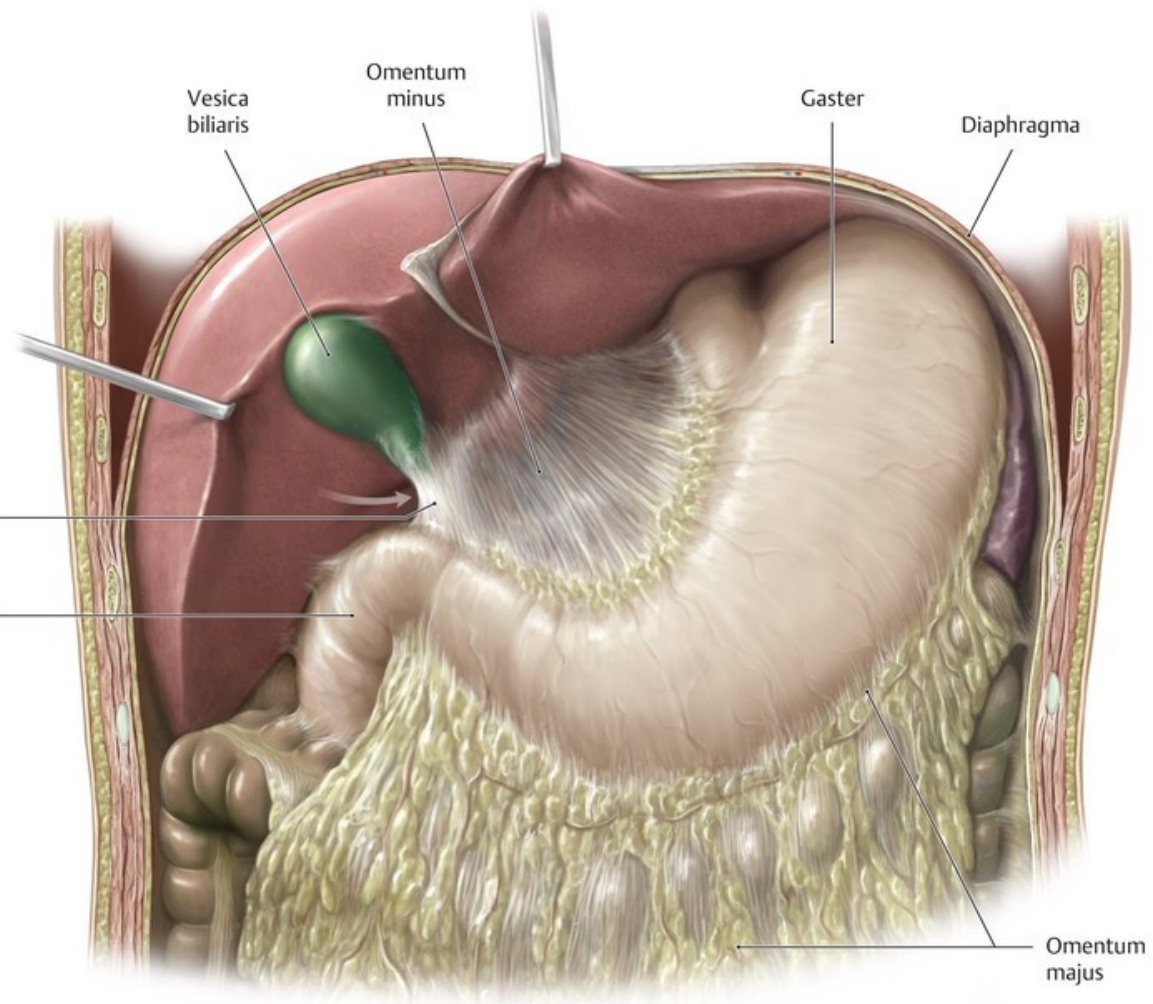

Appendix



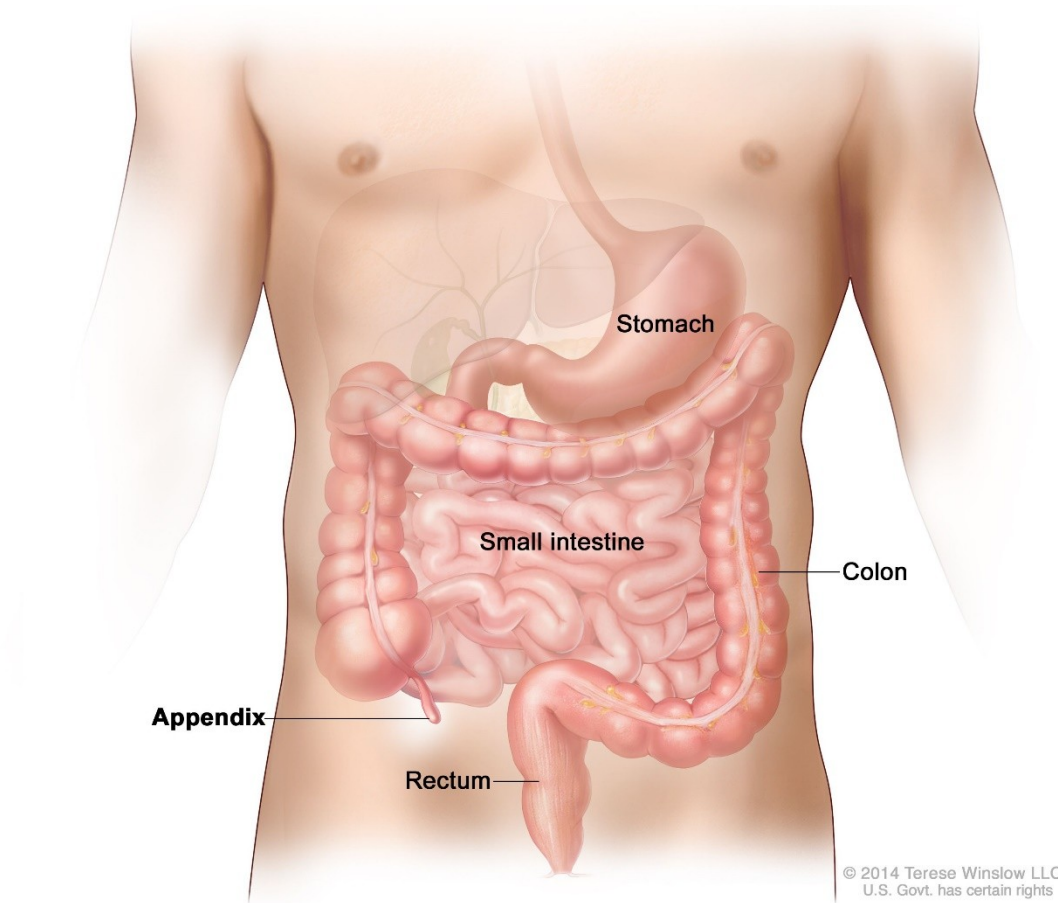

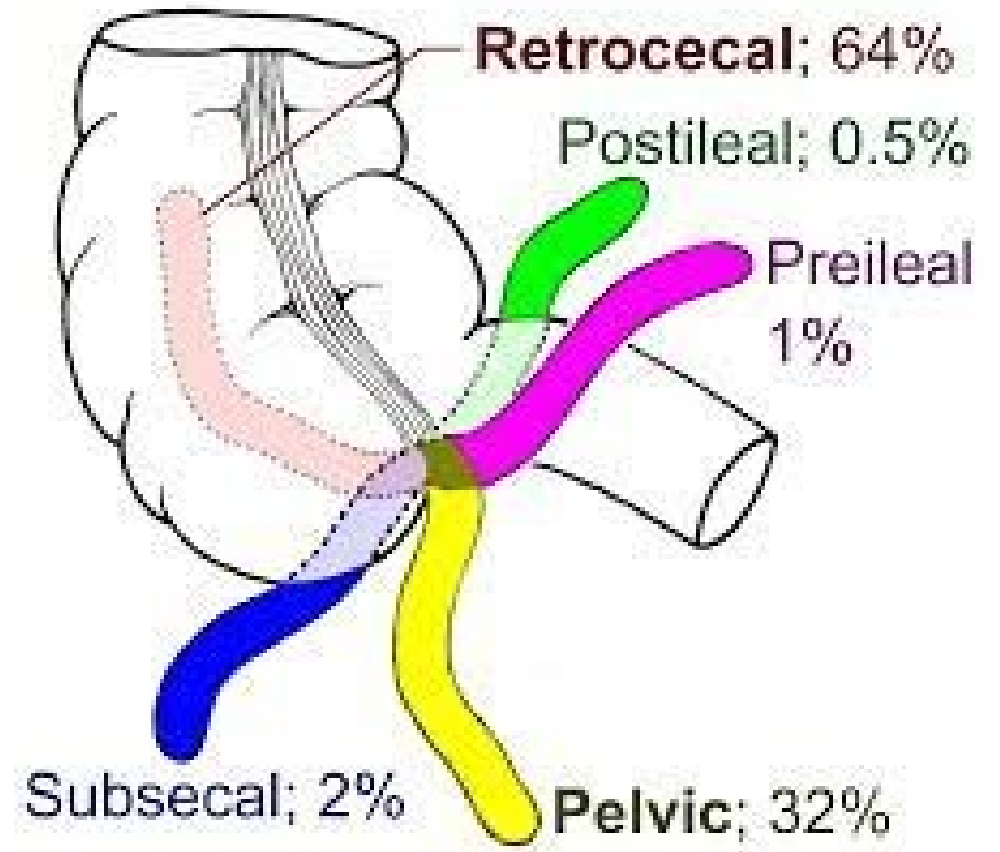

Hematoencefalická bariéra

- <https://www.youtube.com/watch?v=noWwbvmdhL0>



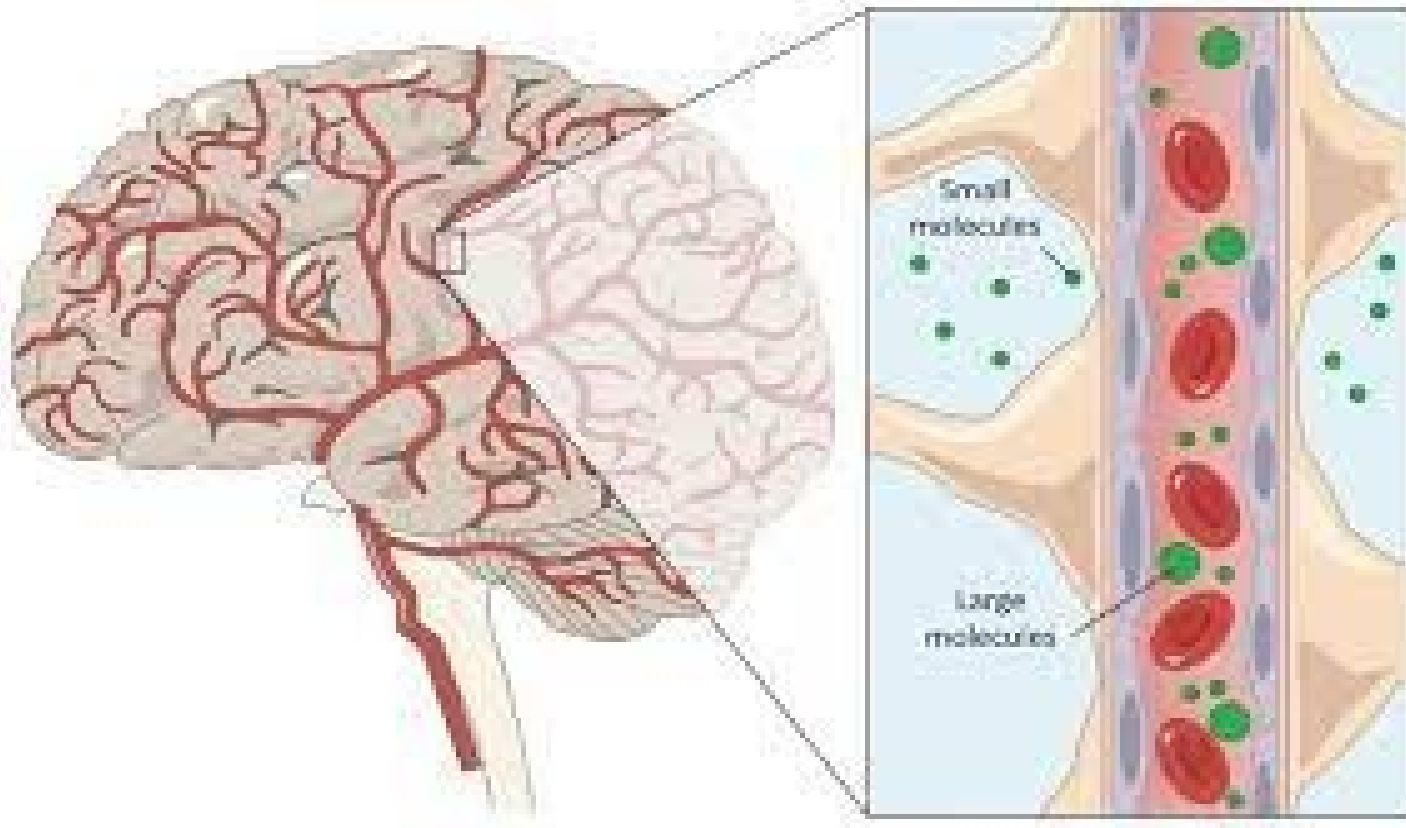

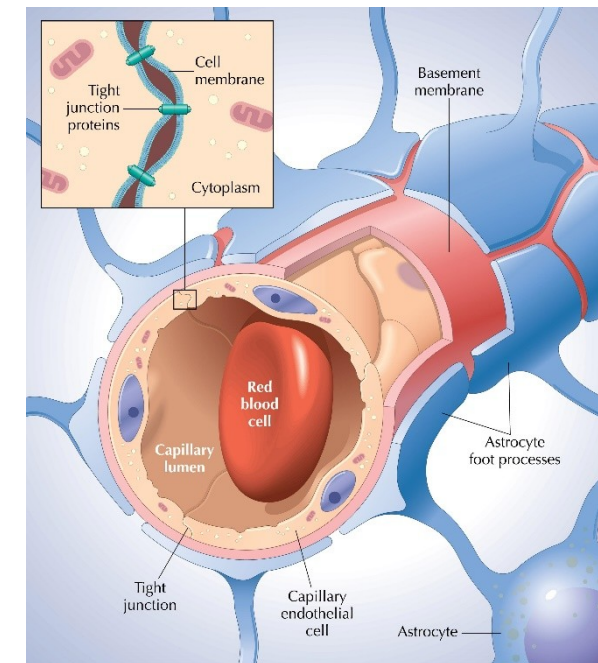

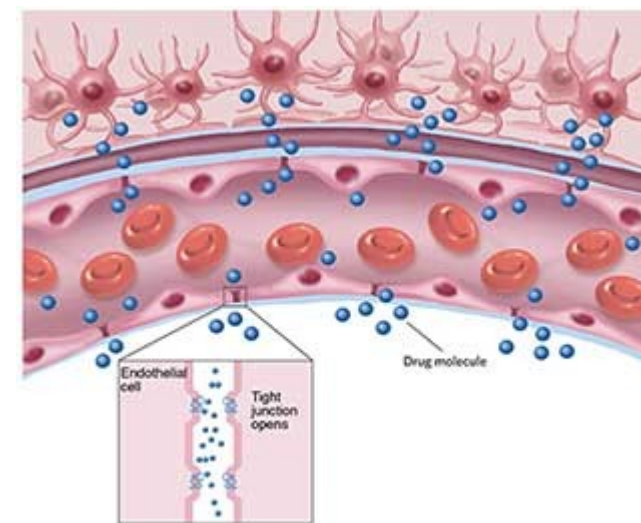

https://www.google.com/search?q=hematoencephalic+barrier&tbm=isch&ved=2ahUKEwjkhLTb-cz7AhUOtKQKHYyWAl4Q2-
cCegQlABAA&oeq=hematoencephalic&gs_lcp=CgNpbWcQARgAMgUIABCABDIECAAQHjIECAAQHjIECAAQHjIECAAQHjIECAAQGGDoGCAAQBAeAoGQlABBDoggIABCABBCxAzoGCAAQBRaEUP8KWLMzYPFGaABwAHgCAAFtiAHLCS1BBDEzLjSYAQCAgAQGQAQntd3Mtd2l6LWltZ3ABAQ&scient=img&ei=mJqCY-
TYDIT7okWG4YjwBQ&bih=241&biw=615&rlz=1C1CHBF_enCZ924CZ924&hl=cs#imgcr=hXA8pztExr9FLM